

AD_____

Award Number: W81XWH-12-2-0017

TITLE: Establishing the Mineral Apposition Rate of Heterotopic Ossification for Prevention of Recurrence.

PRINCIPAL INVESTIGATOR: Dr. Brad M. Isaacson, Ph.D.

CONTRACTING ORGANIZATION: Henry M. Jackson Foundation for Advancement of Military Medicine
Bethesda, MD 20817

REPORT DATE: December 2015

TYPE OF REPORT: Final

PREPARED FOR: U.S. Army Medical Research and Materiel Command
Fort Detrick, Maryland 21702-5012

DISTRIBUTION STATEMENT: Approved for Public Release;
Distribution Unlimited

The views, opinions and/or findings contained in this report are those of the author(s) and should not be construed as an official Department of the Army position, policy or decision unless so designated by other documentation.

REPORT DOCUMENTATION PAGE				Form Approved OMB No. 0704-0188	
Public reporting burden for this collection of information is estimated to average 1 hour per response, including the time for reviewing instructions, searching existing data sources, gathering and maintaining the data needed, and completing and reviewing this collection of information. Send comments regarding this burden estimate or any other aspect of this collection of information, including suggestions for reducing this burden to Department of Defense, Washington Headquarters Services, Directorate for Information Operations and Reports (0704-0188), 1215 Jefferson Davis Highway, Suite 1204, Arlington, VA 22202-4302. Respondents should be aware that notwithstanding any other provision of law, no person shall be subject to any penalty for failing to comply with a collection of information if it does not display a currently valid OMB control number. PLEASE DO NOT RETURN YOUR FORM TO THE ABOVE ADDRESS.					
1. REPORT DATE December 2015		2. REPORT TYPE Final		3. DATES COVERED 1 Apr 2012 - 30 Sep 2015	
4. TITLE AND SUBTITLE Establishing the Mineral Apposition Rate of Heterotopic Ossification for Prevention of Recurrence				5a. CONTRACT NUMBER	
				5b. GRANT NUMBER W81XWH-12-2-0017	
				5c. PROGRAM ELEMENT NUMBER	
6. AUTHOR(S) Dr. Brad M. Isaacson, Ph.D. Email: brad.isaacson.ctr@usuhs.edu				5d. PROJECT NUMBER	
				5e. TASK NUMBER	
				5f. WORK UNIT NUMBER	
7. PERFORMING ORGANIZATION NAME(S) AND ADDRESS(ES) Henry M. Jackson Foundation for Advancement of Military Medicine Bethesda, MD 20817				8. PERFORMING ORGANIZATION REPORT NUMBER	
9. SPONSORING / MONITORING AGENCY NAME(S) AND ADDRESS(ES) U.S. Army Medical Research and Materiel Command Fort Detrick, Maryland 21702-5012				10. SPONSOR/MONITOR'S ACRONYM(S)	
				11. SPONSOR/MONITOR'S REPORT NUMBER(S)	
12. DISTRIBUTION / AVAILABILITY STATEMENT Approved for Public Release; Distribution Unlimited					
13. SUPPLEMENTARY NOTES					
14. ABSTRACT Our team completed the study and the PI published/submitted 8 manuscripts and 4 abstracts during the period of performance. Our final paper of 33 service members demonstrated that the MAR of trauma-induced HO was approximately 1.7 µm/day at the time of surgical intervention, a value 1.7x higher than non-pathological human bone. The MAR and post-operative alkaline phosphatase (AP) values and AP pre-operative levels and the percent of osteoblastic activity were positively related and statistically significant (p0.509, p0.026, n J9) and (p0.522, p0.004, n29) respectively. When data was analyzed only within a two-year period from injury to excision (thereby removing outliers that were significantly longer than counterparts) and traumatic brain injury and non-steroidal anti inflammatory drugs were controlled for in the statistical analysis (known correlates with HO development), MAR and recurrence severity were significantly related (p-0.572, p0.041, n J t). Data from this grant showed a link between bench top research and bedside care, and demonstrates that the MAR is elevated in HO and correlated with recurrence risk; however, a larger sample size and more clinical factors are needed to refine this model. A follow-up HO grant awarded using this data as a benchmark for developing a translatable animal model (CDMRP-MRMC).					
15. SUBJECT TERMS- Recruitment, infrastructure, patient identification					
16. SECURITY CLASSIFICATION OF:			17. LIMITATION OF ABSTRACT UU	18. NUMBER OF PAGES	19a. NAME OF RESPONSIBLE PERSON USAMRMC
a. REPORT U	b. ABSTRACT U	c. THIS PAGE U			19b. TELEPHONE NUMBER (include area code)

Table of contents

1. Introduction4

2. Body.....4

3. Key Research Accomplishments4

4. Reportable Outcomes and Conclusions.5

5. References.....5

6. Appendix.....6

1. Introduction

Investigating ways to alleviate complications with heterotopic ossification (HO) has high clinical significance for wounded warriors. As noted in the original submission, approximately 63-65% of service members who sustain amputations as a result of improvised explosive device (IED) trauma, experience problems with ectopic bone formation (1). HO may require surgical revision and delay rehabilitation regimens for those seeking to return to active duty or reintegration to the community. Therefore, this grant focuses on using novel histological techniques to determine the rate of HO growth and markers such as osteoblast/osteoclast indices and mineral apposition rate (MAR) to improve surgical planning. The primary aim of this research initiative is to correlate HO growth with recurrence and thereby provide histological evidence to support clinical recommendations as to when the bony mass should be excised.

2. Body

2.1 Patient Recruitment

The investigators completed patient recruitment and collected samples from n=33 wounded warriors with symptomatic HO. All data has been reported and submitted to peer-reviewed manuscripts.

2.2 Peer-Reviewed Publications / Conference Abstracts

We submitted 2 manuscripts for publication (Appendix A) and presented findings at the Military Health System Research Symposium (Appendix B) during this final reporting period.

2.3 Literature Review

To ensure that no key information is omitted from future publications, the PI has focused a great deal of time reading a diverse collection of HO literature. An extensive list of articles has been collected and is being reviewed on a daily basis.

3. Key Research Accomplishments

- * Demonstrated the ability to fluorochrome label resected ectopic bone from wounded warriors
- * Successfully created key histological techniques for quantifying HO bone growth/maturation
- * Leveraged new knowledge for additional grant applications
- * Eight manuscripts accepted/submitted for publication and 4 abstracts since grant funding initiated. The list includes the following:

Manuscripts

1. **Isaacson BM**, Potter BK, Bloebaum RD, Epperson RT, Kawaguchi BS, Swanson TM, Pasquina PF. A Link Between Clinical Predictors of Heterotopic Ossification and Histological Analysis for Improved Surgical Planning in Combat Injured Service Members. JBJS (Submitted).
2. **Isaacson BM**, Potter BK, Bloebaum RD, Epperson RT, Kawaguchi BS, Swanson TM, Pasquina PF. Determining the Mineral Apposition Rate of Heterotopic Ossification in Military Patients After Total Joint Replacement: A Case Series. BONE (Submitted).
3. Swanson, TM, **Isaacson, BM**, Cyborski, CM, French LM, Tsao, JW, Pasquina, PF. A Review of Traumatic Brain Injury (TBI) in the United States Military Population. J Pub Health (Submitted).

4. **Isaacson BM**, Swanson TR, Potter BK, Pasquina PF. Tourniquet Use in Combat Injured Service Members: A Link with Heterotopic Ossification? JORR 2014 Apr 6: 27-31.
5. **Isaacson BM**, Jeyapalina S. Direct Skeletal Fixation: A Review of Osseointegration Technology. JORR 2014 Apr 6: 55-65.
6. **Isaacson BM**, Williams DL The 5 Hallmarks of Biomaterials Success: An Emphasis on Orthopaedics. Adv Biosci Biotechnol. 2014 Mar 5(4): 283-293.
7. **Isaacson BM**, Weeks SR, Potter BK, Pasquina PF, Bloebaum RD. Relationship Between Heterotopic Ossification Volume and Clinical Screening Tools in Combat-Injured Transfemoral Amputees. JPO. 2012 July; 24(3): 138-143.
8. **Isaacson BM**, Swanson TR, Pasquina PF. The Use of A Computer Assisted Rehabilitation Environment (CAREN) for Enhancing Wounded Warrior Rehabilitation Regimens. J Spin Cord Med. 2013 July 36(4): 296-299.

Abstracts

1. **Isaacson BM**, Swanson TM, Potter BK, Epperson RT, Bloebaum RD, Pasquina PF. Clinical and Histological Predictors of Heterotopic Ossification Recurrence in Warfighters from OIF and OEF. *Military Health System Research Symposium, Ft. Lauderdale, Florida, August 17-19, 2015.*
2. **Isaacson BM**, Swanson TM, Potter BK, Epperson RT, Bloebaum RD, Pasquina PF. Clinical and Histological Predictors of Heterotopic Ossification in Warfighters from OIF and OEF. *61st Annual Orthopaedic Research Society Conference, Las Vegas, Nevada, March 28-31 2015.*
3. **Isaacson BM**, Swanson TM, Potter BK, Epperson RT, Bloebaum RD, Pasquina PF. Predicting Heterotopic Ossification Formation: A Link between Bench top and Bedside? *60th Annual Orthopaedic Research Society Conference, New Orleans, Louisiana, March 15-18, 2014.*
4. **Isaacson BM**, Swanson TM, Potter BK, Epperson RT, Bloebaum RD, Pasquina PF. Establishing the Mineral Apposition Rate of Heterotopic Ossification for Prevention of Recurrence. *Military Health System Research Symposium, Ft. Lauderdale, Florida, August 12-15 2013.*

4. Reportable Outcomes and Conclusions

A full report of outcomes is listed in Appendix A.

5. References

- (1) Potter BK et al. Heterotopic Ossification Following Traumatic and Combat-Related Amputations. The Journal of Bone and Joint Surgery. 89-A (3): 474-486, 2007.

Appendix A: Peer-Reviewed Manuscripts Submitted During this Reporting Period

Manuscript #1: A Link Between Clinical Predictors of Heterotopic Ossification and Histological Analysis for Improved Surgical Planning in Combat Injured Service Members

Authors: Isaacson BM¹⁻², Potter BK⁴⁻⁵, Bloebaum RD⁶⁻⁷, Epperson RT⁶, Kawaguchi BS⁶, Swanson TM², Pasquina PF²⁻³

Affiliation: ¹The Henry M. Jackson Foundation for the Advancement of Military Medicine; ²The Center for Rehabilitation Sciences Research, Department of Physical Medicine & Rehabilitation, Uniformed Services University of Health Sciences; ³Department of Rehabilitation, Walter Reed National Military Medical Center; ⁴Department of Orthopaedics, Walter Reed National Military Medical Center; ⁵Department of Surgery, Uniformed Services University of Health Sciences; ⁶Bone and Joint Research Laboratory, Department of Veterans Affairs; ⁷University of Utah, Departments of Bioengineering and Biology

Journal: Submitted to the Journal of Bone & Joint Surgery

Abstract: Background: Heterotopic ossification (HO) is a debilitating condition that occurs predominately following traumatic injury and may restrict range of motion and delay rehabilitation. Historical recommendations regarding the timing and efficacy of surgical resection have varied widely, and a gap exists between clinical predictors of HO recurrence and histological analysis. Peer-reviewed literature depicts HO as a metabolically active osseous tissue, but at present time, there is no quantifiable evidence to optimize surgical timing in order to minimize recurrence. **Methods:** Thirty-three service members at Walter Reed National Military Medical Center with symptomatic HO were enrolled in an institutional review board-approved prospective study. Participants were asked to take oxytetracycline on four scheduled days prior to HO resection to determine the mineral apposition rate (MAR; i.e., bone growth rate). **Results:** Detailed histological analyses included scanning electron microscopy with backscattered electron imaging and light microscopy. Data indicated that the MAR of trauma-induced HO was approximately 1.7 $\mu\text{m}/\text{day}$ at the time of surgical intervention, a value 1.7x higher than non-pathological human bone. The MAR and post-operative alkaline phosphatase (AP) values and AP pre-operative levels and the percent of osteoblastic activity were demonstrated to be positively related and statistically significant ($p=0.509$, $p=0.026$, $n=19$) and ($p=0.522$, $p=0.004$, $n=29$) respectively. When data was analyzed only within a two-year period from injury to excision (thereby removing outliers that were significantly longer than counterparts) and traumatic brain injury and non-steroidal anti inflammatory drugs were controlled for in the statistical analysis (known correlates with HO development), MAR and recurrence severity were significantly related ($p=-0.572$, $p=0.041$, $n=11$). **Conclusion:** Data from this study provides a link between bench top research and bedside care, and demonstrates that the MAR is elevated in HO and correlated with recurrence risk; however, a larger sample size and more clinical factors are needed to refine this model. **Clinical Relevance:** Enhanced HO understanding may be achieved through further clinical study and/or the development of a physiologic translatable animal model that carefully isolates each predictor variable.

Manuscript #2: Determining the Mineral Apposition Rate of Heterotopic Ossification in Military Patients After Total Joint Replacement: A Case Series

Authors: Isaacson BM¹⁻², Potter BK⁴⁻⁵, Bloebaum RD⁶⁻⁷, Epperson RT⁶, Kawaguchi BS⁶, Swanson TM², Pasquina PF²⁻³

Affiliation: ¹The Henry M. Jackson Foundation for the Advancement of Military Medicine; ²The Center for Rehabilitation Sciences Research, Department of Physical Medicine & Rehabilitation, Uniformed Services University of Health Sciences; ³Department of Rehabilitation, Walter Reed National Military Medical Center; ⁴Department of Orthopaedics, Walter Reed National Military Medical Center; ⁵Department of Surgery, Uniformed Services University of Health Sciences; ⁶Bone and Joint Research Laboratory, Department of Veterans Affairs; ⁷University of Utah, Departments of Bioengineering and Biology

Journal: BONE

Abstract: Background: Heterotopic ossification (HO) is frequently reported following total joint replacement (TJR) surgery and symptomatic cases may limit range of motion, cause pain and require surgical excision. Deciding an appropriate time to remove HO is subjective and closing the gap between clinical predictors and histological analysis may minimize the likelihood for recurrence. **Methods:** A case series was performed with military healthcare system (MHS) patients undergoing TJR who required removal of periarticular ectopic bone. Patients were prescribed tetracycline to assess the mineral apposition rate (MAR, i.e. bone growth rate) of HO and surgical specimens were analyzed using scanning electron microscopy (SEM) and light microscopy. **Results:** Two males and one female qualified for the study and were 69.0±7.8 inches, 237.7±28.3 pounds and 61±7 years of age at the time of HO excision. Ectopic bone occurred in two cases following total knee arthroplasty and one total hip arthroplasty. Data indicated that MAR levels were 1.7 times higher than previously reported non-pathological human bone at the time the HO was excised (1.7±0.7 µm/day, range: 1.3-2.6 µm/day). SEM and light microscopic images showed that HO to be in a quiescent state and consisted of only cancellous bone. **Discussion:** HO bone architecture observed from veterans undergoing TJR was vastly different than the previously characterized specimens investigated by our team from wounded warriors. This variation may be attributed to differences in the induction mechanism (controlled operative procedure vs. blast injury) and patient age differences. **Conclusion:** HO is a metabolically active tissue that may reduce quality of life. Further characterization is needed to optimize symptomatic HO excision timing and further understand the etiology of this pathological bone disorder.

Appendix B: Abstract Presented at MHSRS during this Reporting Period

Title: Clinical and Histological Predictors of Heterotopic Ossification Recurrence in Warfighters from OIF and OEF

Authors: Isaacson BM^{1,2}, Swanson TM^{1,4}, Potter BK^{4,5}, Epperson RT⁶, Bloebaum RD^{6,7}, Pasquina PF^{2,3}

Affiliations: ¹The Henry M. Jackson Foundation for the Advancement of Military Medicine; ²The Center for Rehabilitation Sciences Research, Department of Physical Medicine & Rehabilitation, Uniformed Services University of Health Sciences (USUHS); ³Department of Rehabilitation, Walter Reed National Military Medical Center (WRNMMC); ⁴Department of Orthopaedics, WRNMMC; ⁵Department of Surgery, USUHS; ⁶Bone and Joint Research Laboratory (BJRL), Department of Veterans Affairs; ⁷University of Utah, Departments of Bioengineering and Biology

Background: Over 2200 major limb amputations have occurred as a result of Operations Iraqi Freedom (OIF) and Operation Enduring Freedom (OEF). Approximately 63-65% of these service members have developed heterotopic ossification (HO) in the musculature and peri-articular regions, with 20-40% requiring surgical excision. While results from early resection have been promising, premature removal may result in ectopic bone regrowth, which may require additional surgery and delays rehabilitation regimens. This study sought to determine if histological measures could predict HO growth/development in order to determine an optimal timing of surgery in order to reduce the likelihood of recurrence.

Methods: Service members at Walter Reed National Military Medical Center (WRNMMC) requiring surgery for removal of symptomatic HO were enrolled. Prior to ectopic bone excision, HO maturation was determined based on alkaline phosphatase (AP) levels, nuclear scintigraphy and orthogonal radiographs. Participants were given oxytetracycline (250mg/tid) on four separate dates before their scheduled surgery for fluorochrome double labeling. Following resection, HO samples were analyzed using scanning electron microscopy (SEM) and light microscopy/bone stains to calculate the mineral apposition rate (MAR). The percent of osteoblastic (%OBA), osteoclastic (%OCA) and resting bone (%RB) were evaluated. Quantitative data was analyzed using Pearson's correlation coefficients in SPSS.

Results: Twenty-eight service members who required removal of symptomatic HO following combat related trauma are reported. Twenty-seven of the subjects were male and improvised explosive devices were the primary injury mechanism. Subjects were 26.3 +/- 5.6 years of age at the time of injury and ectopic bone resection occurred on average 12.2 +/- 8.0 months from the date of their injury. Pre-operative radiographs were scored as 13 cases of mild HO, 7 moderate and 8 severe. Traumatic brain injury (TBI) occurred in 64% of the subjects (16 mild, 1 moderate, and 1 severe).

HO masses were actively modeling and remodeling at the time of surgical intervention as evident by elevated MAR levels (1.6 um/day), SEM images and the %OBA, %OCA and %RB values which were 28.9 +/- 13.7%, 8.8 +/- 5.8% and 62.4 +/- 18.5% respectively. Bivariate correlations indicated that the %OBA and pre-surgical AP levels were significant and directly related ($p=0.018$, Pearson coefficient=0.469), thereby demonstrating a link between a clinical predictor and the amount of bone growing *in situ*. MAR and HO anatomical location were significant ($p=0.050$) with bone growth rates being highest for upper extremity injuries (2.01 um/day) followed by above knee (1.64 um/day), pelvis (1.64 um/day) and below knee (1.36 um/day).

Partial correlations controlling for non-steroidal anti-inflammatory drug (NSAID) usage, TBI and anatomical location indicated a significant relationship between MAR and recurrence ($p=0.024$). Linear regressions were able to predict within an 8% error the expected MAR rate of a warfighter with post-combat HO based on the following equation: $MAR = 0.006 (\text{AP post-op}) - 0.009 (\text{weight lb.}) + 0.187 (\text{TBI severity}) + 2.745$.

Conclusion: A direct relationship between clinical predictors and histological markers was observed. Further studies may help optimize surgical schedules to minimize the likelihood of HO recurrence.

Disclaimer: The opinions or assertions contained herein are the private views of the authors and are not to be construed as official or as reflecting the views of the Department of the Army, the Department of Defense, or the United States government.

Establishing the Mineral Apposition Rate of Heterotopic Ossification for Prevention of Recurrence BAA W81XVH-12-2-0017

PI: Brad M. Isaacson, PhD, MBA, MSF Org: Henry M. Jackson Foundation

Award Amount \$680,226



Study Purpose / Deliverables

The objectives of this study are to improve clinical management for injured servicemen and women with heterotopic ossification (HO) and reduce ectopic bone recurrence. Developing new methods for assessing HO maturity remains of utmost importance since florid bone growth may result from premature HO resection and cause additional surgical procedures for injured service members.

Study Aims

- Aim 1: Determine the mineral apposition rate (MAR) of resected HO collected from service members.
- Aim 2: Improve HO bone characterization using scanning electron microscopy (SEM), light microscopy and measuring osteoclastic index (OCI) and osteoblastic index (OBI).

Timeline and Cost

Activities	CY	13	14
Obtain WRNMMC IRB approval		■	
Collect ectopic bone samples			■
Analyze HO with advanced histology			■
Determine the MAR of HO			■
Publish data in peer-reviewed journals			■
Estimated Budget (\$K)		\$236	\$444

Updated: 8 September 2015



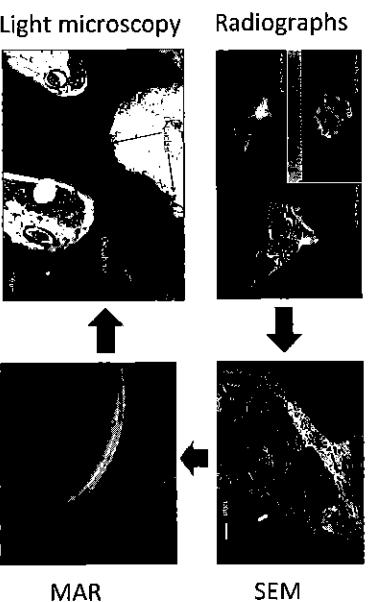

Accomplishments: Patient recruitment completed; successfully demonstrated fluorochrome labeling of resected ectopic bone and established key histological techniques for quantifying growth/maturation; 4 abstracts accepted to major conferences and 8 manuscripts accepted/submitted for publication, follow-up HO grant awarded using this data as a benchmark for developing a translatable animal model (CDMRP-MRMC).

Goals/Milestones

CY13 Goals

- ✓ Demonstrate the ability to fluorochrome label HO
- ✓ 2 conference abstracts accepted based on this novel research
- ✓ Achieve 50% recruitment of wounded warriors

CY14 Goals

- ✓ Complete patient recruitment
- ✓ Investigate if a correlation exists between histological markers and clinical predictors of HO growth/development
- ✓ Perform parametric / non-parametric statistical evaluations
- ✓ Disseminate knowledge through the military treatment facilities and publish manuscript(s) detailing the findings

Budget Expenditure to Date: \$672,969

Projected Expenditure: \$676,919

(based on 2 month recent burn rate through 30 September 2015).

A Comprehensive Review of Traumatic Brain Injury (TBI): A Focus on the United States Military Population

Swanson, TM¹⁻³; Isaacson, BM¹⁻²; Cyborski, CM⁶; Tsao, JW^{2, 4}; Pasquina, PF^{2, 5}

Authors Affiliations:

¹The Henry M. Jackson Foundation for the Advancement of Military Medicine, Bethesda, MD

²The Center for Rehabilitation Sciences Research, Department of Physical Medicine & Rehabilitation, Uniformed Services University of Health Sciences, Bethesda, MD

³Department of Orthopaedics, Walter Reed National Military Medical Center, Bethesda, MD

⁴Department of Neurology, Walter Reed National Military Medical Center, Bethesda, MD

⁵Department of Rehabilitation, Walter Reed National Military Medical Center, Bethesda, MD

⁶National Intrepid Center of Excellence (NICoE), Walter Reed National Military Medical Center, Bethesda, MD

Grant & Financial Support: This material is based upon work supported by the Department of the US Army under award numbers W81XWH-12-2-0017 to the Henry M. Jackson Foundation for the Advancement of Military Medicine, Inc. and the Center for Rehabilitation Science Research, Department of Physical Medicine & Rehabilitation, Uniformed Services University of Health Sciences, NF90UG (Bethesda, MD).

Disclaimer: The opinions or assertions contained herein are the private views of the authors and are not to be construed as official or as reflecting the views of the Department of the Navy, the Department of Defense, or the United States government.

Corresponding Author Information:

Thomas M. Swanson, B.A.

11710 Lightfall Court, Columbia, MD 21044

410-245-9782

tmswanson@live.com

Abstract: The use of explosive armaments in Operation Enduring Freedom (OEF) and Operation Iraqi Freedom (OIF) has contributed to 313,816 diagnosed cases of traumatic brain injury (TBI). Over 82.5% of these incidences were documented as mild, while 8.3% were moderate, and 1.0% severe. Rehabilitation from TBI may be challenging due to polytrauma and limited by standardized screening methods and diagnostic criteria. For example, high variation has been noted to occur due to patient self-report error and inaccurate meta-analyses findings. As a result, the Department of Defense (DoD) has issued guidelines to (1) classify TBI based on injury mechanism and severity, (2) categorize symptoms in somatic, psychological, and cognitive groupings and (3) standardize the care received by service members during the acute and chronic/rehabilitation stages of treatment. While this is a beneficial plan, the vast majority of cases in the DoD consist of mild TBI (mTBI), a condition in which traditional biomarkers are unavailable and diagnostic findings remain inconsistent. Therefore, a thorough review of the literature is pertinent given the closure of OIF and OEF and transition of these TBI patients into long-term care within the Department of Veterans Affairs. It remains critical that clinicians and investigators evaluate long-term mTBI care for resilience and readiness training.

Epidemiology

Traumatic brain injury (TBI) is defined as a traumatically induced structural injury and/or physiological disruption of normal brain function as a result of an external force.¹ This presents with a combination of signs and symptoms including a period of lost or decreased level of consciousness, amnesia, altered mental state, neurological deficits, and/or intracranial lesion.¹ An estimated 1.7 million people sustain a TBI of any severity (mild, moderate, severe) in the United States each year,² of which approximately 1.4 million present to emergency and other acute medical settings, 275,000 require hospitalization, and 52,000 cases are fatal.²

In the civilian setting, TBI results mainly from falls, motor vehicle accidents, and other incidences of blunt trauma to the skull.³ However, this is vastly different than the military community in which TBI often results from explosive armaments. During the period of 2000 to Q4 2014, there was 313,816 diagnoses cases of TBI during Operation Iraqi Freedom (OIF) and Operation Enduring Freedom (OEF);⁴ representing 19%-23% of all returning service members.⁵ ⁶ The vast majority of these incidents were mild (82.5%) followed by moderate (8.3%) and severe (1.0%).^{5, 6} Given its high frequency, TBI has been dubbed the "signature wound" of service members returning from OIF/OEF.⁶

Military databases have reported significantly fewer traumatic thoracic injuries and gunshot wounds for OIF/OEF service members than in previous wars (Vietnam and World War II), but significantly more head and neck injuries due to improvised explosive devices (IED) and rocket-propelled grenades (RPG). These weapons have accounted for 88% of combat-related TBIs reported.⁷ Improvements in body armor, tactical training, and overall safety precautions has

resulted in a 92% survival rate^{8,9} and contributes to these diagnostic trends.¹⁰ As such, long-term research efforts for TBI patients will continue to be important for the military healthcare system.^{2,4,7}

Mechanism

In the Department of Defense (DoD), penetrating and non-penetrating closed head injuries account for 1.5% and 91.7% of cases respectively with the remaining 6.8% typically being complex polytrauma cases with ambiguous diagnosis.⁴ However, TBI is difficult to diagnose because it requires an investigation of patient history before, at the time of, and immediately following injury. Thus, implementing a service-wide standardized diagnostic protocol for screening TBI has been met with challenges and the accuracy of incidence statistics is frequently disputed. Estimations have been calculated through patient self-reports or meta-analysis of total traumatic injuries. These outputs vastly differ based on the dataset being utilized and limits the understanding of TBI frequency in the military population.¹¹ For example, previous studies have calculated TBI based on broad regional injury casualty reports and excluded subjects that returned to duty within 72 hours of injury.¹² As such, cases of mild TBI (mTBI) which were not accompanied by visible wounds were likely to have been underreported.¹² A later estimation by a nonprofit public policy organization utilized patient self-reports of signature symptoms without clinician confirmation in service members returning from OIF/OEF (n=1,965) and concluded that 320,000 instances of TBI had occurred.⁵ What is most striking is that data collected the same year from the Armed Forces Health Surveillance Center stated only 130,000 cases of TBI were clinically confirmed.¹¹

Self-reporting may also be responsible for overestimations in prevalence statistics. For instance, in a study examining the relationship between neuropsychological test performance and patient self-report of cognitive complaints (n=109), self-reported cognitive complaints were significantly correlated with psychological distress (i.e. co-occurrence of chronic depression) but generally not with overall neurocognitive functioning.¹³ Researchers concluded from this study that there was a low rate of agreement between neurocognitive test scores and self-reported cognitive complaints.¹³ Therefore, incidence discrepancies may be due to both inaccurate statistical extrapolations and errors in patient self-report as a result of heightened TBI awareness in the military community.¹¹

Classification

TBI injuries may be broadly categorized based on neurological damage (diffuse, focal, or a combination of both),³ penetrating (open) vs. non-penetrating (closed), and classification (mild, moderate, or severe). Mild TBI (mTBI) is the most frequent form of brain injury and is commonly known as a concussion^{3, 4} often caused by IEDs and RPGs. In fact, due to its high prevalence in military healthcare, blast injury is subcategorized on a mechanism-specific schema of primary, secondary, tertiary, and quaternary injury (Fig. 1).¹⁴ Additionally, tertiary blast injury is the principal mechanism of head, neck, and subsequent TBI in injured service members.¹⁵

Classification	Mode of Injury	Result
Primary	Over-pressurization of internal organs	Lung, ear, gastrointestinal insults
Secondary	Objects propelled via shockwave	Fragmentation, penetrating injuries
Tertiary	Air displacement throws victim	Fractures, coup-contrecoup injuries
Quaternary	Miscellaneous	Psychiatric, other injuries

Figure 1. Modes of injury and resulting symptoms following blast exposure.¹⁴

Per DoD definition, the extent of TBI injury is based on the status of the patient at the time of the incident. A mTBI is defined as having normal structural imaging, loss of consciousness (LOC) from 0-30 min, alteration of consciousness (AOC) from a moment up to 24 hours, and post traumatic amnesia (PTA) for 0-1 day (Fig. 2). Interestingly, the severity of injury does not predict functional or rehabilitative outcome of the patient, which adds to the complexity of treating this patient population.

Measure/Severity	Mild	Moderate	Severe
Neuroimaging	Normal	Normal or abnormal	Normal or abnormal
LOC	<30 min	>30 min and <1 day	>1 day
AOC	<1 day	>1 day	>1 day
PTA	<1 day	>1 and <7 days	> 7 days

Figure 2. DoD diagnostic criteria for determination of injury severity.¹

The most regularly referenced TBI grading system, the Glasgow Coma Scale (GCS), determines injury severity based on varying levels of consciousness following resuscitation.^{1, 2, 16} The patient's verbal, motor, and eye-opening are used to score the patient on a scale of 3-15 to categorize the level of consciousness and severity of TBI (mild ≥ 13 , moderate 9-12, and severe ≤ 8).³ GCS, while valuable in early assessment, is affected by other factors including acute intoxication¹⁷ and has limited prognostic ability as it does not account for the underlying pathological factors that occur during initial injury, acute treatment, and long-term rehabilitation stages that may strongly impact patient recovery.¹⁸ The highest GCS score obtained within the first 24 hours following injury is generally utilized as the benchmark for later rehabilitation and testing.^{1, 16}

Prognostication

When determine the prognosis of TBI, a health care provided may use PTA, LOC, and coma (or time to follow commands) to help provide a framework for rehabilitation (Fig. 2). PTA is a state of disorientation and confusion that may occur immediately following initial injury.¹⁹ PTA may manifest in retrograde, memories prior to the injury, or anterograde, memories from the time of the injury on, amnesia with 33% of patients suffering from fragmented memory across all moderate to severe TBI cases.²⁰ An extended duration of LOC immediately following injury has also been negatively correlated with long term rehabilitative potential.^{21, 22} An accurate depiction of LOC must be witnessed, as the patient would not know how long he/she was unconscious for given the possible PTA. Additionally, in war situations, the circumstances surrounding TBI also may make it difficult for witnesses to report LOC given the high kinetic activity. Despite its challenges, LOC is well-documented to occur 35.2% of returning OIF/OEF service members experiencing TBI.²³ Although more a means of description rather than prognosis, AOC manifesting in acute cognitive-behavioral changes such as disorientation, confusion, and delayed thinking is frequently reported alongside PTA, coma, and LOC as well.^{24, 25}

Measure/Prognosis	Chronic disability	Complete recovery
Coma duration	>1 month	<2 weeks
PTA duration	>3 months	<2 months
Age	>65 years	<65 years
Injury	Bilateral, brainstem, or penetrating	No structural abnormality

Figure 3. DoD criteria of evidence-based guidelines for prognostication after TBI.¹

Due to the prognostic shortcomings of GCS, PTA, LOC, and AOC taken individually, the DoD and Veteran Affairs (VA) have implemented an aggregate prognostic system that utilizes a combination of the various grading measures.⁴ The Military Acute Concussion Evaluation

(MACE),²⁶ uses a combination of patient self-reports and neurological examination to provide an improved diagnosis. This methodology was implemented by the DoD in and mandated for rapid use in battlefield concussion screening in 2010. However, one limitation of the MACE is that it partially relies on patient self-report of symptoms and has been found to lose sensitivity when administered greater than 6 hours post-injury.²⁷

Symptomatology

Non-penetrating mTBIs sustained in OIF/OEF may be largely uniform in modality but injury severity and promptness of treatment greatly influence whether symptoms resolve or persist long-term.²⁸⁻³⁰ In general, symptoms may be classified as being somatic, psychological, or cognitive.¹ Somatic symptoms manifest in headache, fatigue, hypersensitivity to light/noise, insomnia and sleep disturbance, drowsiness, dizziness, nausea, vestibular difficulties, and vomiting. In more severe cases, somatic changes of seizures and transient neurological abnormalities may also occur. Psychological changes associated with TBI may manifest in emotional distress, irritability, anxiety, and depression. Potential cognitive problems arising include challenges with memory, concentration, various cognitive disorders and subsequent functional status limitations. More critical and persistent symptoms associated with moderate and severe TBI may include asymmetrical pupil dilation, slurred speech patterns, dysarthria, aphasia, peripheral neuropathy, restlessness, and agitation.^{29, 31, 32} In a general population evaluated 10 years post-injury, moderate and severe TBI patients had a significantly higher risk of developing and sustaining abnormal social behaviors, difficulties in maintaining attention, abnormal executive functioning, and alexithymia.^{29, 31-33}

Neuroimaging

Radiographic evidence of neurological insult is most apparent in cases of severe, open head, injury. In these instances, Computed Topography (CT) and Positron Emission Topography (PET) provide a gross anatomical overview of brain function and physiology where injury is conspicuously apparent. However, these widely established detection modalities lack the necessary resolution to detect subtle changes in neurocircuitry and are therefore limited in their ability to explain post-injury behavioral deficits. In moderate to severe TBI patients, higher resolution neuroimaging studies have demonstrated extensive changes in white matter organization during both the acute and chronic rehabilitation stages.^{34, 35} In an investigation of patients (n=13) with severe TBI undergoing serial diffuse tensor imaging (DTI) tested acutely (<6 weeks DOI), 2 years, and 5 years post-injury, fractional anisotropy (FA) was significantly lower in the genu and body of the corpus callosum and bilateral corona radiata regions, whereas radial diffusivity (RD) was significantly higher demonstrating persistent neurological damage and reorganization.³⁴ Significant differences in FA and RD further increased in severity after 2-year-post-injury reassessment when compared to controls and were significantly associated with neurocognitive sequelae of aphasia, dyspraxia, and amnesia after 5 years. Declarative memory impairment, a well-documented effect of severe and, to a lesser extent moderate, TBI, may be mediated and accompanied by decreased hippocampal white matter FA.³⁵ In another study, DTI was utilized to examine cortical thickness, white matter connectivity, and regional volume differences in severe TBI patients (n=26), revealing widespread atrophy in the prefrontal, parietal, and precuneus regions.³⁶ Atrophy of these regions was significantly correlated to poorer declarative memory scores.³⁶ Although hippocampal volume was significantly decreased in TBI patients when compared to controls, only decreases in FA correlated with declarative memory

capability.³⁶ These findings are particularly relevant to military healthcare as many injured service members enter the long-term care window where said behavioral problems may arise. Additionally, establishing causative injury-to-symptom pathophysiology may allow clinicians to develop improved treatment intervention strategies (i.e. pharmaceutical or neurosurgical).

In a meta-analytic review of 28 DTI studies of mTBI patients, random effect model demonstrated significant FA reductions (n=280) and RD increases (n=154) pertaining to the splenium, midbody, but not genu, subregions of the corpus callosum.³⁷ Advanced neuroimaging techniques such as DTI hold promise in identifying biomarkers for TBI. However, DTI is limited in practicality due the associated high expense, time commitment required for performing serial imaging sessions, and differences in basal neurophysiology that prevent cross-comparison between patients.³⁸⁻⁴⁰ These results demonstrate long-term neurophysiological adaptations following TBI and may elucidate a potential pathophysiology for persistent psychological, somatic, and cognitive symptoms.

Biomarkers and Brain-Specific Proteins

Broad symptomatology and multiple diagnostic grading scales make confirming TBI severity, particularly challenging for clinicians. Biomarkers are thus being investigated as an objective scale which can quickly and accurately determining the presence and severity of TBI.^{11, 27} Neuroimaging and brain-specific protein blood tests aim to provide a measurable indicator to physiologically assess a patient's condition. Clinical trials of brain-specific protein biomarkers such as S100B, glial fibrillary acidic protein (GFAP), Ubiquitin C-terminal hydrolase L1 (UCH-L1), Tau, Neuron Specific Enolase (NSE), and spectrin breakdown products (SBDP) have been

shown to be elevated following severe TBI.¹¹ GFAP (n=34) and UCH-L1 (n=96), in particular, has been corroborated in preliminary clinical trials as maintaining a high level of diagnostic sensitivity that can be accurately paired with acutely derived GCS scores.⁴¹⁻⁴³ GFAP and UCH-L1 tests accurately paired for clinician diagnoses of moderate and severe, but not mild TBI injuries, as consistency in test results was lost on the latter.⁴¹⁻⁴³ Although brain-specific protein blood tests hold promise for acute care improvements, there are conflicting study findings requiring further research and validation.

Treatment

Acute

Treatment for TBI is categorized into acute, transitory subacute, and rehabilitation stages. Following injury, the focus of acute treatment is stabilization of homeostatic neurophysiological function so as to stabilize the primary injury and to prevent secondary injury.⁴⁴ In the acute treatment of moderate to severe TBI, principal concerns consist of controlling for primary and secondary injury symptoms by maintaining appropriate cerebral blood flow and intracranial pressure (ICP).³⁰ Elevated ICP may be detected by neuroimaging and actively monitored through intraventricular catheterization to drain cerebrospinal fluid as necessary.^{45, 46} Additionally, ICP may be controlled by use of analgesics, paralytic agents, sedatives, diuretics, controlled hyperventilation, or simple manipulation of the patient's skull.⁴⁷⁻⁴⁹ Endotracheal intubation and mechanical ventilation is frequently used to ensure proper brain oxygenation while blood pressure is strictly controlled through use of intravenous fluid and medications.³⁰ Additionally, body temperature is tightly regulated to ensure the brain's metabolic resources remain constant so as to limit potential long-term damage.⁵⁰ In cases of moderate, severe, or

open-head TBI, urgent neurological surgery may be performed to remove penetrating matter, contusions, or hematomas causing significant intracranial structure shifting.^{30, 50} In cases where ICP cannot be controlled by intraventricular cranial catheter or in the presence of critical hematomas, pharmacological intervention and/or decompressive craniectomy may be utilized whereby a portion of the skull is removed.⁵¹ However, due to the practical limitations of in-theater acute care, intraventricular catheterization monitors are less frequently available whereby decompressive craniectomy is the approach more often utilized.⁵² As it pertains to the majority of in-theater injuries, blast-related insults have been associated with a higher incidence of vasospasm and pseudoaneurysm formation.⁵² Of particular concern, vasospasm has been identified as a common occurrence within 48 hours of injury and may manifest up to 14 days afterwards, thereby highlighting the critical importance of comprehensive acute care for injured service members.⁵³

Clinical recommendations for acute treatment of concussion include rest and limited physical and cognitive exertion followed by a gradual, clinician-supervised, reintroduction to normal activities following a period of up to 3 days following injury.⁵⁴ However, service members having experienced 3 or more lifetime concussions have been demonstrated to show significantly impaired neurocognitive performance on simple tasks and increased distress symptoms and, as such, are pulled out of theater.^{1, 55}

Rehabilitation

Rehabilitation of TBI patients is implemented following the stabilization of the patient, with the principal aim being to improve independent functioning, social integration, and disability

adaptation.⁵⁶ Depending on the complexity of their injury, TBI patients may require a comprehensive rehabilitation regimen from occupational therapists, cognitive-behavioral psychologists, physical therapists, speech-language pathologists, audiologists, neuro-optometrists, assistive technologists, and integrative medicine providers.^{56, 57} Frequently encountered neuropsychiatric comorbidities such as chronic depression, post-traumatic stress disorder (PTSD), and generalized anxiety disorder may require treatment on both an acute and long-term basis to decrease social impairment.^{58, 59} Patients who remain incapable of independent living despite rehabilitation efforts may require continued monitoring in supported living facilities, group homes, or respite care facilities.⁵⁶ Pharmacological therapy may be used as a conjunctive measure to help control lingering post-TBI deficits, such as epilepsy, depression, and PTSD.⁵⁸⁻⁶⁰ Psychiatric services are most frequently utilized in combat/violence-related TBI cases.^{59, 61}

Prognosis/Outcomes

Research suggests TBI may be a significant barrier to optimal rehabilitation during both acute and rehabilitation phases due to psychological and neurological impediments.⁶² The added burden of TBI is of particular concern for a military population where injury frequently accompanies cases of polytrauma requiring extensive physical rehabilitation, high levels of self-motivation, positive patient morale, and a strong psychological foundation to optimize treatment success. However, comprehensive treatment approaches to moderate and severe TBI in military populations show encouraging results. In service members averaging 5 years post-injury with a previous diagnosis of mild to moderate TBI (n=96), community-integrated rehabilitation programs demonstrated marked improvement in psychosocial impairments with a mean

treatment time of 190 days.⁶³ Additionally, neuropsychological functioning has shown marked improvements from the time of injury following 4 months of intensive neurocognitive rehabilitation therapy in a group of service members (n=56) averaging 34 months after mild to moderate TBI diagnosis.⁶⁴

At the time of this writing, there is no consensus as to persistent sequelae following mTBI nor is there agreement upon what time duration qualifies a symptom as being considered persistent.¹ Recovery for concussed patients is typically rapid and resolve of symptoms occurs in hours or days following time of injury. Although controversial and inconsistent in its findings, there is limited research suggesting the potential for long-term residual consequences following mTBI.⁶

²⁸ A study of returning OIF/OEF service members at the Palo Alto VA (n=138) sustaining mTBI reported the large majority of subjects held significant self-reported cognitive and emotional barriers impairing successful community reintegration at initial and 2-year follow-ups – 90% and 77%, respectively.⁶⁵ mTBI incidence has also been correlated with higher rates of unemployment, which may lead to the development of secondary symptoms.⁶⁶ In one study investigating Quality of Life (QoL) and neurocognitive outcome assessments following mTBI in the general population (n=86) at admission for acute treatment, 1 year post-injury, and 10 years post-injury, incrementally higher scores were observed over time (higher scores indicate negative clinical outcome and decreased life satisfaction) with only 62.8% being within “normal” range at 10 years post-injury.⁶⁷ Further, initial assessment for patients with radiographically documented intracranial injury demonstrated QoLs score twice as high as those without injury and 9.3% of study subjects reported loss of employment due to persistent mTBI complaints such as fatigue, insomnia, and exhaustion, at 10-year assessment.⁶⁷ In a retrospective study of Vietnam service

members (n=3,214) who sustained combat-related injuries with and without concurrent mTBI diagnosis, the mTBI group demonstrated increased risk of chronic depression, psychosocial deficits, and subtle neurologic and neuropsychological conditions as compared to their non-TBI counterparts.^{68, 69} Somewhat conflictingly, another study by Vanderploeg et al. examined preliminary long-term neuropsychological outcomes in service members a mean of 8 years duration post-mTBI diagnosis (n=254) and found no significant differences on a standard 15-measure test battery between controls.⁶⁹ As demonstrated by later research, this discrepancy is likely explained by a lack of congruency between neuropsychological testing scores and reported, self-perceived, cognitive symptoms (i.e. diagnostic errors caused by self-report of symptoms).¹³ However, in focused tests of complex working memory and attention, mTBI subjects had significant, yet subtle, deficits associated with left-sided visual neglect and impaired tandem gait scores.⁶⁹

PTSD and chronic depression frequently present with mTBI cases in the military.²⁵ Thus, research correlating mTBI incidence with persistent symptoms must account for the confounding influence of multiple psychiatric comorbidities in its analysis. PTSD, in which 118,829 cases were reported in post-deployment service members between September 2001 and Q1 2014,⁷⁰ shows considerable overlap in symptoms and in co-occurrence with TBI.²⁵ A survey of Army infantry returning from Iraq (n=2,525) indicated 43.9% of service members with LOC-confirmed mTBI received in combat operations met Diagnostic Statistical Manual IV (DSM-IV) criteria for PTSD.²⁵ Furthermore, those with mTBI were more likely to report poor general health, absentee work days, higher numbers of somatic symptoms, and more frequent medical visits.²⁵ Encouragingly, when analysis was adjusted to control for symptoms of PTSD and chronic

depression, the only persistent symptom following concussion was headache.²⁵ Likewise, chronic depression confounds mTBI diagnosis in its ability to influence self-report of symptoms.¹³ One study found that, while depression is most likely to occur within one year following injury, mTBI patients remain at a significantly elevated risk of developing this condition up to 10 years following time of injury in one study.⁵⁹ However, as with PTSD, the link between depression and TBI remains poorly elucidated with meta-analyses finding concurrent incidence rates ranging from 10%-77%.^{2, 59, 71} Thus, PTSD and chronic depression are suspected to mediate persistent symptoms reported by mTBI patients.^{13, 25, 72} The relationship between mTBI and persistent sequelae are further complicated by lingering inconsistencies in diagnostic standards and heightened public awareness regarding military TBI and its symptoms. Additional research into persistent mTBI symptoms is necessitated before a consensus on long-term outcomes can be reached. Nonetheless, patients should be made aware that the majority of mTBI cases make full recoveries within hours or days following injury.^{1, 28}

Conclusion

TBI presents a significant challenge and concern for military healthcare system. Accurately estimating TBI incidences is critical for developing immediate and long-term rehabilitation strategies. Although significant progress has been made in standard of care treatment, long-term sequelae and pathophysiological mechanisms underlying TBI, and particularly mTBI, remain poorly understood and require additional investigation. Clinical experience from OEF/OIF suggests an intensive multidisciplinary approach holds the most promise for improving the quality of care in the treatment of affected service members.

References

1. VA/DoD. Clinical Practice Guideline: Management of Concussion / mild Traumatic Brain Injury. In: Defense DoVAaDo, editor.2009.
2. Bagalman E. Traumatic Brain Injury Among Veterans. In: Service CR, editor.2013.
3. Parikh S, Koch M, Narayan RK. Traumatic brain injury. International anesthesiology clinics. 2007; 45:119-35.
4. DoD. DoD Numbers for Traumatic Brain Injury Worldwide Total. In: Defense Do, editor.2014.
5. Corporation R. Invisible Wounds of War: Psychological and Cognitive Injuries, Their Consequences, and Services to Assist Recovery. Santa Monica, CA2008.
6. Terrio H, Brenner LA, Ivins BJ, Cho JM, Helmick K, Schwab K, et al. Traumatic brain injury screening: preliminary findings in a US Army Brigade Combat Team. The Journal of head trauma rehabilitation. 2009; 24:14-23.
7. Taber KH, Hurley, R.A. OEF/OIF Deployment-Related Traumatic Brain Injury. PTSD Research Quarterly. 2010; 21:1-8.
8. isaacson BM, Swanson TM, Potter BK, Pasquina P. Tourniquet Use in Combat-Injured Service Members: A Link with Heterotopic Ossification? Accepted to the Journal of Othopedic Research & Reviews. 2013.
9. Isaacson BM, Weeks SR, Pasquina PF, Webster JB, Beck JP, Bloebaum RD. The road to recovery and rehabilitation for injured service members with limb loss: a focus on Iraq and Afghanistan. US Army Medical Department journal. 2010:31-6.
10. DoD/VA. Traumatic Brain Injury Task Force. In: Affairs DoDaDoV, editor.2008.
11. Schmid KE, Tortella FC. The diagnosis of traumatic brain injury on the battlefield. Frontiers in neurology. 2012; 3:90.
12. Owens BD, Kragh JF, Jr., Wenke JC, Macaitis J, Wade CE, Holcomb JB. Combat wounds in operation Iraqi Freedom and operation Enduring Freedom. The Journal of trauma. 2008; 64:295-9.
13. French LM, Lange, R.T., Brickell, T.A. Subjective cognitive complaints and neuropsychological test performance following military-related traumatic brain injury. JRRD. 2014; 51:933-50.
14. CDC. Explosions and Blast Injuries: A Primer for Clinicians. In: Control CfD, editor.2008.

15. Cernak I, Noble-Haeusslein LJ. Traumatic brain injury: an overview of pathobiology with emphasis on military populations. *Journal of cerebral blood flow and metabolism : official journal of the International Society of Cerebral Blood Flow and Metabolism*. 2010; 30:255-66.
16. Teasdale G, Jennett B. Assessment of coma and impaired consciousness. A practical scale. *Lancet*. 1974; 2:81-4.
17. Jagger J, Fife D, Vernberg K, Jane JA. Effect of alcohol intoxication on the diagnosis and apparent severity of brain injury. *Neurosurgery*. 1984; 15:303-6.
18. Green SM. Cheerio, laddie! Bidding farewell to the Glasgow Coma Scale. *Annals of emergency medicine*. 2011; 58:427-30.
19. Lee LK. Controversies in the sequelae of pediatric mild traumatic brain injury. *Pediatric emergency care*. 2007; 23:580-3; quiz 4-6.
20. van der Naalt J. Prediction of outcome in mild to moderate head injury: a review. *Journal of clinical and experimental neuropsychology*. 2001; 23:837-51.
21. Dams-O'Connor K, Gibbons LE, Bowen JD, McCurry SM, Larson EB, Crane PK. Risk for late-life re-injury, dementia and death among individuals with traumatic brain injury: a population-based study. *Journal of neurology, neurosurgery, and psychiatry*. 2013; 84:177-82.
22. MacKenzie JD, Siddiqi F, Babb JS, Bagley LJ, Mannon LJ, Sinson GP, et al. Brain atrophy in mild or moderate traumatic brain injury: a longitudinal quantitative analysis. *AJNR American journal of neuroradiology*. 2002; 23:1509-15.
23. Xydakis MS, Bebarta VS, Harrison CD, Conner JC, Grant GA, Robbins AS. Tympanic-membrane perforation as a marker of concussive brain injury in Iraq. *The New England journal of medicine*. 2007; 357:830-1.
24. Blyth BJ, Bazarian JJ. Traumatic alterations in consciousness: traumatic brain injury. *Emergency medicine clinics of North America*. 2010; 28:571-94.
25. Hoge CW, McGurk D, Thomas JL, Cox AL, Engel CC, Castro CA. Mild traumatic brain injury in U.S. Soldiers returning from Iraq. *The New England journal of medicine*. 2008; 358:453-63.
26. French L, McCrea M, Baggett M. The Military Acute Concussion Evaluation (MACE). *Journal of Special Operations Medicine*. 2008; 8:68-77.
27. Coldren RL, Kelly MP, Parish RV, Dretsch M, Russell ML. Evaluation of the Military Acute Concussion Evaluation for use in combat operations more than 12 hours after injury. *Military medicine*. 2010; 175:477-81.
28. McCrea M, Iverson GL, McAllister TW, Hammeke TA, Powell MR, Barr WB, et al. An integrated review of recovery after mild traumatic brain injury (MTBI): implications for clinical management. *The Clinical neuropsychologist*. 2009; 23:1368-90.

29. Ponsford J, Draper K, Schonberger M. Functional outcome 10 years after traumatic brain injury: its relationship with demographic, injury severity, and cognitive and emotional status. *Journal of the International Neuropsychological Society : JINS*. 2008; 14:233-42.
30. Zink BJ. Traumatic brain injury outcome: concepts for emergency care. *Annals of emergency medicine*. 2001; 37:318-32.
31. Busch RM, McBride A, Curtiss G, Vanderploeg RD. The components of executive functioning in traumatic brain injury. *Journal of clinical and experimental neuropsychology*. 2005; 27:1022-32.
32. Kim E. Agitation, aggression, and disinhibition syndromes after traumatic brain injury. *NeuroRehabilitation*. 2002; 17:297-310.
33. Williams C, Wood RL. Alexithymia and emotional empathy following traumatic brain injury. *Journal of clinical and experimental neuropsychology*. 2010; 32:259-67.
34. Dinkel J, Drier A, Khalilzadeh O, Perlberg V, Czernecki V, Gupta R, et al. Long-term white matter changes after severe traumatic brain injury: a 5-year prospective cohort. *AJNR American journal of neuroradiology*. 2014; 35:23-9.
35. Yang FPG, Shetty, C., Lahue, S., Cooper, S., Nguyen, C., Sampat, M., Ghajar, M.J., Manley, G., Venugopal, S., Mukherjee, P. A longitudinal study of microstructural white matter changes after mild traumatic brain injury. . *Proc Int Soc Mag Reson Med*. 2011:346.
36. Palacios EM, Sala-Llloch R, Junque C, Fernandez-Espejo D, Roig T, Tormos JM, et al. Long-term declarative memory deficits in diffuse TBI: correlations with cortical thickness, white matter integrity and hippocampal volume. *Cortex; a journal devoted to the study of the nervous system and behavior*. 2013; 49:646-57.
37. Aoki Y, Inokuchi R, Gunshin M, Yahagi N, Suwa H. Diffusion tensor imaging studies of mild traumatic brain injury: a meta-analysis. *Journal of neurology, neurosurgery, and psychiatry*. 2012; 83:870-6.
38. Hulkower MB, Poliak DB, Rosenbaum SB, Zimmerman ME, Lipton ML. A decade of DTI in traumatic brain injury: 10 years and 100 articles later. *AJNR American journal of neuroradiology*. 2013; 34:2064-74.
39. Mac Donald CL, Johnson AM, Cooper D, Nelson EC, Werner NJ, Shimony JS, et al. Detection of blast-related traumatic brain injury in U.S. military personnel. *The New England journal of medicine*. 2011; 364:2091-100.
40. Wortzel HS, Kraus MF, Filley CM, Anderson CA, Arciniegas DB. Diffusion tensor imaging in mild traumatic brain injury litigation. *The journal of the American Academy of Psychiatry and the Law*. 2011; 39:511-23.

41. Honda M, Tsuruta R, Kaneko T, Kasaoka S, Yagi T, Todani M, et al. Serum glial fibrillary acidic protein is a highly specific biomarker for traumatic brain injury in humans compared with S-100B and neuron-specific enolase. *The Journal of trauma*. 2010; 69:104-9.
42. Papa L, Lewis LM, Falk JL, Zhang Z, Silvestri S, Giordano P, et al. Elevated levels of serum glial fibrillary acidic protein breakdown products in mild and moderate traumatic brain injury are associated with intracranial lesions and neurosurgical intervention. *Annals of emergency medicine*. 2012; 59:471-83.
43. Papa L, Lewis LM, Silvestri S, Falk JL, Giordano P, Brophy GM, et al. Serum levels of ubiquitin C-terminal hydrolase distinguish mild traumatic brain injury from trauma controls and are elevated in mild and moderate traumatic brain injury patients with intracranial lesions and neurosurgical intervention. *The journal of trauma and acute care surgery*. 2012; 72:1335-44.
44. Greenwald BD, Burnett DM, Miller MA. Congenital and acquired brain injury. 1. Brain injury: epidemiology and pathophysiology. *Archives of physical medicine and rehabilitation*. 2003; 84:S3-7.
45. Ghajar J. Traumatic brain injury. *Lancet*. 2000; 356:923-9.
46. Gruen P. Surgical management of head trauma. *Neuroimaging clinics of North America*. 2002; 12:339-43.
47. Cruz J, Minoja G, Okuchi K, Facco E. Successful use of the new high-dose mannitol treatment in patients with Glasgow Coma Scale scores of 3 and bilateral abnormal pupillary widening: a randomized trial. *Journal of neurosurgery*. 2004; 100:376-83.
48. Curry R, Hollingworth W, Ellenbogen RG, Vavilala MS. Incidence of hypo- and hypercarbia in severe traumatic brain injury before and after 2003 pediatric guidelines. *Pediatric critical care medicine : a journal of the Society of Critical Care Medicine and the World Federation of Pediatric Intensive and Critical Care Societies*. 2008; 9:141-6.
49. Maas AI, Stocchetti N, Bullock R. Moderate and severe traumatic brain injury in adults. *The Lancet Neurology*. 2008; 7:728-41.
50. Marshall LF. Head injury: recent past, present, and future. *Neurosurgery*. 2000; 47:546-61.
51. Dunn IF, Ellegala, D.B. Decompressive hemicraniectomy in the management of severe traumatic brain injury. *Acute Brain and Spinal Cord Injury: Evolving Paradigms and Management: Informa Health Care*; 2008. p. 1-2.
52. Risdall JE, Menon DK. Traumatic brain injury. *Philosophical transactions of the Royal Society of London Series B, Biological sciences*. 2011; 366:241-50.
53. Ling G, Bandak F, Armonda R, Grant G, Ecklund J. Explosive blast neurotrauma. *Journal of neurotrauma*. 2009; 26:815-25.

54. Silverberg ND, Iverson, G.L. Is Rest After Concussion "The Best Medicine?": Recommendations for Activity Resumption Following Concussion in Athletes, Civilians, and Military Service Members. *Journal of Head Trauma Rehabilitation*. 2013; 28:250-8.
55. Spira JL, Lathan CE, Bleiberg J, Tsao JW. The impact of multiple concussions on emotional distress, post-concussive symptoms, and neurocognitive functioning in active duty United States marines independent of combat exposure or emotional distress. *Journal of neurotrauma*. 2014; 31:1823-34.
56. Turner-Stokes L, Disler PB, Nair A, Wade DT. Multi-disciplinary rehabilitation for acquired brain injury in adults of working age. *The Cochrane database of systematic reviews*. 2005;Cd004170.
57. Thornton KE, Carmody DP. Efficacy of traumatic brain injury rehabilitation: interventions of QEEG-guided biofeedback, computers, strategies, and medications. *Applied psychophysiology and biofeedback*. 2008; 33:101-24.
58. Comper P, Bisschop SM, Carnide N, Tricco A. A systematic review of treatments for mild traumatic brain injury. *Brain injury : [BI]*. 2005; 19:863-80.
59. Silver JM, McAllister TW, Arciniegas DB. Depression and cognitive complaints following mild traumatic brain injury. *The American journal of psychiatry*. 2009; 166:653-61.
60. Agrawal A, Timothy J, Pandit L, Manju M. Post-traumatic epilepsy: an overview. *Clinical neurology and neurosurgery*. 2006; 108:433-9.
61. Deb S, Crownshaw T. The role of pharmacotherapy in the management of behaviour disorders in traumatic brain injury patients. *Brain injury : [BI]*. 2004; 18:1-31.
62. Rosenthal M, Christensen, B.K., Ross, T.P. Depression following traumatic brain injury. *Archives of physical medicine and rehabilitation*. 1998; 79:90-103.
63. Malec JF. Impact of comprehensive day treatment on societal participation for persons with acquired brain injury. *Archives of physical medicine and rehabilitation*. 2001; 82:885-95.
64. Cicerone KD, Mott T, Azulay J, Friel JC. Community integration and satisfaction with functioning after intensive cognitive rehabilitation for traumatic brain injury. *Archives of physical medicine and rehabilitation*. 2004; 85:943-50.
65. Lew HL, Poole JH, Guillory SB, Salerno RM, Leskin G, Sigford B. Persistent problems after traumatic brain injury: The need for long-term follow-up and coordinated care. *Journal of rehabilitation research and development*. 2006; 43:vii-x.
66. Kissinger DB. Traumatic brain injury and employment outcomes: integration of the working alliance model. *Work (Reading, Mass)*. 2008; 31:309-17.

67. Zumstein MA, Moser M, Mottini M, Ott SR, Sadowski-Cron C, Radanov BP, et al. Long-term outcome in patients with mild traumatic brain injury: a prospective observational study. *The Journal of trauma*. 2011; 71:120-7.
68. Vanderploeg RD, Curtiss G, Belanger HG. Long-term neuropsychological outcomes following mild traumatic brain injury. *Journal of the International Neuropsychological Society : JINS*. 2005; 11:228-36.
69. Vanderploeg RD, Curtiss G, Luis CA, Salazar AM. Long-term morbidities following self-reported mild traumatic brain injury. *Journal of clinical and experimental neuropsychology*. 2007; 29:585-98.
70. Fischer H. A Guide to U.S. Military Casualty Statistics: Operation Inherent Resolve, Operation New Dawn, Operation Iraqi Freedom, and Operation Enduring Freedom In: Service CR, editor. 2014.
71. Rapoport MJ. Depression following traumatic brain injury: epidemiology, risk factors and management. *CNS drugs*. 2012; 26:111-21.
72. Pietrzak RH, Johnson DC, Goldstein MB, Malley JC, Southwick SM. Posttraumatic stress disorder mediates the relationship between mild traumatic brain injury and health and psychosocial functioning in veterans of Operations Enduring Freedom and Iraqi Freedom. *The Journal of nervous and mental disease*. 2009; 197:748-53.

A Link Between Clinical Predictors of Heterotopic Ossification and Histological Analysis for Improved Surgical Planning in Combat Injured Service Members

--Manuscript Draft--

Manuscript Number:	JBJS-D-15-00895
Full Title:	A Link Between Clinical Predictors of Heterotopic Ossification and Histological Analysis for Improved Surgical Planning in Combat Injured Service Members
Article Type:	Clinical
Keywords:	heterotopic ossification; ectopic bone; wounded warrior; trauma; mineral apposition rate
Corresponding Author:	Brad Michael Isaacson, PhD, MBA, MSF Henry Jackson Foundation Bethesda, MD UNITED STATES
Corresponding Author E-Mail:	bmisaacon@gmail.com
Corresponding Author Secondary Information:	
Corresponding Author's Institution:	Henry Jackson Foundation
Corresponding Author's Secondary Institution:	
First Author:	Brad Michael Isaacson, PhD, MBA, MSF
First Author Secondary Information:	
Order of Authors:	Brad Michael Isaacson, PhD, MBA, MSF Benjamin Potter, MD Roy Bloebaum Tyler Epperson Brooke Kawaguchi Thomas Swanson Paul Pasquina
Order of Authors Secondary Information:	
Additional Information:	
Question	Response
Is this a clinical trial? This is defined as any clinical research where patients are being randomized into two treatment groups OR where patients are being followed prospectively comparing two different treatments.	No
Was this study NIH funded?	No
Have any of the illustrations or tables used in this article been published previously (i.e. does another party now own the copyright to any illustration or table)?	No
How will this work influence the practice of Orthopaedics?	This study utilizes advanced histological measurements and provides direct quantitative evidence of ectopic bone growth. Further assessment may lead to improved surgical planning to reduce recurrence and help explain the etiology of this

	debilitating bone disease.
(Optional) Please provide your Twitter username ("handle"). This may be used for marketing purposes if the paper is published in The Journal. If available, please also include your institution's Twitter handle. This will help gain exposure for both you and your institution.	
Abstract:	<p>Background: Heterotopic ossification (HO) is a debilitating condition that occurs following traumatic injury and may restrict range of motion and delay rehabilitation. The timing and efficacy of surgical resection have varied widely, and a gap exists between clinical predictors of HO recurrence and histological analysis. Peer-reviewed literature depicts HO as a metabolically active osseous tissue, but there is no quantifiable evidence to optimize surgical timing and reduce recurrence.</p> <p>Methods: Thirty-three service members at ***Blinded by JBJS*** with symptomatic HO were enrolled in an institutional review board-approved study. Participants took oxytetracycline on four scheduled days prior to HO resection to determine the mineral apposition rate (MAR; i.e., bone growth rate).</p> <p>Results: Detailed histological analyses included scanning electron microscopy with backscattered electron imaging and light microscopy. Data indicated that the MAR of trauma-induced HO was approximately 1.7 $\mu\text{m}/\text{day}$ at the time of surgical intervention, a value 1.7x higher than non-pathological human bone. The MAR and post-operative alkaline phosphatase (AP) values and AP pre-operative levels and the percent of osteoblastic activity were demonstrated to be positively related and statistically significant ($p=0.509$, $p=0.026$, $n=19$) and ($p=0.522$, $p=0.004$, $n=29$) respectively. When data was analyzed only within a two-year period from injury to excision (thereby removing outliers that were significantly longer than counterparts) and traumatic brain injury and non-steroidal anti inflammatory drugs were controlled for in the statistical analysis (known correlates with HO development), MAR and recurrence severity were significantly related ($p=-0.572$, $p=0.041$, $n=11$).</p> <p>Conclusion: Data from this study provides a link between bench top research and bedside care, and demonstrates that the MAR is elevated in HO and correlated with recurrence risk; however, a larger sample size and more clinical factors are needed to refine this model. Enhanced HO understanding may be achieved through further clinical study and/or the development of a physiologic translatable animal model.</p> <p>Level of Evidence for Primary Research: Level II, Development of diagnostic criteria (consecutive patients with consistently applied reference standard and blinding)</p>

17 August 2015

Dear Journal of Bone & Joint Surgery Editorial Team:

Enclosed is our manuscript entitled, "A Link Between Clinical Predictors of Heterotopic Ossification and Histological Analysis for Improved Surgical Planning in Combat Injured Service Members" that we submit for publication. Heterotopic ossification (HO) is a debilitating condition that occurs predominately following traumatic injury and may restrict range of motion and delay rehabilitation. Historical recommendations regarding the timing and efficacy of surgical resection have varied widely, and a gap exists between clinical predictors of HO recurrence and histological analysis. Therefore, thirty-three service members with symptomatic ectopic bone were enrolled in an institutional review board-approved prospective study. Data from this study provided a link between bench top research and bedside care, and demonstrates that the mineral apposition rate (ie bone growth rate) was elevated in HO and correlated with recurrence risk. Further clinical study and/or the development of a physiologic translatable animal model that carefully isolates each predictor variable may significantly advance the standard of care.

All listed co-authors are free from any conflicting interests and each has contributed significantly to this document. This manuscript has not been published previously nor is it being considered for publication elsewhere.

We look forward to your review of our manuscript and thank you for your time.

Best wishes,

A handwritten signature in black ink, appearing to read "Br Isaacson", with a stylized, flowing script.

Brad M. Isaacson, PhD, MBA, MSF
Lead Scientist / Program Manager
Henry M. Jackson Foundation
The Center for Rehabilitation Sciences Research
Cell: 610-772-7252
Email: brad.isaacson.ctr@usuhs.edu

A Link Between Clinical Predictors of Heterotopic Ossification and Histological Analysis for Improved Surgical Planning in Combat Injured Service Members

Isaacson BM¹⁻², Potter BK⁴⁻⁵, Bloebaum RD⁶⁻⁷, Epperson RT⁶, Kawaguchi BS⁶, Swanson TM², Pasquina PF²⁻³

Affiliation: ¹The Henry M. Jackson Foundation for the Advancement of Military Medicine; ²The Center for Rehabilitation Sciences Research, Department of Physical Medicine & Rehabilitation, Uniformed Services University of Health Sciences; ³Department of Rehabilitation, Walter Reed National Military Medical Center; ⁴Department of Orthopaedics, Walter Reed National Military Medical Center; ⁵Department of Surgery, Uniformed Services University of Health Sciences; ⁶Bone and Joint Research Laboratory, Department of Veterans Affairs; ⁷University of Utah, Departments of Bioengineering and Biology

Grant & Financial Support: This material is based upon work supported by the Department of the US Army under Award Numbers W81XWH-12-2-0017 to the Henry M. Jackson Foundation for the Advancement of Military Medicine, Inc. and the Center for Rehabilitation Science Research, Department of Physical Medicine & Rehabilitation, Uniformed Services University (HU0001-11-1-0004 and HU0001-15-2-0003) and a private donation from the Wounded Warrior Amputee Softball Team.

Disclosures: N/A

Conflicts of Interest: The authors have no conflicts of interest to disclose.

Disclaimer: The opinions or assertions contained herein are the private views of the authors and are not to be construed as official or as reflecting the views of the Department of the Army, the Department of Defense, or the United States government.

Corresponding Author Information:

Brad M. Isaacson, PhD, MBA, MSF

Henry M. Jackson Foundation

6720A Rockledge Drive #100

Bethesda, MD 20817

Phone: 610-772-7252

Email: bmisaacson@gmail.com

- 1 **A Link Between Clinical Predictors of Heterotopic Ossification and Histological Analysis**
- 2 **for Improved Surgical Planning in Combat Injured Service Members**

ABSTRACT

Background: Heterotopic ossification (HO) is a debilitating condition that occurs following traumatic injury and may restrict range of motion and delay rehabilitation. The timing and efficacy of surgical resection have varied widely, and a gap exists between clinical predictors of HO recurrence and histological analysis. Peer-reviewed literature depicts HO as a metabolically active osseous tissue, but there is no quantifiable evidence to optimize surgical timing and reduce recurrence.

Methods: Thirty-three service members at ***Blinded by JBJS*** with symptomatic HO were enrolled in an institutional review board-approved study. Participants took oxytetracycline on four scheduled days prior to HO resection to determine the mineral apposition rate (MAR; i.e., bone growth rate).

Results: Detailed histological analyses included scanning electron microscopy with backscattered electron imaging and light microscopy. Data indicated that the MAR of trauma-induced HO was approximately 1.7 $\mu\text{m}/\text{day}$ at the time of surgical intervention, a value 1.7x higher than non-pathological human bone. The MAR and post-operative alkaline phosphatase (AP) values and AP pre-operative levels and the percent of osteoblastic activity were demonstrated to be positively related and statistically significant ($p=0.509$, $p=0.026$, $n=19$) and ($p=0.522$, $p=0.004$, $n=29$) respectively. When data was analyzed only within a two-year period from injury to excision (thereby removing outliers that were significantly longer than counterparts) and traumatic brain injury and non-steroidal anti inflammatory drugs were controlled for in the statistical analysis (known correlates with HO development), MAR and recurrence severity were significantly related ($p=-0.572$, $p=0.041$, $n=11$).

25 **Conclusion:** Data from this study provides a link between bench top research and bedside care,
26 and demonstrates that the MAR is elevated in HO and correlated with recurrence risk; however,
27 a larger sample size and more clinical factors are needed to refine this model. Enhanced HO
28 understanding may be achieved through further clinical study and/or the development of a
29 physiologic translatable animal model.

30 **Level of Evidence for Primary Research:** Level II, Development of diagnostic criteria
31 (consecutive patients with consistently applied reference standard and blinding)

INTRODUCTION

Heterotopic ossification (HO) is abnormal osseous tissue that occurs in the musculature and periarticular regions following tissue injury and inflammation.¹ Although ectopic bone may develop from rare genetic disorders,²⁻⁴ it is most frequently observed following orthopedic trauma,^{2, 5-12} burns,^{13, 14} arthroplasty,¹⁵⁻²⁰ spinal cord injury (SCI),²¹⁻²⁴ and traumatic brain injury (TBI).^{23, 25-27} HO has been reported to occur in 20-30% of SCI, 10-20% of closed head injuries and following 16-53% of total hip arthroplasty procedures.^{28, 29}

In most general population cases, HO following traumatic insult is usually radiographically minimal, clinically asymptomatic, and does not necessitate surgical intervention. However, for military service members injured by blasts sustained in the conflicts in Afghanistan and Iraq, the prognosis is quite different. These armaments generate extensive polytrauma, and hallmark injury profiles during overseas combat have included limb loss, TBI/SCI and HO.^{1, 30-32} In fact, 1,573 wounded warriors have sustained one or more major limb amputations in the Operation Iraqi Freedom (OIF), Operation Enduring Freedom (OIF) and Operation New Dawn (OND) missions between the periods of 2000 and 2014;³³ approximately 63%-65% of these individuals experience post-traumatic HO^{2, 6, 10} and 20%-40% require surgical excision.^{6, 34-36} Symptomatic HO is problematic for service members since it delays rehabilitation regimens, causes pain, limits range of motion, and requires modifications to prosthetic limb componentry and socket size.^{8, 34}

Wounded warriors represent a unique patient population given their relative youth, high fitness level prior to injury, and desire to aggressively rehabilitate in order to return to active duty or civilian recreational sports and activities.³⁷ Therefore, if/when ectopic bone becomes evident

(typically between one to twelve weeks after injury)^{38, 39} patients may request that their mass be removed immediately. However, deciding when to excise HO requires careful consideration since delayed limb and patient immobilization may lead to fibro-fatty proliferation, muscle contracture, disuse osteoporosis, cartilage erosion and bone and fibrous ankylosis,^{23, 39} whereas premature resection may lead to aggressive HO recurrence. While results from early resection have remained promising, premature surgical procedures often result in more florid ectopic bone regrowth; Genêt et al. noted that HO recurrence was present with radiographic and clinical investigation between 82%-100% and 17%-58% of the cases respectively.⁴⁰

Early attempts to correlate HO recurrence with clinical predictors focused primarily on timing of the excision surgery and the severity of the neurologic insult; however, these attempts were unsuccessful.^{2, 40} Genêt et al. provided the general recommendation that “HO should be carried out when it begins to be troublesome, as soon as comorbid factors are under control and the HO is sufficiently constituted for excision.”⁴⁰ While this is logical, this recommendation lacks an objective measurement tool as to what exactly defines “sufficiently constituted” (i.e., mature), and does not address the absence of histological markers for optimizing resection schedules.

In an effort to bridge the clinical and histological gap, our team planned a prospective research study of combat injured service members who required removal of ectopic bone. The goals of this study were to use advanced imaging tools to (a) provide direct quantitative evidence of ectopic bone growth via the mineral apposition rate (MAR), percent osteoblast (%OBA), osteoclast (%OCA) and resting bone (%RB), (b) further understand HO’s architecture through scanning electron microscopy (SEM), and (c) to assess relationships between ectopic bone

severity/recurrence with demographic information and previously attributed predictors (neurological injury, gender, etc.) in order to optimize surgical planning. Quantifying the metabolic rate of HO may validate conventionally used measures to determine ectopic bone development (pre-operative AP, nuclear scintigraphic (i.e., “bone scan”) activity, and radiographic evidence of HO maturity). It was hypothesized that the presence of the elevated HO MAR, greater than traditional human bone remodeling (1 $\mu\text{m}/\text{day}$)⁴¹ would be a predictor of HO recurrence.

METHODS

Service members treated between the periods of June 2012 and March 2015 with symptomatic combat-related HO were included in this institutional review board-approved study. Participants were excluded if they were less than 18 years of age, allergic to tetracycline, or current/past usage of tetracycline within 3 months of enrollment. Patients were recruited through orthopedic surgeon referral after counseling and confirming that surgical resection was necessary and planned. All participants signed an informed consent document and were treated per the standard of care, other than that each participant was asked to take oxytetracycline (250mg/tid) on 4 separate dates prior to their scheduled surgery to determine their MAR (i.e. bone growth rate). Dosing was slightly variable per the participant’s clinical schedule, but typically consisted of a 2 day dosing period, minimal of a 3 day hiatus, 2 day dosing period, 2 day washout, and then surgical excision. Lastly, the timing of surgical intervention was based on the clinical standard for assessing HO maturation (AP levels, cortication and stability on serial orthogonal radiographs, and consideration for TBI) and was at the surgeon’s discretion.

Clinical

Demographic information and injury data was captured for each participant using the local electronic medical record systems. Specific recorded information included gender, age, date of injury, height and weight prior to injury, injury-to-excision latency, the injury mechanism which caused the limb loss, HO pre-operative and post-operative serum AP levels, history of non-steroidal anti-inflammatory (NSAID) use, TBI diagnosis, and HO anatomical location. TBI was coded as ordinal data, with 0=none, 1=mild, 2=moderate and 3=severe. Each patient's radiographic data was also blinded and reviewed by an attending orthopedic surgeon to assess HO severity prior to resection and recurrence 3-6 months post-operatively. Ectopic bone severity and recurrence were based on the Walter Reed method which uses anteroposterior and lateral radiographs to segment individuals based on the amount of ectopic bone within their residual limb (0%, none; < 25%, mild; 25%-50%, moderate; > 50%, severe).⁶

Histology

Following surgical intervention, HO samples were deidentified, and processed to perform post-operative analysis. All specimens were photographed, radiographed, fixed in formalin, dehydrated in ascending grades of ethanol and embedded in polymethylmethacrylate according to standard laboratory procedures (Figure 1).^{42, 43} Two millimeter slices were sectioned using a high-speed, slow-feed cut-off saw with a diamond-impregnated rotary blade. HO sections were ground, polished and sputter-coated with carbon to increase conductivity for SEM analysis. Three specimens from each patient's HO were analyzed with backscattered electron imaging (BSE) at 10-2000x magnifications, working distance of 15mm, and 20kV accelerated voltage (Figures 2-5). Following SEM examination, the HO cross-sections were ground to approximately

75µm, polished, and prepared for MAR analysis. To calculate the bone growth rate, 3 bone sections were randomly selected which had double labeling and 63 total data points were measured at an average of 200x magnification using a mercury lamp microscope. The width of the newly mineralized bone layer was calculated in units of microns per day (µm/day), and was determined by measuring the distance between the midline of two parallel fluorescent labels (Equation 1). The numbers of double and single labels were also counted to assess the metabolic activity of the resected HO bone (Figure 7).

$$\text{MAR}(\mu\text{m}/\text{day}) = \frac{\sum x(e)(\pi/4)}{nt}$$

Σ_x = sum of all the measurements between double labels

π/4 = is the obliquity correction factor

n = total number of measurements

t = time interval expressed (days)

Equation 1: Formula for calculating MAR

Each bone slide was stained using Sanderson's bone stain and 30 light microscopic images were analyzed with light microscopy to compute the %OBA, %OCA and %RB by determining the proportion of quiescent and metabolically active bone (Figure 8).

RESULTS

Demographic Information

Forty-six service members were initially enrolled in this research study and met the inclusion criteria. However, 13 subjects were excluded since they did not adhere to the tetracycline dosing schedule (which would have prevented MAR assessment) or because of an infection or comorbid injury required immediate surgical intervention. Thus, 33 service members who experienced

symptomatic HO following combat-related trauma are reported herein. Thirty-two (97%) of the subjects were male and the average height and weight prior to injury was 69 \pm 3 inches and 186 \pm 23 pounds respectively. IEDs accounted for 76% of the injuries (25/33) followed by 15% “other”(5/33) which consisted of gun shot wounds, suicide bomber attacks and training injuries, 6% motor vehicle accident (2/33), and 3% RPG (1/33). Subjects were 27 \pm 6 years of age at the time of injury and ectopic bone resection occurred 13 \pm 9 months from the date of their traumatic insult. Pre-operative AP levels (recorded 1-3 months prior to surgery) were measured at 111 \pm 44 ui/L and post-operative AP levels (measured 3-6 months after surgical intervention) were 85 \pm 26 ui/L. HO occurred in 20 patients with transfemoral amputations (61%), six with transtibial amputations (18%), four upper extremity amputations (12%) and three hip disarticulations (9%). TBI was reported in 67% of the subjects (20 mild, 1 moderate, and 1 severe). Pre-operative radiographs using the Walter Reed HO severity scoring methodology resulted in 15 cases of mild HO (46%), 10 moderate (30%) and eight severe (24%). Post-operative review greater than 3 months after initial surgery showed no signs of recurrence in 25 subjects (76%), a minimal non-clinically relevant amount of ectopic bone in 4 subjects (12%), mild amount in 4 subjects which may require further observation (12%).

Histology

Histological data indicated that MAR levels from traumatic injury were approximately 1.7 times higher than non-pathological human bone at the time of surgical intervention (1.7 \pm 0.5 μ m/day, range: 1.1-3.7 μ m/day) (Figure 9). SEM images showed HO in varying stages of remodeling with %OBA, %OCA and %RB values at 28.1 \pm 14.9%, 8.3 \pm 5.8% and 63.6 \pm 19.8% respectively.

BSE demonstrated that the pathological masses were a composite structure of cortical (Figure 2b) and cancellous bone (Figure 6b), with bone chips and newly formed woven bone (Figures 5c). A wide range of low mineral to highly mineralized regions was noted within the HO structure. The low mineralized bone suggested recent appositional bone formation. Eroded resorption fronts along the periphery of bone fragments, as well as other regions of the newly formed tissue, complemented the ongoing remodeling (Figure 3a). Osteon type structures along with woven bone formation demonstrated the complexity of remodeling and bone formation that had occurred.

Bivariate Pearson correlations coefficients (ρ) indicated that MAR and HO anatomical location were significantly associated ($\rho=0.353$, $p=0.047$, $n=32$) with rates highest for upper extremities (2.6 ± 1.1 $\mu\text{m/day}$, range: 1.5-3.7 $\mu\text{m/day}$), followed by pelvis/hip (1.8 ± 0.3 $\mu\text{m/day}$, range: 1.6-2.1 $\mu\text{m/day}$), transfemoral ($1.6\pm 0.2\mu\text{m/day}$, range: 1.1-2.0 $\mu\text{m/day}$) and transtibial (1.4 ± 0.3 $\mu\text{m/day}$, range: 1.1-2.0 $\mu\text{m/day}$).

A direct relationship between histological markers and clinical predictors was established between the MAR and post-operative AP values ($\rho=0.509$, $p=0.026$, $n=19$), and AP pre-operative levels and the %OBA ($\rho=0.522$, $p=0.004$, $n=29$). The number of double labels counted during MAR analysis was significantly related with pre-operative AP levels ($\rho=0.430$, $p=0.032$, $n=25$). Furthermore, the MAR and the time from injury to excision were significantly and directly related ($\rho=0.399$, $p=0.024$, $n=32$).

When MAR was compared to HO recurrence, there was no significant relationship ($\rho=-0.285$,

p=0.120, n=31) identified with the numbers available. However, when data was analyzed only within a two-year period from injury to excision (thereby removing outliers that were significantly longer period than counterparts) and TBI and NSAID use were controlled for in the statistical analysis (known correlates with HO development), MAR and recurrence severity were significantly related ($\rho=-0.572$, $p=0.041$, $n=11$).

Linear regression analysis indicated that a significant relationship existed between MAR and several predictors. Data indicated that there was only an average 2.4% error between the predicted and actual MAR rates when using the following equation: $MAR = 2.362 + 0.007*AP$ levels at the time of surgery (pre-op) $- 0.008*$ weight of the patient prior to injury $+ 0.177*$ TBI classification (0-3 scoring system noted above) (Figure 10).

DISCUSSION

While the peer-review literature is replete with text suggesting that HO is more metabolically active than non-pathological bone,^{28, 44-46} to date, there has not been a study to directly quantify this activity. MAR has been used to evaluate the grow rate of human and animal cortical and cancellous bone,⁴⁷ but this technique has not been utilized to examine ectopic bone growth. The current study addresses this limitation and suggests that ectopic bone growth is approximately 1.7 $\mu\text{m}/\text{day}$ in traumatically injured patients, a rate 1.7x higher than non-pathological human bone. Furthermore, detailed BSE imaging showed HO as a cortical and cancellous hybrid with varying decrees of vascularity and mineralization. This finding may impact clinical practice since one of the hallmarks for deciding when to remove ectopic bone requires waiting until a well-defined neocortex to form which suggests HO maturity; however, data from this study

indicates that in some cases, this may lead to a protracted time period prior to excision if only or predominantly trabecular bone forms.

The most significant findings from this study include the new knowledge that there is a direct link between clinical predictors of HO and post-operative histological analysis. When data was analyzed on an aggregate level, MAR directly correlated with post-operative AP counts. This association is physiologically sound, since as osteoblasts actively deposit unmineralized bone (as indicated by the elevated MAR rates), these cells also release AP, which assist in the calcification process. This tightly coupled bone remodeling process clearly exists for HO as well as non-pathological bone, as highlighted in this study and confirmed through single and double flurochrome labeling.

In our samples, ectopic bone manifested most rapidly in the upper extremity, followed by pelvic region, above the knee, and lastly below the knee in wounded warriors following limb loss. As noted in detail by Isaacson et al.,³⁰ the use of IEDs and battle field tourniquets may in part explain the increased amount of ectopic bone noted in wounded warriors during the recent conflicts. A blast-injury drastically changes the micro-environment in the residual limb (pH, oxygenation, perfusion, etc.) and may trigger a cascade of chemotactic agents and upregulation of vascular endothelial growth factor, transforming growth factor beta, fibroblast growth factor and glucose transporters.⁴⁸ However, previous reports have indicated that increased HO volume most notably occurs in areas with increased muscle mass (and higher resident mesenchymal progenitor cell counts),²² whereas this study suggests that if HO develops, its progression may be

linked with the anatomical location and the upper extremity could be impacted more rapidly than the lower limb.

The MAR was determined to be positively correlated and statistically significant. This would indicate that as the time between injury to surgical resection lengthened, the bone growth rate (MAR) increased as well. This relationship seems counterintuitive since one would expect that a more protracted period would lead to bone becoming quiescent or “mature.” This phenomenon is likely attributed to: (1) patients with extensive polytrauma/comorbid injuries required a longer period to have their HO excised and this included a unique subset of self-selected patients and (2) these individuals may have had concurrent fractures or neurological insult which may have confounded AP level analysis. To test this principle, our team restricted the time to excision to only within 1 year from injury (to isolate the most acute patients) and the relationship between MAR and surgical timing was nearly significant an inversely related ($p=-0.426$, $p=0.061$, $n=20$). The latter association is the most logical and reaffirms that further analysis is needed with an increased sample size and more medical information from each patient.

When MAR and HO recurrence was analyzed on an aggregate level, there was no statistical relationship. However, when MAR and HO recurrence was analyzed only within a 2 year time period and data was controlled for known HO correlates (TBI and NSAID usage), the relationship was significant, but inversely related. This would seem to indicate that as MAR increased, the likelihood for recurrence would decrease. As noted above, there are likely exogenous factors in this model that necessitate further investigation since one would expect less recurrence with lower metabolically active bone.

The MAR equation developed in this study ($MAR = 2.362 + 0.007 \times \text{AP levels at the time of surgery} - 0.008 \times \text{weight of the patient at time of injury} + 0.177 \times \text{TBI classification}$), provides additional insight for surgeons in order to plan their surgical procedures. However, until the questions posed above can be answered, clinical discretion continues to be required. In the future, a carefully designed, physiologic and translatable large animal model may be developed which accurately reflects the clinical condition (and includes tourniquet and wound vacuum usage/duration, positive infection signals, controlled blasts, etc.) and may further our understanding of the etiology and pathophysiology of HO.

CONCLUSION

HO remains a frequent and troublesome clinical complication following both military and civilian trauma. While some patients will not develop HO following traumatic injury or present asymptotically, others may experience florid symptomatic growth within a residual limb or periarticular space. Therefore, developing a sound link between clinical predictors and histological analysis holds tremendous value and may help surgeons improve their planning of HO excision, as well as refine patient counseling regarding recurrence risk. Data from this study highlights some direct relationships between bench top and bedside; however, additional factors must be further investigated to directly correlate MAR findings with development and recurrence. In this study, MAR and post-operative AP values were demonstrated to be positively related and statistically significant.

REFERENCES

1. Isaacson BM, Stinstra JG, MacLeod RS, Pasquina PF, Bloebaum RD. Developing a quantitative measurement system for assessing heterotopic ossification and monitoring the bioelectric metrics from electrically induced osseointegration in the residual limb of service members. *Annals of biomedical engineering*. 2010 Sep;38(9):2968-78.
2. Forsberg JA, Potter BK. Heterotopic ossification in wartime wounds. *Journal of surgical orthopaedic advances*. 2010 Spring;19(1):54-61.
3. Atkinson GJ, Lee MY, Mehta MK. Heterotopic ossification in the residual lower limb in an adult nontraumatic amputee patient. *Am J Phys Med Rehabil*. 2010 Mar;89(3):245-8. Epub 2009/12/08.
4. McCarthy EF, Sundaram M. Heterotopic ossification: a review. *Skeletal Radiol*. 2005 Oct;34(10):609-19. Epub 2005/09/01.
5. Potter BK, Burns TC, Lacap AP, Granville RR, Gajewski D. Heterotopic ossification in the residual limbs of traumatic and combat-related amputees. *The Journal of the American Academy of Orthopaedic Surgeons*. 2006;14(10 Spec No.):S191-7.
6. Potter BK, Burns TC, Lacap AP, Granville RR, Gajewski DA. Heterotopic ossification following traumatic and combat-related amputations. Prevalence, risk factors, and preliminary results of excision. *The Journal of bone and joint surgery American volume*. 2007 Mar;89(3):476-86.
7. Potter BK, Scoville CR. Amputation is not isolated: an overview of the US Army Amputee Patient Care Program and associated amputee injuries. *The Journal of the American Academy of Orthopaedic Surgeons*. 2006;14(10 Spec No.):S188-90.

- 306 8. Dudek NL, DeHaan MN, Marks MB. Bone overgrowth in the adult traumatic amputee.
307 American journal of physical medicine & rehabilitation / Association of Academic Physiatrists.
308 2003 Nov;82(11):897-900.
- 309 9. Brumback RJ, Wells JD, Lakatos R, Poka A, Bathon GH, Burgess AR. Heterotopic
310 ossification about the hip after intramedullary nailing for fractures of the femur. J Bone Joint
311 Surg Am. 1990 Aug;72(7):1067-73. Epub 1990/08/01.
- 312 10. Forsberg JA, Pepek JM, Wagner S, Wilson K, Flint J, Andersen RC, Tadaki D, Gage FA,
313 Stojadinovic A, Elster EA. Heterotopic ossification in high-energy wartime extremity injuries:
314 prevalence and risk factors. J Bone Joint Surg Am. 2009 May;91(5):1084-91. Epub 2009/05/05.
- 315 11. Vocke AK, Schmid A. Osseous overgrowth after post-traumatic amputation of the lower
316 extremity in childhood. Arch Orthop Trauma Surg. 2000;120(7-8):452-4. Epub 2000/09/01.
- 317 12. Sawyer JR, Kapoor M, Gonzales MH, Warner WC, Jr., Canale ST, Beaty JH. Heterotopic
318 ossification of the hip after non-accidental injury in a child: case report. J Pediatr Orthop. 2009
319 Dec;29(8):865-7. Epub 2009/11/26.
- 320 13. Gaur A, Sinclair M, Caruso E, Peretti G, Zaleske D. Heterotopic ossification around the
321 elbow following burns in children: results after excision. J Bone Joint Surg Am. 2003 Aug;85-
322 A(8):1538-43. Epub 2003/08/20.
- 323 14. Kubacek V, Fait M, Poul J. A case of heterotopic ossification in the hip joint area
324 following skin burn. Acta Chir Plast. 1977;19(3-4):209-14. Epub 1977/01/01.
- 325 15. DeLee J, Ferrari A, Charnley J. Ectopic bone formation following low friction
326 arthroplasty of the hip. Clin Orthop Relat Res. 1976 Nov-Dec(121):53-9. Epub 1976/11/01.
- 327 16. Ahrengart L. Periarticular heterotopic ossification after total hip arthroplasty. Risk factors
328 and consequences. Clin Orthop Relat Res. 1991 Feb(263):49-58. Epub 1991/02/01.

- 329 17. Errico TJ, Fetto JF, Waugh TR. Heterotopic ossification. Incidence and relation to
330 trochanteric osteotomy in 100 total hip arthroplasties. Clin Orthop Relat Res. 1984
331 Nov(190):138-41. Epub 1984/11/01.
- 332 18. Hierton C, Blomgren G, Lindgren U. Factors associated with heterotopic bone formation
333 in cemented total hip prostheses. Acta Orthop Scand. 1983 Oct;54(5):698-702. Epub 1983/10/01.
- 334 19. Kircher J, Martinek V, Mittelmeier W. Heterotopic ossification after minimally invasive
335 rotator cuff repair. Arthroscopy. 2007 Dec;23(12):1359 e1-3. Epub 2007/12/08.
- 336 20. Ritter MA, Vaughan RB. Ectopic ossification after total hip arthroplasty. Predisposing
337 factors, frequency, and effect on results. The Journal of bone and joint surgery American
338 volume. 1977 Apr;59(3):345-51.
- 339 21. Goldman J. Heterotopic ossification in spinal cord injuries. Physiotherapy. 1980
340 Jul;66(7):219-20. Epub 1980/07/01.
- 341 22. Furman R, Nicholas JJ, Jivoff L. Elevation of the serum alkaline phosphatase coincident
342 with ectopic-bone formation in paraplegic patients. The Journal of bone and joint surgery
343 American volume. 1970 Sep;52(6):1131-7.
- 344 23. Cipriano CA, Pill SG, Keenan MA. Heterotopic ossification following traumatic brain
345 injury and spinal cord injury. J Am Acad Orthop Surg. 2009 Nov;17(11):689-97. Epub
346 2009/11/03.
- 347 24. Hsu JD, Sakimura I, Stauffer ES. Heterotopic ossification around the hip joint in spinal
348 cord injured patients. Clinical orthopaedics and related research. 1975 Oct(112):165-9.
- 349 25. Garland DE, Blum CE, Waters RL. Periarticular heterotopic ossification in head-injured
350 adults. Incidence and location. J Bone Joint Surg Am. 1980 Oct;62(7):1143-6. Epub 1980/10/01.

351 26. Garland DE, Miller G. Fractures and dislocations about the hip in head-injured adults.
352 Clin Orthop Relat Res. 1984 Jun(186):154-8. Epub 1984/06/01.

353 27. Garland DE, Hanscom DA, Keenan MA, Smith C, Moore T. Resection of heterotopic
354 ossification in the adult with head trauma. J Bone Joint Surg Am. 1985 Oct;67(8):1261-9. Epub
355 1985/10/01.

356 28. Shehab D, Elgazzar AH, Collier BD. Heterotopic ossification. Journal of nuclear
357 medicine : official publication, Society of Nuclear Medicine. 2002 Mar;43(3):346-53.

358 29. Vanden Bossche L, Vanderstraeten G. Heterotopic ossification: a review. Journal of
359 rehabilitation medicine. 2005 May;37(3):129-36.

360 30. isaacson BM, Swanson TM, Potter BK, Pasquina P. Tourniquet Use in Combat-Injured
361 Service Members: A Link with Heterotopic Ossification? Journal of Othopedic Research &
362 Reviews. 2014;6:27-31.

363 31. Isaacson BM, Weeks SR, Pasquina PF, Webster JB, Beck JP, Bloebaum RD. The road to
364 recovery and rehabilitation for injured service members with limb loss: a focus on Iraq and
365 Afghanistan. US Army Medical Department journal. 2010 Jul-Sep:31-6.

366 32. Isaacson BM, Weeks SR, Potter BK, Pasquina P, Bloebaum RD. Relationship Between
367 Volumetric Measurements of Heterotopic Ossification in Wounded Service Members and
368 Clinically Available Screening Tools. Journal of Prosthetics and Orthotics. 2012;24(3):138-43.

369 33. Fischer H. A Guide to U.S. Military Casualty Statistics: Operation Inherent Resolve,
370 Operation New
371 Dawn, Operation Iraqi Freedom, and Operation Enduring Freedom. CRS Report for Congress.
372 2014:1-9.

- 373 34. Potter B, Granville R, Bagg M, Forsberg J, Hayda R, Keeling J, Shrout J, Ficke J, Doukas
374 W, Shawen S, Smith D. Special Surgical Considerations for the Combat Casualty with Limb
375 Loss. In: Pasquina P, Cooper R, editors. Rehabilitation of Combat Casualties with Limb Loss.
376 Washington DC: Borden Institute 2010. p. 153-90.
- 377 35. Tintle SM, Baechler MF, Nanos GP, Forsberg JA, Potter BK. Reoperations following
378 combat-related upper-extremity amputations. The Journal of bone and joint surgery American
379 volume. 2012 Aug 15;94(16):e1191-6.
- 380 36. Tintle SM, Baechler MF, Nanos GP, Forsberg JA, Potter BK. Reoperations following
381 combat-related upper-extremity amputations. The Journal of bone and joint surgery American
382 volume. 2012 Aug 15;94(16):e1191-6.
- 383 37. Pasquina PF, Tsao JW, Collins DM, Chan BL, Charrow A, Karmarkar AM, Cooper, RA.
384 Quality of medical care provided to service members with combat-related limb amputations:
385 report of patient satisfaction. Journal of rehabilitation research and development.
386 2008;45(7):953-60.
- 387 38. Spencer JD, Missen GA. Pseudomalignant heterotopic ossification ("myositis
388 ossificans"). Recurrence after excision with subsequent resorption. J Bone Joint Surg Br. 1989
389 Mar;71(2):317-9. Epub 1989/03/01.
- 390 39. Genet F, Marmorat JL, Lautridou C, Schnitzler A, Mailhan L, Denormandie P. Impact of
391 late surgical intervention on heterotopic ossification of the hip after traumatic neurological
392 injury. J Bone Joint Surg Br. 2009 Nov;91(11):1493-8. Epub 2009/11/03.
- 393 40. Genet F, Ruet A, Almangour W, Gatin L, Denormandie P, Schnitzler A. Beliefs relating
394 to recurrence of heterotopic ossification following excision in patients with spinal cord injury: a
395 review. Spinal cord. 2015 May;53(5):340-4.

- 396 41. Willie B, Bloebaum R, Bireley W, Bachus K, Hofmann A. Determining relevance of a
397 weight-bearing ovine model for bone ingrowth assessment. *J Biomed Mater Res Part A*. 2004
398 June;69A(3):567-76.
- 399 42. Bloebaum RD, Rhodes DM, Rubman MH, Hofmann AA. Bilateral tibial components of
400 different cementless designs and materials: Microradiographic, backscattered imaging, and
401 histologic analysis. *Clin Orthop Relat Res*. 1991 Jul;268:179-87.
- 402 43. Bloebaum RD, Rubman MH, Hofmann AA. Bone ingrowth into porous-coated tibial
403 components implanted with autograft bone chips: Analysis of ten consecutively retrieved
404 implants. *J Arthroplasty*. 1992;7(4):483-93.
- 405 44. Inam M IM, Satar A, Arif M, Shabir M. Myositis Ossificans of Hand. *Gomal Journal of*
406 *Medical Sciences J*. 2010;8(1):90-2.
- 407 45. Argyropoulou MI, Kostandi E, Kosta P, Zikou AK, Kastani D, Galiatsou E, Kitsakos A,
408 Nakos G. Heterotopic ossification of the knee joint in intensive care unit patients: early diagnosis
409 with magnetic resonance imaging. *Critical care*. 2006;10(5):R152.
- 410 46. Nagi ON DM, Bath HS. Heterotopic ossification after total hip arthroplasty: A review of
411 etiopathogenesis, risk factors and treatment modalities. *Indian J Ortho*. 2002;36(4):225-33.
- 412 47. Bloebaum RD, Willie BM, Mitchell BS, Hofmann AA. Relationship between bone
413 ingrowth, mineral apposition rate, and osteoblast activity. *Journal of biomedical materials*
414 *research Part A*. 2007 May;81(2):505-14.
- 415 48. Wang Y, Wan C, Deng L, Liu X, Cao X, Gilbert SR, Bouzsein M, Faugere M, Guldberg
416 R, Gerstenfeld L, Haase V, Johnson R, Schipani E, Clemens T. The hypoxia-inducible factor
417 alpha pathway couples angiogenesis to osteogenesis during skeletal development. *J Clin Invest*.
418 2007 Jun;117(6):1616-26. Epub 2007/06/06.

FIGURE LEGENDS

Figure 1: Photographs of the amount of bone resected from Patient #28's residual limb. This service member was a male, 32 years of age at injury and experienced HO in above knee following an IED blast and limb loss.

Figure 2: SEM BSE micrographs of Subject 1. Grey=Bone and Black=Pore Space and Soft Tissue. (A) BSE micrograph showing newly formed bone (arrow). (B) BSE micrograph displaying osteon formation (arrow) that is common with cortical bone. (C) BSE micrograph showing bone resorption (arrow) on a trabecular type structure of bone. The images suggest that bone fragments were displaced from the blast.

Figure 3: SEM BSE micrographs of Subject 4. Grey=Bone and Black=Pore Space and Soft Tissue. (A) BSE micrograph showing bone resorption (arrow) at hypermineralized region of bone, likely from endochondral bone formation. (B) Low power view presenting the structure of the HO bone. (C) High power view of image B (red box) exhibiting osteon formation (arrows) that is typically found in cortical bone. Note the presence of bone fragments from the blast injury. The bright white regions in all specimens in this series suggest endochondral bone formation similar to that seen in fracture healing.

Figure 4: SEM BSE micrographs from Subject 7. Grey=Bone and Black=Pore Space and Soft Tissue. (A) BSE micrograph showing mature host cortical bone with new bone growth (darker grey areas). This micrograph shows a likely fragment of cortical bone that had been dislodged by

the blast injury and/or surgical procedure. (B) BSE micrograph showing an area with hypermineralized bone (arrows). (C) BSE micrograph displaying a bone chip (arrow) being incorporated by new bone growth.

Figure 5: SEM BSE micrographs from Subject 8. Grey=Bone and Black=Pore Space and Soft Tissue. (A) BSE micrograph showing mature host bone with new bone growth (darker grey areas). This micrograph shows secondary osteonal remodeling in the cortical bone fragment from the HO tissue. Cancellous bone structure with endochondral type (bright white) bone. It is interesting to see the cement lines in the cortical bone fragment. (B) BSE microscope showing bone resorption (arrow). (C) BSE micrograph showing trabecular type bone structure.

Figure 6: SEM BSE micrographs of Subject 2. (A) BSE micrograph showing bone chips (arrows) being incorporated by new bone growth. (B) BSE micrograph showing a mature trabecular structure. (C) High power view of image B (red box) showing mature bone.

Figure 7: The result of the MAR analysis for Patient 1 demonstrated that the HO bone was remodeling at $1.8 \pm 0.6 \mu\text{m}$ per day.

Figure 8: Histological analysis used to calculate the %OBA, %OCA and %RB. Note that a histology sample was prepared with Sanderson Rapid Bone Stain and then was captured (A). In this image, pink=bone, blue=tissue/cells and white=pore space. The image was next traced using a

464 software program to determine active and quiescent areas of remodeling (B) and then color-
465 coded for easy recognition (C).

466

467 **Figure 9:** MAR values calculated in this study. Note, that all values exceeded the peer-reviewed
468 literature values for of 1.0 $\mu\text{m}/\text{day}$.

469

470 **Figure 10:** Comparison between the Actual MAR's calculated and the ones predicted using the
471 linear regression developed in this study. Note there is a 2.4% an average error.

Figure 1

[Click here to download Figure: Figure1.jpg](#)

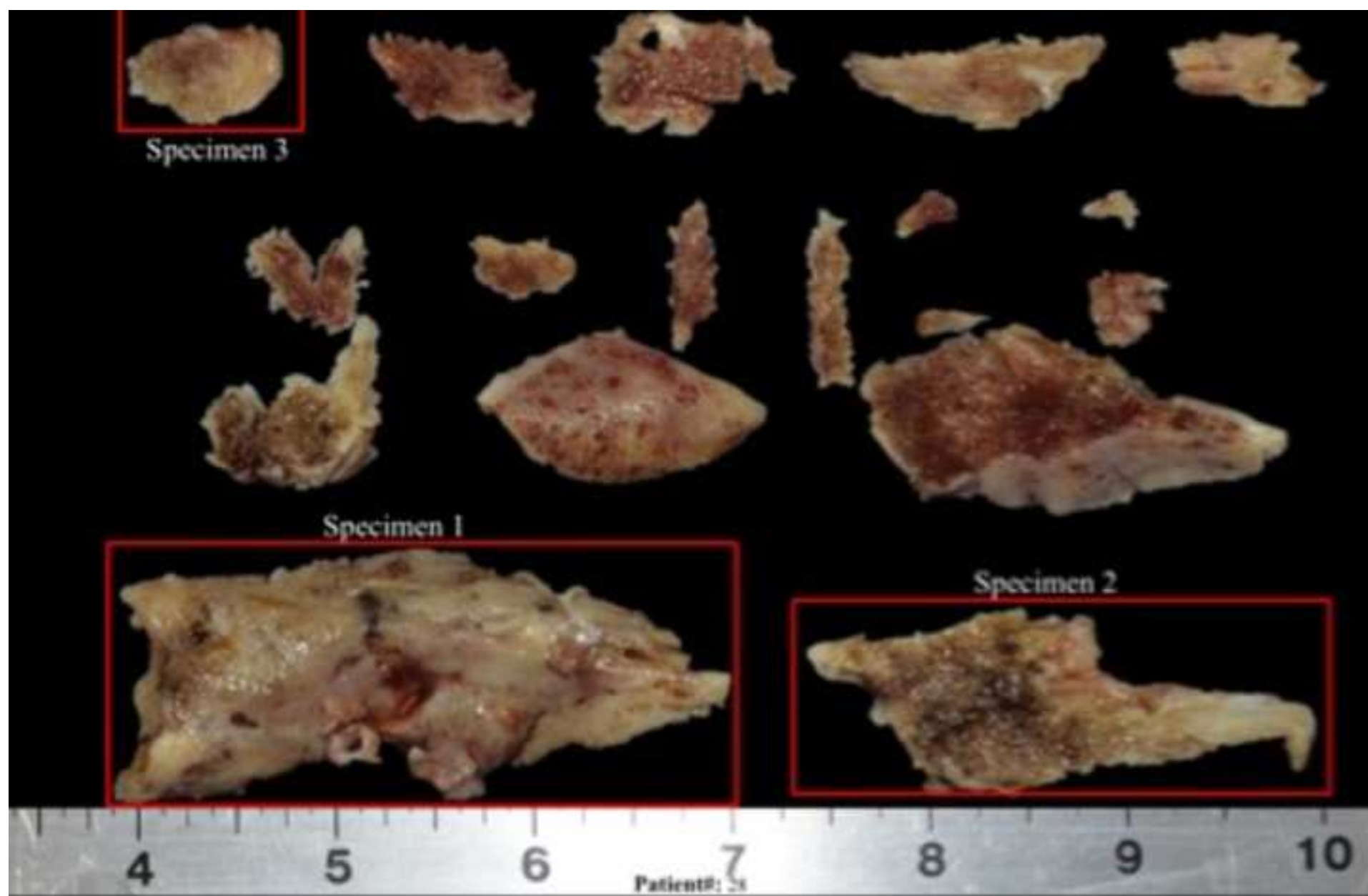

Figure 2
[Click here to download Figure: Figure2.jpg](#)



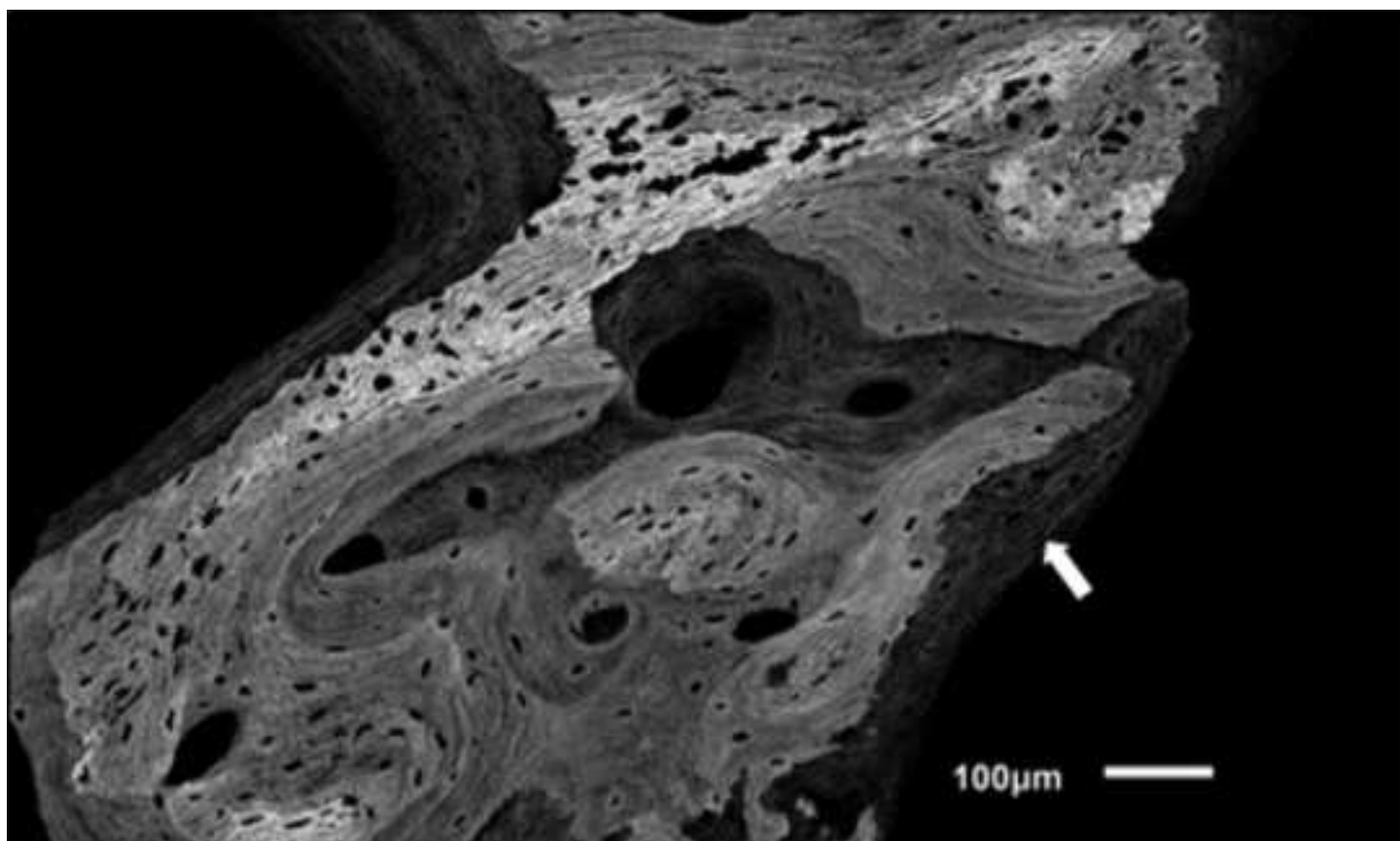

A

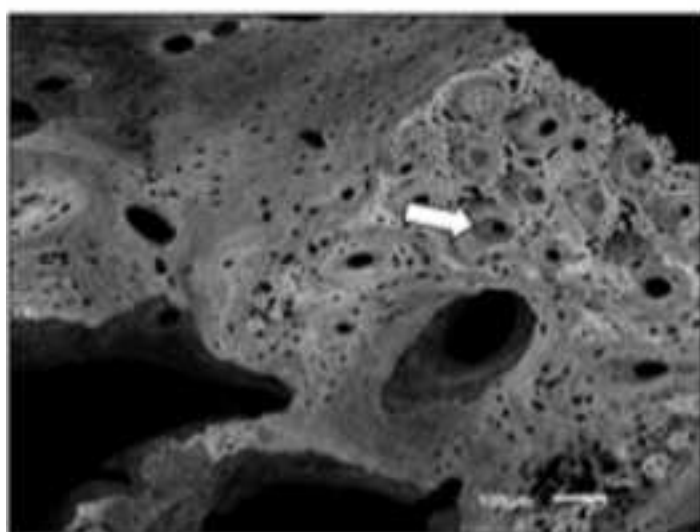

B

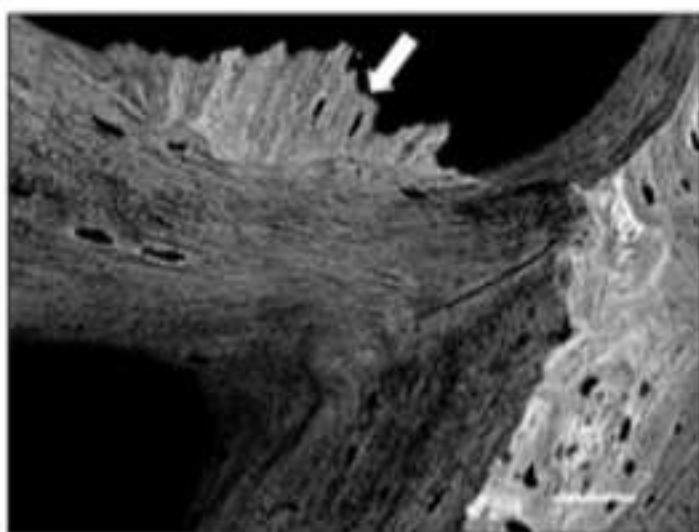

C

Figure 3
[Click here to download Figure: Figure3.jpg](#)



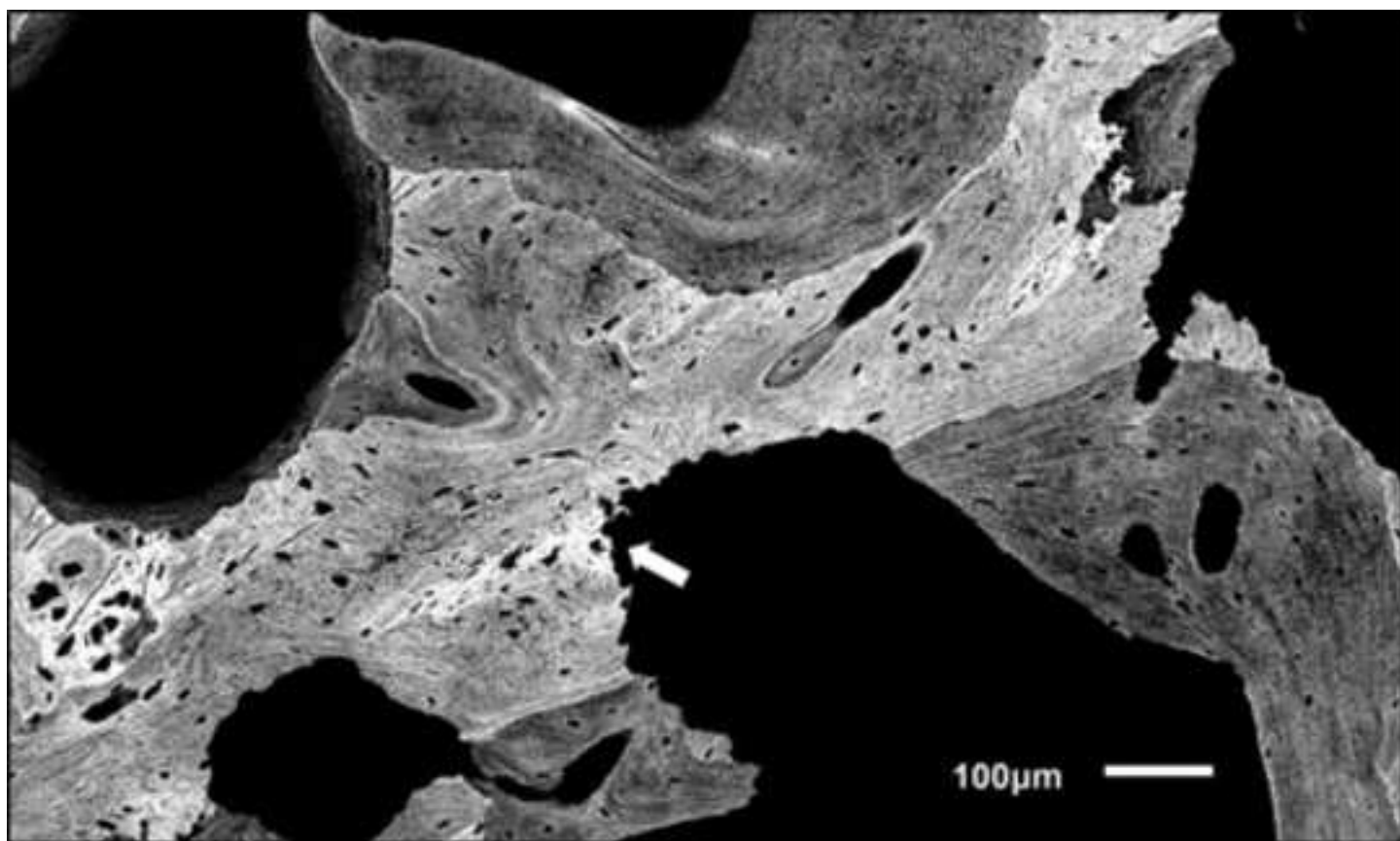

A

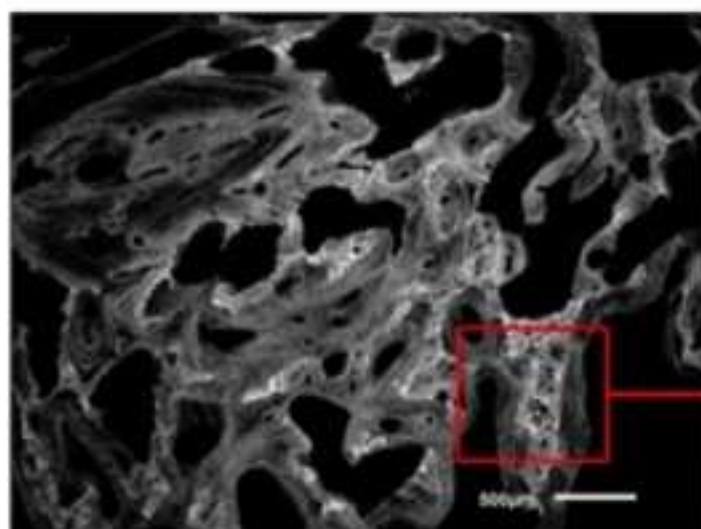

B

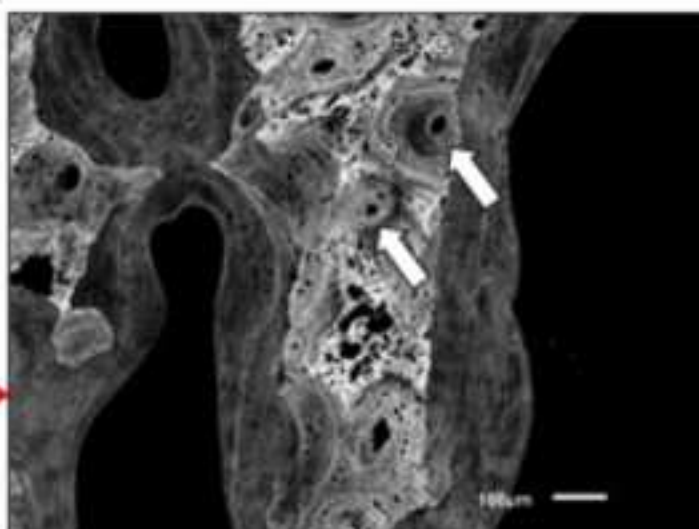

C

Figure 4
[Click here to download Figure: Figure4.jpg](#)



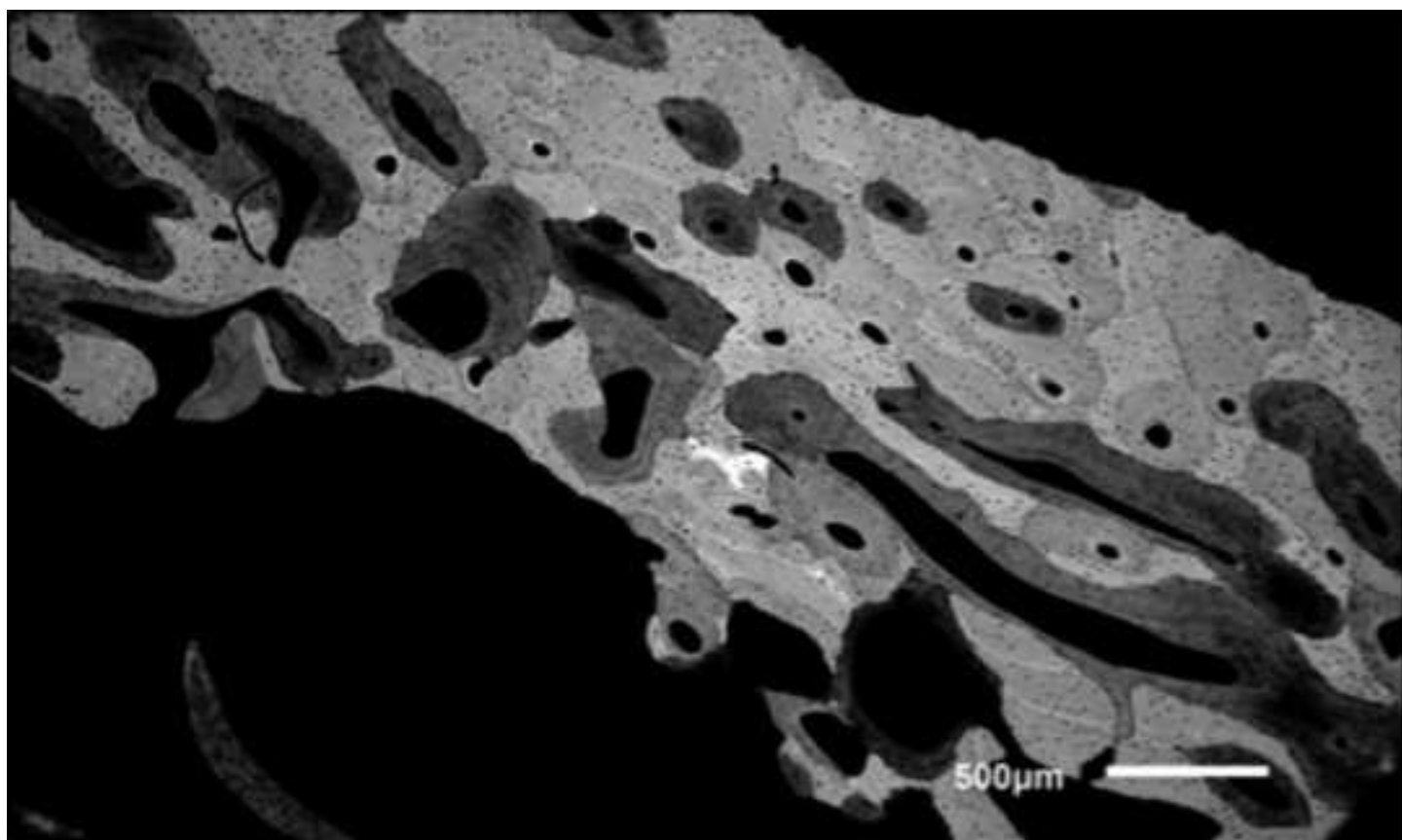

A

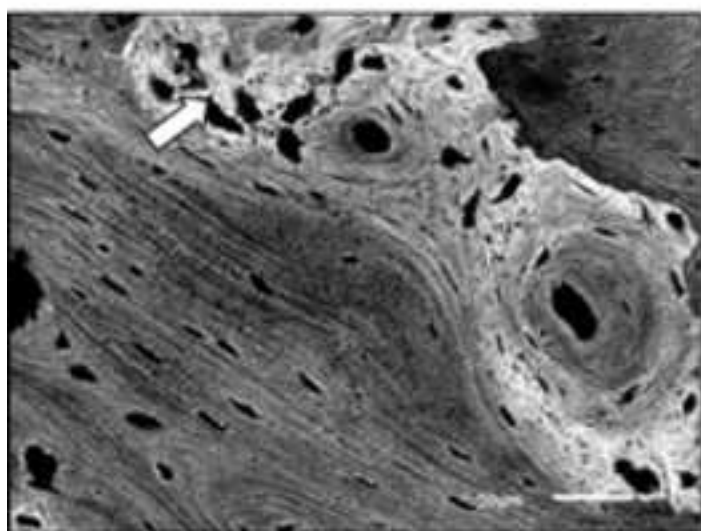

B

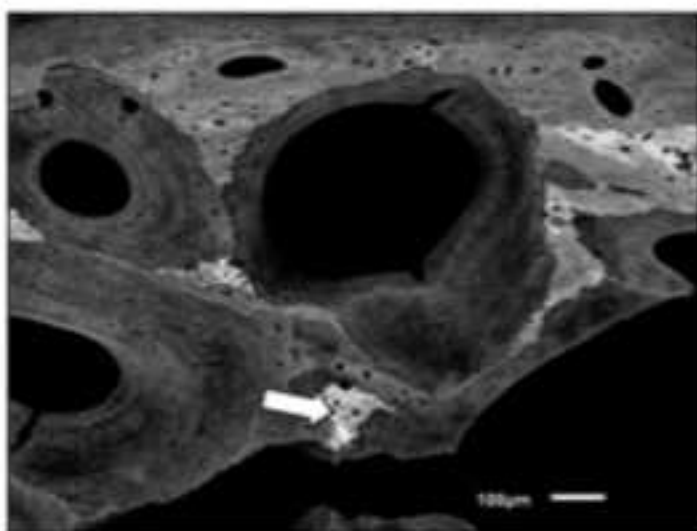

C

Figure 5
[Click here to download Figure: Figure5.jpg](#)



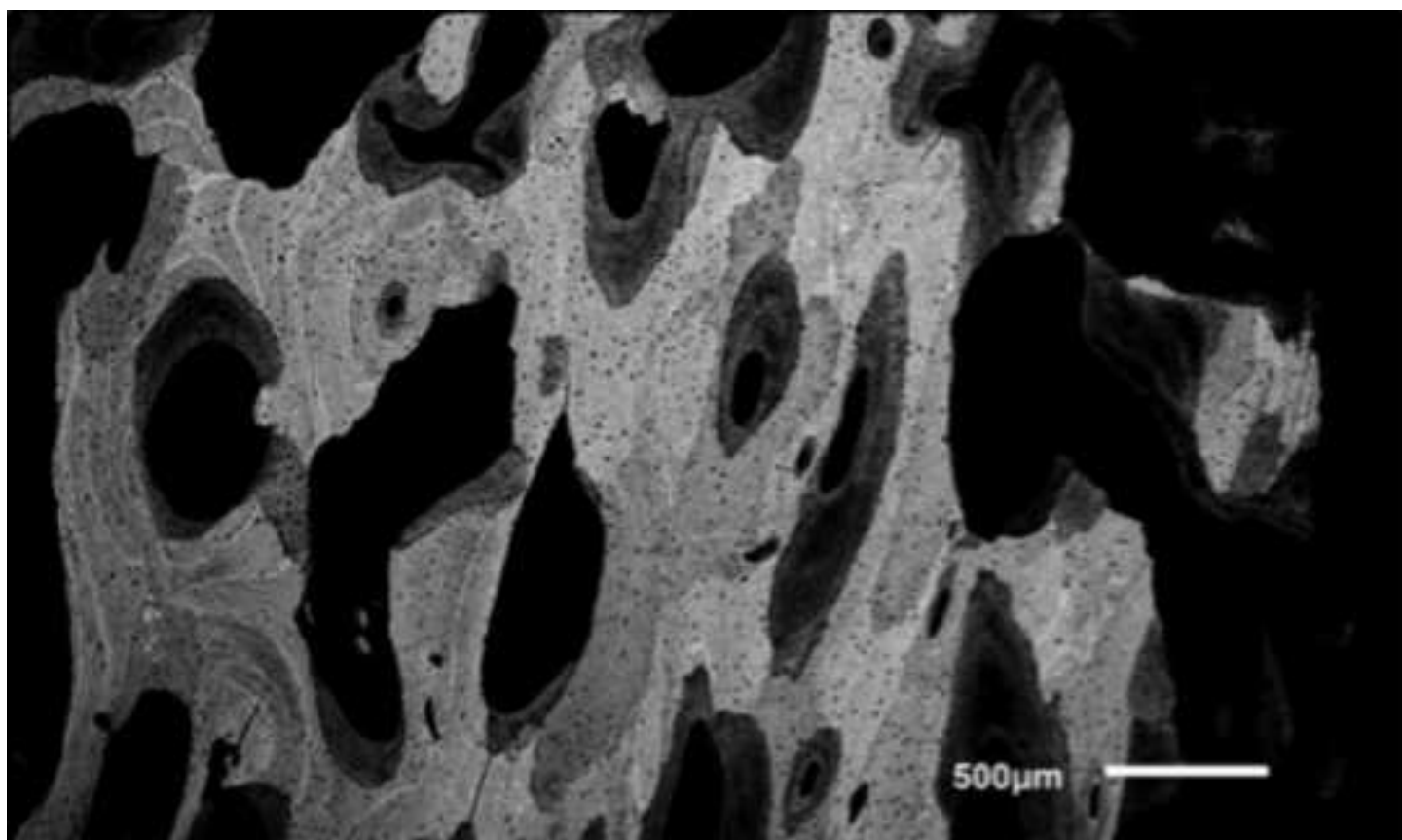

A

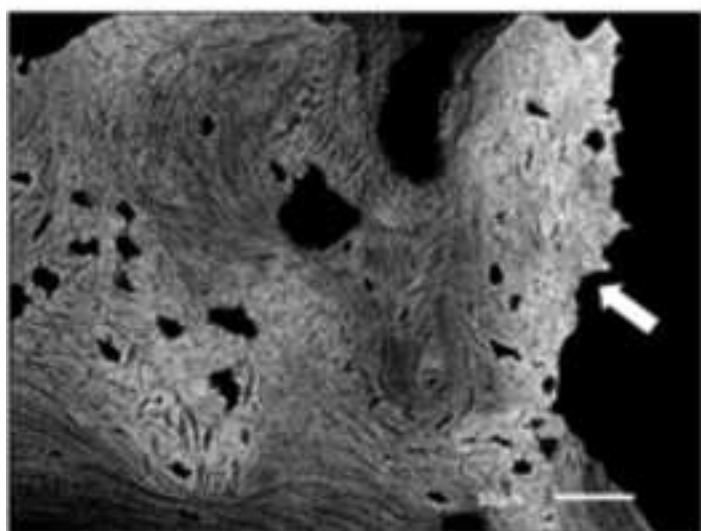

B

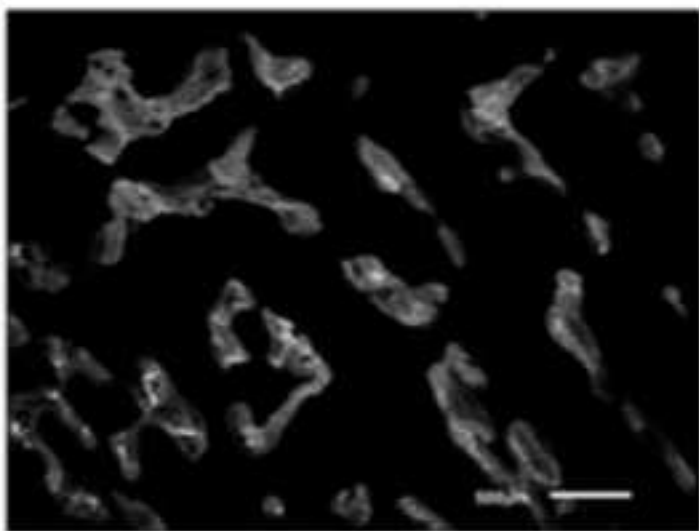

C

Figure 6
[Click here to download Figure: Figure6.jpg](#)



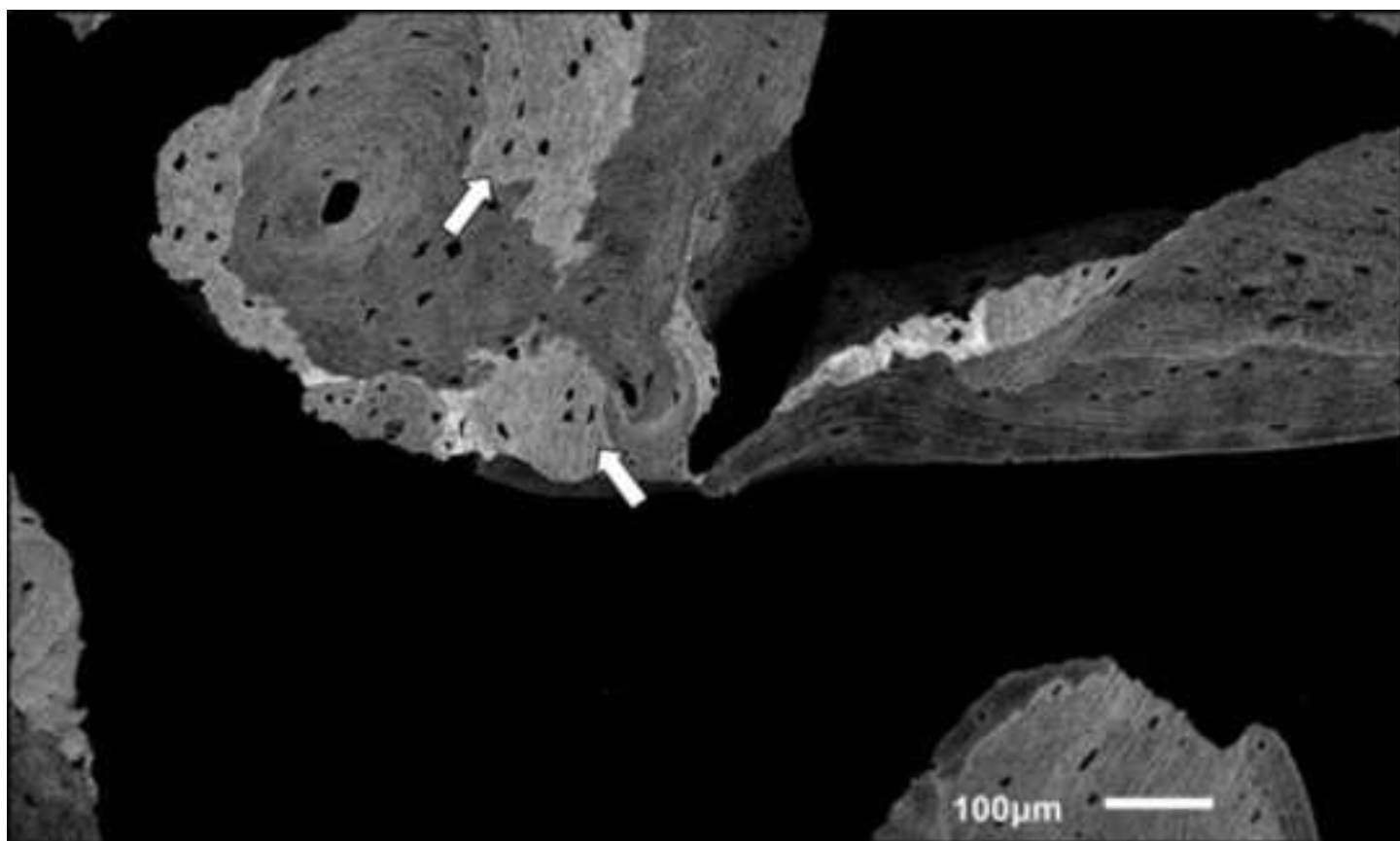

A



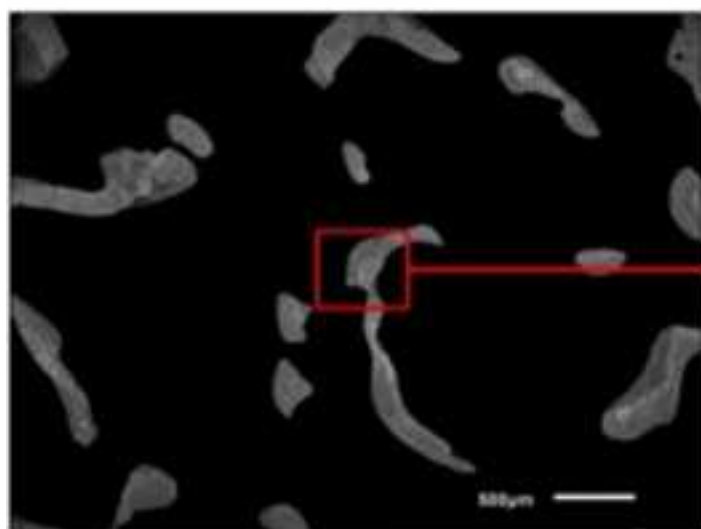

B



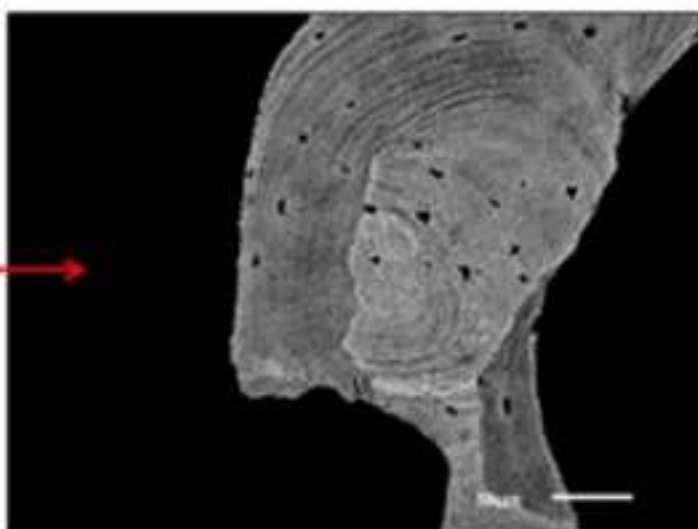

C

Figure 7
[Click here to download Figure: Figure7.jpg](#)

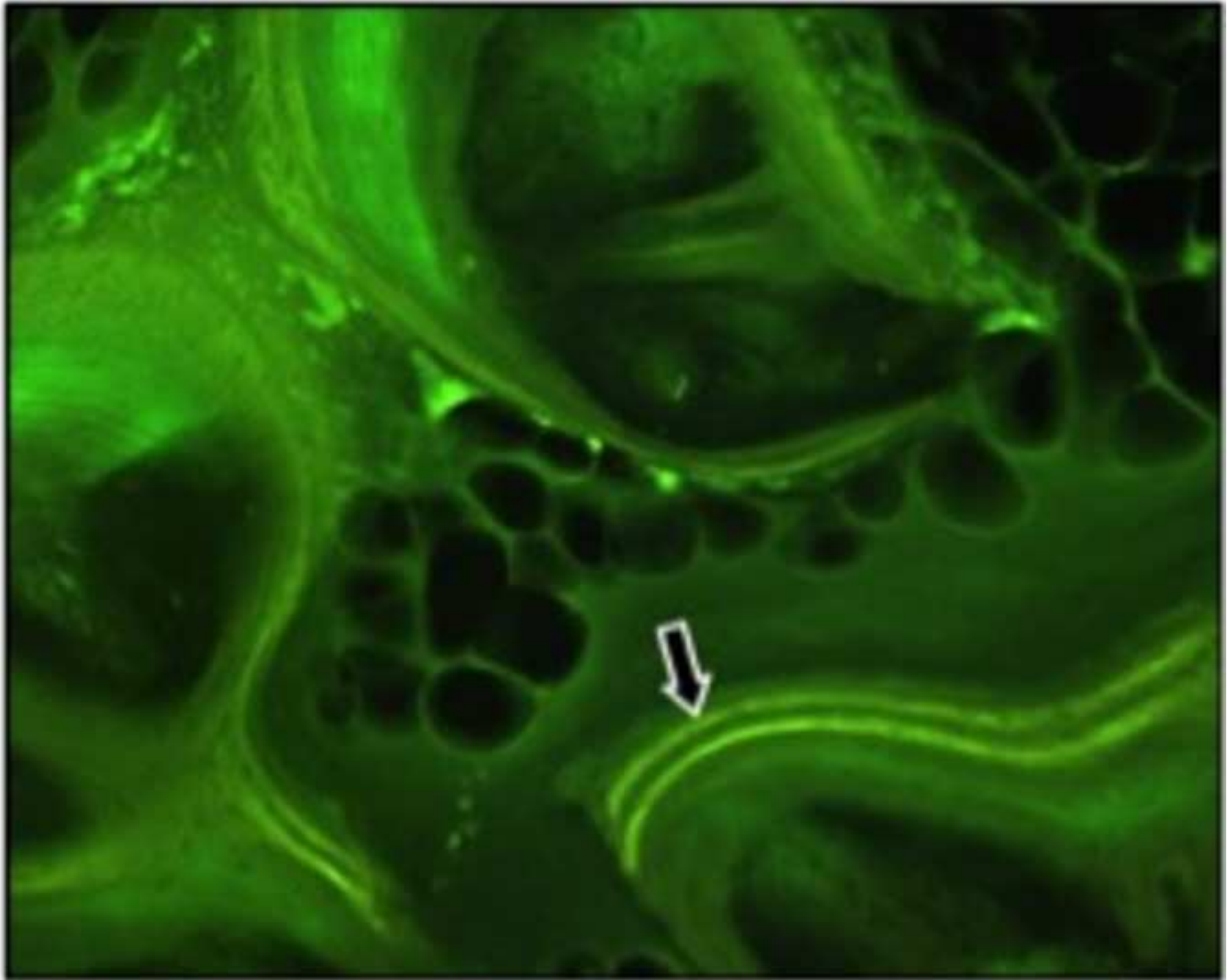

Figure 8

[Click here to download Figure: Figure8.jpg](#)

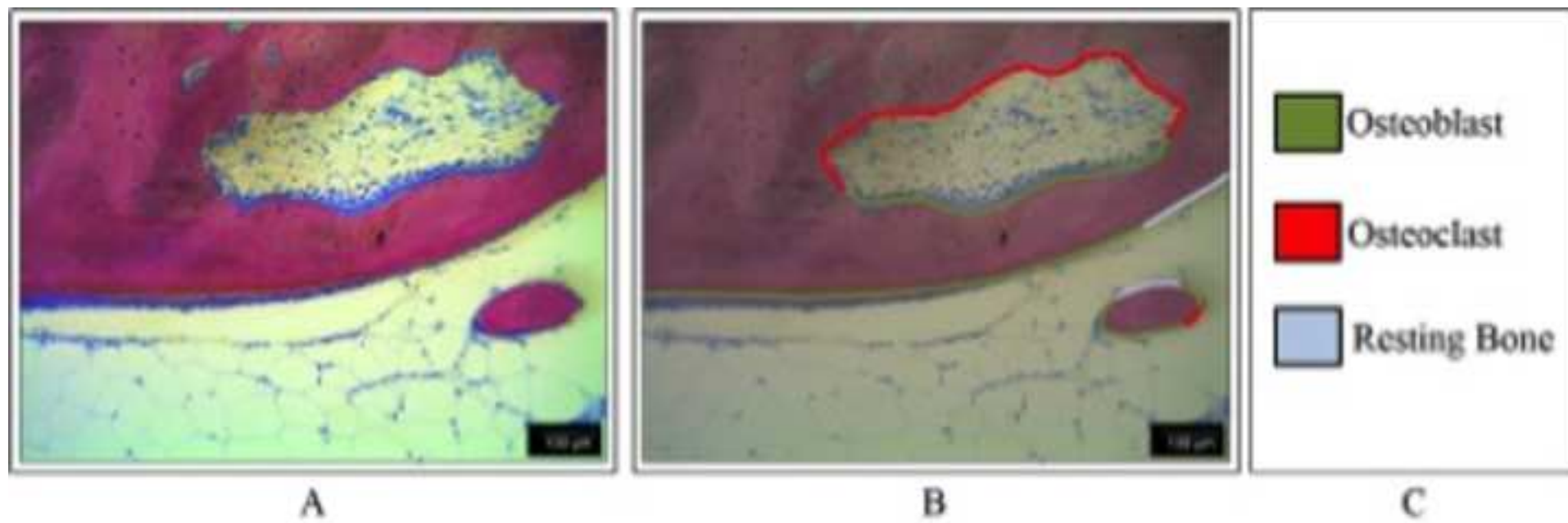

Figure 9
[Click here to download Figure: Figure9.jpg](#)

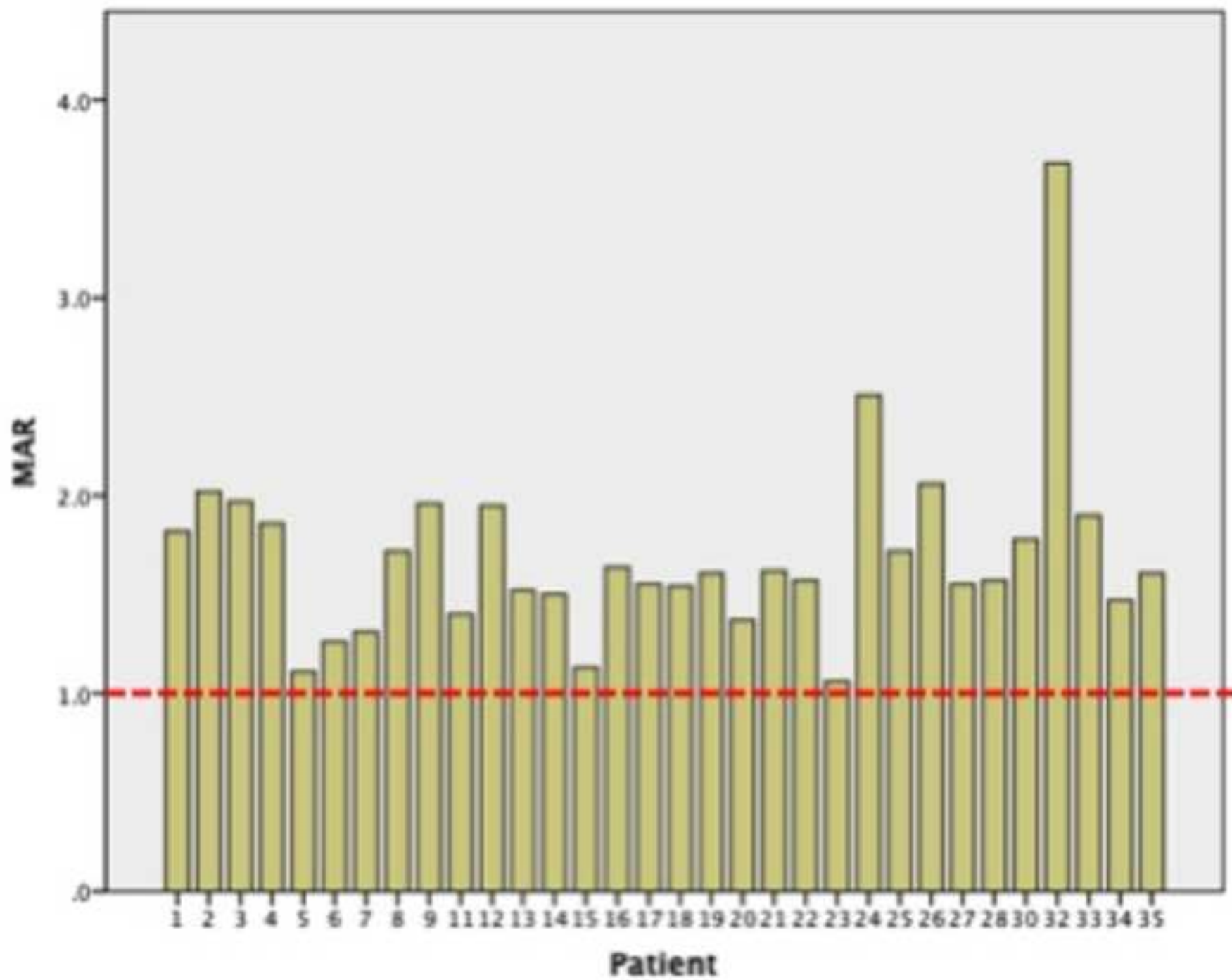

Figure 10
[Click here to download Figure: Figure10.jpg](#)



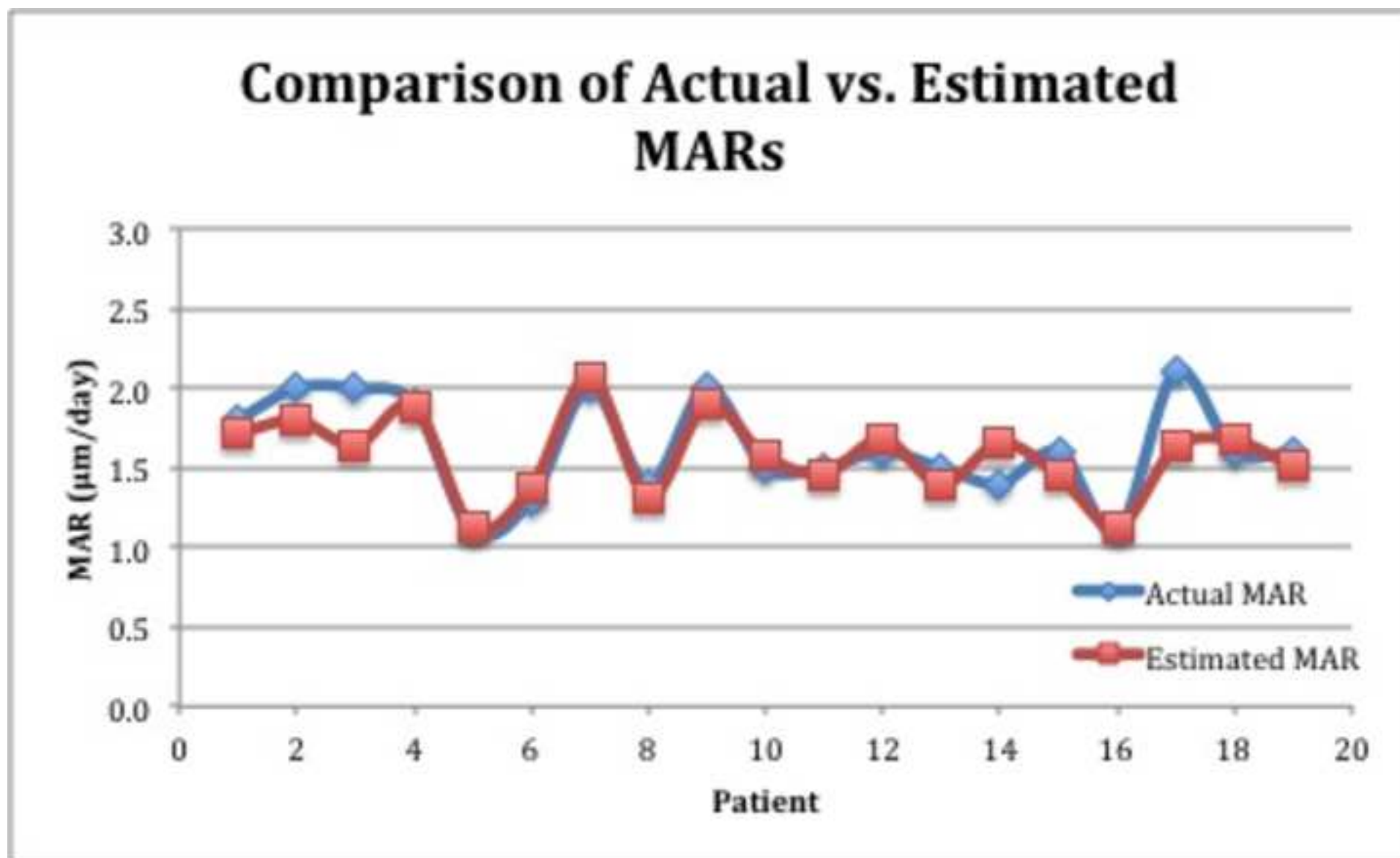

JBJS, Inc. of Bone & Joint Surgery
JBJS, Inc. of Bone and Joint Surgery,
Inc.
20 Pickering Street, Needham, MA 02492-3157,
USA

JBJS

**The Journal of
Bone & Joint Surgery**

Author Agreement for U.S. Government Employees

In consideration of the review and/or editing by The Journal of Bone and Joint Surgery, Inc. ("JBJS, Inc.") of the material submitted for publication in *The Journal of Bone & Joint Surgery* entitled

A Link Between Clinical Predictors of Heterotopic Ossification and Histological Analysis for Improved Surgical Planning in Combat Injured Service Members

(the "Work") by the undersigned one or more person(s) (the "Author(s)"), the Author(s) hereby agree as follows:

1. Each of the Author(s) hereby grants permission to JBJS, Inc. to use such Author's name and likeness in connection with any past, present or future promotional activity by JBJS, Inc., including, but not limited to, promotions for upcoming issues or publications, circulation solicitations, advertising or other publications in connection with JBJS, Inc.

AUTHORS: PLEASE READ CAREFULLY - DO NOT BE GUILTY OF FRAUD OR DUPLICATE SUBMISSION OR PUBLICATION - CALL THE EDITORIAL OFFICE BEFORE SIGNING IF YOU HAVE ANY QUESTIONS!! NOTE: IF YOU PROVIDE JBJS, INC. WITH VIDEOS ASSOCIATED WITH THE WORK, YOU MUST ALSO COMPLETE AND SIGN JBJS INC.'S VIDEO LICENSE AGREEMENT, WHICH WILL SUPPLEMENT AND BECOME A PART OF THIS AGREEMENT.

2. Each of the Author(s) hereby warrants, represents and covenants that (i) each of the Author(s) has read and approved the final manuscript or version of the Work; (ii) the Work is original; (iii) the Work has not been previously published and is not under consideration for publication by any person or entity, including electronic publishers, other than JBJS, Inc.; (iv) this work was prepared by an officer or employee of the United States Government as part of that person's official duties; (v) the Work is not libelous, and the publication of the Work will not infringe upon or misappropriate any copyright, right to privacy, trade secret, proprietary or any other right of any person or other entity; and (vi) any and all necessary approvals, consents, waivers or permissions from third parties in connection with the Work and its publication have been obtained, and that the Author(s) will deliver copies of the same to JBJS, Inc. upon its request. Upon the request of the Editor-in-Chief of JBJS, Inc., the author(s) will provide to JBJS, Inc., in a timely fashion, any or all of the data, facts and information included in or forming the basis for the Work (the "Data"); JBJS, Inc. shall have the right to use (and to permit others to use) the Data in reviewing and/or editing the Work and for any other purpose other than the creation or publication of any other work based exclusively on the Data.

3. Each of the Author(s) hereby releases and shall indemnify and hold harmless JBJS, Inc. and its successors, assigns, licensees, officers, directors, employees, and their respective heirs and representatives from and against any and all liabilities, losses, damages and expenses arising out of any claims of any kind that may be asserted against any of them based in whole or in part on any breach of the Author(s)' representations or warranties herein or in the Work or anything contained in the Work, including but not limited to any claims for copyright infringement or violation of any rights of privacy or publicity.

4. Nothing in this Agreement shall constitute any promise by or obligation of *The Journal of Bone & Joint Surgery* or JBJS, Inc. to publish the Work, or any portions thereof, at any time in any publication of JBJS, Inc. In no event shall JBJS, Inc. have any obligation to return to any Author the manuscript or any other copy(ies) or embodiment(s) of the Work or the Data delivered to JBJS, Inc. by the Author(s) or made by JBJS, Inc..

5. This Copyright Transfer and Author Agreement shall be governed by Massachusetts law. In the unlikely event that the parties hereto are unable amicably to resolve any dispute arising under or in connection with this Agreement, such dispute shall be adjudicated in an appropriate state or federal court in Boston, Massachusetts.

Personal signatures only.
Stamped or electronically generated signatures are invalid.

AUTHOR'S SIGNATURE: 

Name (please print): Benjamin K. Potter, MD

DATE: 7/24/15

AUTHOR'S SIGNATURE: 

Name (please print): Paul F. Pasquini, MD

DATE: 30 July 2015

AUTHOR'S SIGNATURE: 

Name (please print): Roy D. Bloebaum

DATE: July 30, 2015

AUTHOR'S SIGNATURE: _____

Name (please print): _____

DATE: _____

AUTHOR'S SIGNATURE: _____

Name (please print): _____

DATE: _____

AUTHOR'S SIGNATURE: _____

Name (please print): _____

DATE: _____

Upload this signed, completed form to the online submission site or email a
scanned copy to editorial@fbjs.org.

The Journal of Bone & Joint Surgery
The Journal of Bone and Joint Surgery, Inc.
20 Pickering Street, Needham, MA 02492-3157,
USA

JBJS

**The Journal of
Bone & Joint Surgery**

Copyright Transfer and Author Agreement

In consideration of the review and/or editing by The Journal of Bone and Joint Surgery, Inc. ("JBJS, Inc.") of the material submitted for publication in *The Journal of Bone & Joint Surgery* entitled

A Link between Clinical Predictors of Heterotopic Ossification and
Histological Analysis for Improved Surgical Planning in Combat Injured Service members
(the "Work") by the undersigned one or more person(s) (the "Author(s)"), the Author(s) hereby agree as follows:

1. Each of the Author(s) hereby transfers, assigns and otherwise conveys to JBJS, Inc. all right, title and interest in the Work, including but not limited to any and all copyright(s) therein held by each undersigned Author, together with any rights of each such Author to secure renewals, reissues and extensions of such copyright that may be secured under the laws now or hereafter in force and effect in the United States or in any other country, and any and all rights to bring any court or other action to obtain damages, or injunctive or other relief, in connection with any past, present or future infringement of such copyright(s) or other claim in connection therewith.
2. Each of the Author(s) hereby also grants permission to JBJS, Inc. to use such Author's name and likeness in connection with any past, present or future promotional activity by JBJS, Inc., including, but not limited to, promotions for upcoming issues or publications, circulation solicitations, advertising or other publications in connection with JBJS, Inc.

AUTHORS: PLEASE READ CAREFULLY - DO NOT BE GUILTY OF FRAUD OR DUPLICATE SUBMISSION OR PUBLICATION – CALL THE EDITORIAL OFFICE BEFORE SIGNING IF YOU HAVE ANY QUESTIONS!! NOTE: IF YOU PROVIDE JBJS, INC. WITH VIDEOS ASSOCIATED WITH THE WORK, YOU MUST ALSO COMPLETE AND SIGN JBJS INC.'S VIDEO LICENSE AGREEMENT, WHICH WILL SUPPLEMENT AND BECOME A PART OF THIS AGREEMENT.

3. Each of the Author(s) hereby warrants, represents and covenants that (i) each of the Author(s) has read and approved the final manuscript or version of the Work; (ii) the Work is original; (iii) the Author(s) are the sole owners of all rights of any kind in the Work; (iv) the Work has not been previously published and is not under consideration for publication by any person or entity, including electronic publishers, other than *The Journal of Bone & Joint Surgery*, and that the Author(s) have not previously transferred, assigned or conveyed, or agreed to transfer, assign or convey, any rights in connection with the Work to any person or entity other than JBJS, Inc.; (v) the Work is not libelous, and the publication of the Work will not infringe upon or misappropriate any copyright, right to privacy, trade secret, proprietary or any other right of any person or other entity; and (vi) any and all necessary approvals, consents, waivers or permissions from third parties in connection with the Work and its publication have been obtained, and that the Author(s) will deliver copies of the same to JBJS, Inc. upon its request. Upon the request of the Editor-in-Chief of JBJS, Inc., the author(s) will provide to JBJS, Inc., in a timely fashion, any or all of the data, facts and information included in or forming the basis for the Work (the "Data"); JBJS, Inc. shall have the right to use (and to permit others to use) the Data in reviewing and/or editing the Work and for any other purpose other than the creation or publication of any other work based exclusively on the Data.
4. Effective 4/7/08, JBJS, Inc. is participating in the NIH PubMed Central Archive. Authors who publish NIH-funded papers in JBJS, Inc. should not deposit papers in the Archive themselves. JBJS, Inc. will deposit the final, published version in the PubMed Central Archive. Articles will be made generally available in PubMed Central 12 months after initial publication.

5. Each of the Author(s) hereby releases and shall indemnify and hold harmless JBJS, Inc. and its successors, assigns, licensees, officers, directors, employees, and their respective heirs and representatives from and against any and all liabilities, losses, damages and expenses arising out of any claims of any kind that may be asserted against any of them based in whole or in part on any breach of the Author(s)' representations or warranties herein or in the Work or anything contained in the Work, including but not limited to any claims for copyright infringement or violation of any rights of privacy or publicity.

6. Nothing in this Agreement shall constitute any promise by or obligation of *The Journal of Bone & Joint Surgery* or JBJS, Inc. to publish the Work, or any portions thereof, at any time in any publication of JBJS, Inc.. However, if at any time *The Journal of Bone & Joint Surgery* finally elects not to publish the Work, JBJS, Inc. shall reconvey to the Author(s), without any representation, warranty or recourse, all of JBJS, Inc.'s rights in the Work under Section 1 hereof at the time of such reconveyance and shall notify the Author(s) of such election and reconveyance; the provisions of section 3 hereof shall survive such reconveyance, and in no event shall *The Journal of Bone & Joint Surgery* or JBJS, Inc. have any obligation to return to any Author the manuscript or any other copy(ies) or embodiment(s) of the Work or the Data delivered to JBJS, Inc. by the Author(s) or made by JBJS, Inc.


7. This Copyright Transfer and Author Agreement shall be governed by Massachusetts law. In the unlikely event that the parties hereto are unable amicably to resolve any dispute arising under or in connection with this Agreement, such dispute shall be adjudicated in an appropriate state or federal court in Boston, Massachusetts.

**NOTE: Handwritten, DocuSigned, digitally verified Adobe, or similar signatures only. Digital signatures must display certification if printed.
No other form of electronic or stamped signature is acceptable.**

AUTHOR'S SIGNATURE: 
Name (please print): Brad Michael Isaacson DATE: 23 July 2014

AUTHOR'S SIGNATURE: 
Name (please print): Thomas M. Swanson DATE: 07/24/2015

AUTHOR'S SIGNATURE: 
Name (please print): Richard Tyler Eggerson DATE: 7/28/15

AUTHOR'S SIGNATURE: 
Name (please print): BROOKE KAWABUCHI DATE: 7/28/15

AUTHOR'S SIGNATURE: _____
Name (please print): _____ DATE: _____

AUTHOR'S SIGNATURE: _____
Name (please print): _____ DATE: _____

Upload this signed, completed form to the online submission site or email a scanned copy to editorial@jbjis.org.

Conflict of Interest (see above)

[Click here to download Conflict of Interest \(see above\): Bloebaum_HO1_COI.pdf](#)

Conflict of Interest (see above)

[Click here to download Conflict of Interest \(see above\): Pasquina_HO1_COI.pdf](#)

Conflict of Interest (see above)

[Click here to download Conflict of Interest \(see above\): Kawaguchi_HO1_COI.pdf](#)

Conflict of Interest (see above)

[Click here to download Conflict of Interest \(see above\): Epperson_HO1_COI.pdf](#)

Conflict of Interest (see above)

[Click here to download Conflict of Interest \(see above\): Swanson_HO1_COI.pdf](#)

Conflict of Interest (see above)

[Click here to download Conflict of Interest \(see above\): Potter_HO1_COI.pdf](#)

Conflict of Interest (see above)

[Click here to download Conflict of Interest \(see above\): Isaacson_HO1_COI.pdf](#)

**WALTER REED NATIONAL MILITARY MEDICAL CENTER
INSTITUTIONAL REVIEW BOARD**

8901 WISCONSIN AVENUE
BETHESDA MARYLAND 20889-5600

February 4, 2015

MEMORANDUM

FROM: WRNMMC IRB
TO: Paul Pasquina

SUBJECT: WRNMMC IRB REVIEW OF Revision- Continuing Review Report/Amendment

PROJECT TITLE: Establishing the Mineral Apposition Rate of Heterotopic Ossification for Prevention of Recurrence

REFERENCE #: 359978-28

ACTION: APPROVED

APPROVAL DATE: February 4, 2015

EXPIRATION DATE: February 19, 2016

REVIEW TYPE: Administrative Review

RISK LEVEL: More than Minimal Risk

1. The WRNMMC IRB reviewed your continuing review report and amendment at their meeting on January 22, 2015 and the modifications required by the IRB were approved on February 4, 2015. Your protocol continues to meet the requirements under 32 CFR 219.111 and 21 CFR 56.111. This study continues to meet the requirements under 21 CFR 312.2(b)(1). This approval is based on an appropriate risk/benefit ratio and a study design wherein the risks have been minimized. All future research must be conducted in accordance with this approved submission.

2. The following documents have been updated with this submission:

- Protocol- Version 13, December 23, 2014
- HIPAA Consent/Authorization - Version 8, February 3, 2015

3. The IRB approved, stamped consent/HIPAA authorization form enclosed is to be duplicated and used to enroll subjects. Keep the signed, original consent forms in your project file; give each subject a signed copy of the consent form. **Please note: The Georgian Consent Form will not be reissued at this time at the request of the investigator, as they are no longer working with the NATO patient exchange program.**

4. You are reminded to provide all amendments, deviations, related serious adverse events, unanticipated problems involving risks to subjects or others, and any other pertinent information regarding this research protocol through IRBNet for reporting to the IRB.

5. You are reminded that all presentations and publications related to this work must be cleared through the publications clearance process.

6. If you have any questions, the POC is Debarati Dasgupta at 301 400-0692 or debarati.dasgupta2.civ@mail.mil. Please include your project title and reference number in all correspondence with this committee.

This document has been electronically signed in accordance with all applicable regulations, and a copy is retained within our records.

Manuscript Number: BONE-D-15-00852

Title: Determining the Mineral Apposition Rate of Heterotopic Ossification in Military Patients After Total Joint Replacement: A Case Series

Article Type: Case Report

Keywords: heterotopic ossification; ectopic bone; veterans; total joint replacement; mineral apposition rate

Corresponding Author: Dr. Brad Isaacson, PhD, MBA, MSF

Corresponding Author's Institution:

First Author: Brad Isaacson, PhD, MBA, MSF

Order of Authors: Brad Isaacson, PhD, MBA, MSF; Kyle Potter; Roy Bloebaum; Richard Epperson; Brooke Kawaguchi ; Thomas Swanson; Paul Pasquina

Abstract: Background: Heterotopic ossification (HO) is frequently reported following total joint replacement (TJR) surgery and symptomatic cases may limit range of motion, cause pain and require surgical excision. Deciding an appropriate time to remove HO is subjective and closing the gap between clinical predictors and histological analysis may minimize the likelihood for recurrence. Methods: A case series was performed with military healthcare system (MHS) patients undergoing TJR who required removal of periarticular ectopic bone. Patients were prescribed tetracycline to assess the mineral apposition rate (MAR, i.e. bone growth rate) of HO and surgical specimens were analyzed using scanning electron microscopy (SEM) and light microscopy. Results: Two males and one female qualified for the study and were 69.0±7.8 inches, 237.7±28.3 pounds and 61±7 years of age at the time of HO excision. Ectopic bone occurred in two cases following total knee arthroplasty and one total hip arthroplasty. Data indicated that MAR levels were 1.7 times higher than previously reported non-pathological human bone at the time the HO was excised (1.7±0.7 µm/day, range: 1.3-2.6 µm/day). SEM and light microscopic images showed that HO to be in a quiescent state and consisted of only cancellous bone. Discussion: HO bone architecture observed from veterans undergoing TJR was vastly different than the previously characterized specimens investigated by our team from wounded warriors. This variation may be attributed to differences in the induction mechanism (controlled operative procedure vs. blast injury) and patient age differences. Conclusion: HO is a metabolically active tissue that may reduce quality of life. Further characterization is needed to optimize symptomatic HO excision timing and further understand the etiology of this pathological bone disorder.

Suggested Reviewers: Dustin Williams
dustin.williams@hsc.utah.edu
Dr. Williams has 8 years of bone biology experience.

Jonathan Forsberg

jonathan.a.forsberg.mil@mail.mil

Dr. Forsberg is one of the world's foremost experts on HO growth/development.

Jason Wilken

jason.m.wilken.civ@mail.mil

Dr. Wilken is the Director of the Center for the Intrepid and is very aware of military HO.

Opposed Reviewers:

3 September 2015

Dear Dr. Khosla:

Enclosed is our manuscript entitled, "Determining the Mineral Apposition Rate of Heterotopic Ossification in Military Patients After Total Joint Replacement: A Case Series" that we submit for publication in BONE. Heterotopic ossification (HO) is frequently reported following total joint replacement (TJR) surgery and symptomatic cases may limit range of motion, cause pain and require surgical excision. Deciding an appropriate time to remove HO is subjective and closing the gap between clinical predictors and histological analysis may minimize the likelihood for recurrence. Therefore, a case series was performed with military healthcare system (MHS) patients undergoing TJR who required removal of peri-articular ectopic bone. Patients were prescribed tetracycline to assess the mineral apposition rate (MAR, i.e. bone growth rate) of HO and surgical specimens were analyzed using scanning electron microscopy (SEM) and light microscopy. Data from this study demonstrated HO bone architecture observed from veterans undergoing TJR was vastly different than the previously characterized specimens investigated by our team from wounded warriors. This may be attributed to differences in the induction mechanism (controlled operative procedure vs. blast injury) and patient age differences.

All listed co-authors are free from any conflicting interests and each has contributed significantly to this document. This manuscript has not been published previously nor is it being considered for publication elsewhere.

We look forward to your review of our manuscript and thank you for your time.

Best wishes,

A handwritten signature in black ink, appearing to read 'Brad Isaacson', with a stylized, flowing script.

Brad M. Isaacson, PhD, MBA, MSF
Lead Scientist / Program Manager
Henry M. Jackson Foundation
The Center for Rehabilitation Sciences Research
Cell: 610-772-7252
Email: brad.isaacson.ctr@usuhs.edu

Determining the Mineral Apposition Rate of Heterotopic Ossification in Military Patients After Total Joint Replacement: A Case Series

Isaacson BM¹⁻³, Potter BK⁴⁻⁵, Bloebaum RD⁶⁻⁷, Epperson RT⁶, Kawaguchi BS⁶, Swanson TM¹⁻⁴, Pasquina PF²⁻³

Affiliation:¹The Henry M. Jackson Foundation for the Advancement of Military Medicine; ²The Center for Rehabilitation Sciences Research, Uniformed Services University of Health Sciences (USUHS); ³Department of Rehabilitation, Walter Reed National Military Medical Center (WRNMMC); ⁴Department of Orthopaedics, WRNMMC; ⁵Department of Surgery, USUHS; ⁶Bone and Joint Research Laboratory (BJRL), Department of Veterans Affairs; ⁷University of Utah, Departments of Bioengineering and Biology

Grant & Financial Support: **Grant & Financial Support:** This material is based upon work supported by the Department of the US Army under Award Numbers W81XWH-12-2-0017 to the Henry M. Jackson Foundation for the Advancement of Military Medicine, Inc. and the Center for Rehabilitation Science Research, Department of Physical Medicine & Rehabilitation, Uniformed Services University (HU0001-11-1-0004 and HU0001-15-2-0003) and a private donation from the Wounded Warrior Amputee Softball Team.

Disclosures: N/A

Disclaimer: The opinions or assertions contained herein are the private views of the authors and are not to be construed as official or as reflecting the views of the Department of the Army, the Department of Defense, or the United States government.

Corresponding Author Information:
Brad M. Isaacson, PhD, MBA, MSF
2218 Lakeline Circle, Salt Lake City UT 84109

1
2
3
4
5
6
7
8
9
10
11
12
13
14
15
16
17
18
19
20
21
22
23
24
25
26
27
28
29
30
31
32
33
34
35
36
37
38
39
40
41
42
43
44
45
46
47
48
49
50
51
52
53
54
55
56
57
58
59
60
61
62
63
64
65

Phone: 610-772-7252

Email: bmisaacson@gmail.com

ABSTRACT

Background: Heterotopic ossification (HO) is frequently reported following total joint replacement (TJR) surgery and symptomatic cases may limit range of motion, cause pain and require surgical excision. Deciding an appropriate time to remove HO is subjective and closing the gap between clinical predictors and histological analysis may minimize the likelihood for recurrence. **Methods:** A case series was performed with military healthcare system (MHS) patients undergoing TJR who required removal of periarticular ectopic bone. Patients were prescribed tetracycline to assess the mineral apposition rate (MAR, i.e. bone growth rate) of HO and surgical specimens were analyzed using scanning electron microscopy (SEM) and light microscopy. **Results:** Two males and one female qualified for the study and were 69.0 ± 7.8 inches, 237.7 ± 28.3 pounds and 61 ± 7 years of age at the time of HO excision. Ectopic bone occurred in two cases following total knee arthroplasty and one total hip arthroplasty. Data indicated that MAR levels were 1.7 times higher than previously reported non-pathological human bone at the time the HO was excised (1.7 ± 0.7 $\mu\text{m/day}$, range: 1.3-2.6 $\mu\text{m/day}$). SEM and light microscopic images showed that HO to be in a quiescent state and consisted of only cancellous bone. **Discussion:** HO bone architecture observed from veterans undergoing TJR was vastly different than the previously characterized specimens investigated by our team from wounded warriors. This variation may be attributed to differences in the induction mechanism (controlled operative procedure vs. blast injury) and patient age differences. **Conclusion:** HO is a metabolically active tissue that may reduce quality of life. Further characterization is needed to optimize symptomatic HO excision timing and further understand the etiology of this pathological bone disorder.

Keywords: heterotopic ossification; ectopic bone; veterans; total joint replacement;
mineral apposition rate

INTRODUCTION

Heterotopic ossification (HO) is classified as abnormal osseous tissue that occurs in the musculature and periarticular regions.¹⁻⁵ These masses result from genetic abnormalities, neurologic injury, and/or musculoskeletal trauma and surgery.⁶ In the case of post-operative HO, ectopic bone has been commonly reported following total joint replacement (TJR),⁷⁻¹² with post-operative rates varying between 2-90%,^{6,13-16} and severe cases occurring 3-55% of the time.⁶ This wide range of HO incidence has been associated with patient demographics, surgical technique and the use of prophylactic treatments (radiation and non-steroidal anti-inflammatory drugs (NSAIDs)).⁶ Ectopic bone may cause limited range of motion and/or pain,^{6,15,16} and is clinically/radiographically detectable between 1 to 12 weeks post-operatively.^{17,18} HO remains a challenging comorbidity and 3-7% of THA patients develop grade III/IV symptomatic HO²⁰ (as scored by the Brooker scale)¹⁹ and require excision of their ectopic bone.

Most concerning is that the frequency of TJR-related HO is expected to rise in the coming years due to increased life expectancy,²¹ availability of advanced medical care globally, and a demand for a high quality of life. As noted by the 2010 Center for Disease Control and Prevention inpatient surgery census, 719,000 total knee replacement (TKA) and 332,000 total hip arthroplasty (THA) procedures occur annually in the United States.²³ Based on HO incidence data noted above, tens of thousands of patients with symptomatic HO may require excision and advanced clinical management.

1
2
3
4 Although HO was first reported by El Zahrawi (Albucasis) in 1000 C.E.,²⁴ very little is
5
6 known about the etiology of this pathological process. HO has been reported as a hybrid
7
8 of cortical, cancellous and woven bone, with varying degrees of mineralization and
9
10 vascularity.^{1,25} However, only one previous study by our team has quantified the mineral
11
12 apposition rate (MAR; i.e. bone growth rate) of ectopic bone. In a study conducted by
13
14 Isaacson et al., ectopic bone grew approximately 1.7x faster than the known standard for
15
16 non-pathological tissue in combat-injured services members who experience blast-related
17
18 trauma.²⁵ To date, no study has investigated the MAR of ectopic bone that resulted from
19
20 TJR procedures. Likewise, only two studies, both from our group, have characterized HO
21
22 bone architecture using scanning electron microscopy (SEM) and backscattered electron
23
24 imaging (BSE).^{1,25} There is reason to believe that ectopic bone morphology and growth
25
26 rates may differ between patient populations given the differences in the induction
27
28 mechanism and age of the patients, as not all HO processes are physiologically or
29
30 histopathologically identical.^{12,26,27}

31
32
33
34
35
36
37
38
39
40
41 Furthermore, when symptomatic HO occurs following TJR, determining a period to
42
43 excise the symptomatic mass remains a critically unresolved issue. The general consensus
44
45 is that ectopic bone should not be removed until the mass has fully matured as confirmed
46
47 by radiographic evidence^{18,28-30} and/or until patients have demonstrated normalized serum
48
49 alkaline phosphatase (AP) levels.^{27,26} While early resection has been generally promising,
50
51 there is still uncertainty regarding surgical timing and recurrence,³¹ with some reports
52
53 indicating that premature removal results in nearly 100% recurrence rate.³² To date, there
54
55 remains a paucity of histological evidence to support clinical predictors for assessing HO.
56
57
58
59
60
61
62
63
64
65

1
2
3
4 In an effort to bridge the clinical and histological gap, our team planned a prospective
5
6 case series of MHS patients at Walter Reed National Military Medical Center treated for
7
8 ectopic bone following total hip arthroplasty (THA) or total knee arthroplasty (TKA).
9
10 The goals of this study were (1) to use advanced histological techniques to quantify the
11
12 rate of ectopic bone growth (MAR) and (2) to compare HO bone morphology with a
13
14 previous study by our team which investigated wounded warriors injured in combat²⁵ to
15
16 understand bone architecture differences and provide general clinical management
17
18 recommendations for the military and general population.
19
20
21
22
23
24
25

26 **METHODS**

27
28 Patients treated between the periods of June 2012 and March 2015 with symptomatic
29
30 HO following TJR were included in this institutional review board-approved study.
31
32 Patient enrollment, recruitment and treatment adhered to Isaacson et al.'s protocol
33
34 developed for wounded warriors.²⁵ In short, participants were identified by physician
35
36 referral and once the determination was made that symptomatic HO required excision,
37
38 subjects were given oxytetracycline (250mg/tid) on four separate dates prior to their
39
40 scheduled surgery to determine their MAR (i.e. bone growth rate). Dosing was slightly
41
42 variable per the participant's clinical schedule, but typically consisted of a two day
43
44 dosing period, six day hiatus, two day dosing period, and two day washout, followed by
45
46 surgical excision. Surgery date was determined per the referring surgeon's clinical
47
48 judgment and was not influenced by oxytetracycline dosing schedules. Patient
49
50 radiographic data was blinded and reviewed by an attending orthopedic surgeon (BKP) to
51
52
53
54
55
56
57
58
59
60
61
62
63
64
65

1
2
3
4 assess HO severity prior to resection as 0%, none; < 25%, mild; 25%-50%, moderate; >
5
6 50%, severe.³³
7

8
9 Following HO excision, samples were deidentified, photographed, radiographed, fixed in
10 formalin, dehydrated in ascending grades of ethanol and embedded in
11 polymethylmethacrylate according to standard laboratory procedures.^{34,35} Samples were
12 analyzed for MAR, SEM and light microscopy as previously described by Isaacson et
13 al.²⁵ Demographic information was captured for each participant using the local electronic
14 medical record systems and included gender, age, date of initial and excision surgeries,
15 height, weight and HO anatomical location.
16
17
18
19
20
21
22
23
24
25
26
27

28 **RESULTS**

29
30
31 Threepatientswere enrolled in this research study and met the inclusion criteria and
32
33 experiencedsymptomatic HO following TJR (two cases of TKA and one of THA).Two
34
35 subjects were male and one was female, 69.0±7.8 inches, 237.7±28.3 pounds and61±7
36
37 years of age at the time of HO excision. HO was graded as mild in all cases, but required
38
39 removal due to limited range of motion and pain. HO was mature and in a quiescent state
40
41 at the time of surgical resection based on SEM and light microscopy.Clinical and
42
43 radiographic evidence demonstrated no sign of recurrence three months post-operatively
44
45
46
47 in all patients.
48
49

50
51
52
53 Histological data indicated that MAR levels were 1.7 times higher than non-pathological
54
55 human bone at the time of surgical intervention (1.7 ± 0.7 $\mu\text{m}/\text{day}$, range: 1.3-2.6
56
57 $\mu\text{m}/\text{day}$) compared to the known 1.0 $\mu\text{m}/\text{day}$.³⁶ The amount of single and double labeled
58
59
60
61
62
63
64
65

1
2
3
4 calculated during flurochrome labeling were 2.0 ± 2.0 and 1.3 ± 0.6 respectively; these
5
6 values were determined to be significantly lower than ectopic bone observed in our
7
8 previous study of wounded warriors (as confirmed by an independent samples t-test after
9
10 verifying homogeneity of variance ($p < 0.0001$)). SEM and light microscopic images
11
12 showed HO to have a trabecular structure with bone chips (Figures 1-4).
13
14
15
16
17
18

19 **DISCUSSION**

20
21 The HO bone specimens analyzed in our patients following TJR consisted of mature
22
23 trabecular bone with a meanMAR of $1.7 \mu\text{m}/\text{day}$. This bone growth rate was the same as
24
25 the wounded warrior segment previously studied by our team; however, one striking
26
27 difference was the type of bone observed. More specifically, the HO samples investigated
28
29 following blast-related injuries in wounded warriors consisted of cortical, cancellous and
30
31 woven bone with an average of 270 ± 280 single and 365 ± 371 double labels.²⁵ The veterans
32
33 observed in this study only demonstrated trabecular bone and single and double labels
34
35 were significantly lower at 2.0 ± 2.0 and 1.3 ± 0.6 respectively ($p < 0.0001$). These
36
37 differences may be attributed to several factors that include the differences in subject's age
38
39 (young vs. elderly), traumatic insult (trauma vs. post-operative complication) and
40
41 prophylactic treatments (used in younger wounded warriors but not in elderly TJR
42
43 patients). However, we believe that the most likely driver for the differences in bone
44
45 types is the trauma mechanism. Improvised explosive devices (IEDs) used in theater
46
47 cause extensive polytrauma, which has the potential to displace microscopic bone in the
48
49 localized area in addition to instigating a dysplastic progenitor cell healing response.
50
51 Although the limb is debrided prior to surgical intervention, extensive bone injury
52
53
54
55
56
57
58
59
60
61
62
63
64
65

1
2
3
4 following an IED, disrupts the tightly coupled process between osteogenesis and
5
6 angiogenesis, and sets off a cascade of potent factors which includes, hypoxia inducible
7
8 factor alpha (HIF), vascular endothelial growth factor (VEGF), transforming growth
9
10 factor beta (TGF β), and fibroblast growth factor (FGF).³ Remaining microscopic bone
11
12 fragments may be a catalyst for developing HO when the localized microenvironment is
13
14 alkaline and conducive for osseous growth.
15
16
17
18
19
20

21 The fact that the MAR levels of the TJR patients were the same as the wounded warriors
22
23 (1.7 μ m/day) also represents a unique and previously unreported finding. Because data
24
25 herein is only a case study it may be possible that the mean HO growth is approximately
26
27 1.7 μ m/day across all diseases states, or this similarity may be due to differences in
28
29 vasculature between cancellous and cortical bone. As noted above, wounded warriors
30
31 demonstrated a hybrid of cortical, cancellous and woven bone,²⁵ whereas the veterans in
32
33 this study only demonstrated trabecular bone. Trabecular bone porosity is reported to be
34
35 between 50-95%,³⁷ whereas Haversian canals which provide perfusion to cortical bone
36
37 comprise only 5-10% of the cross sectional area.³⁷ Given the differences in bone types,
38
39 volume and anatomical location where HO developed (in the wounded warriors it was
40
41 mainly located in the musculature adjacent to long bones as compared to the periarticular
42
43 region for veterans), samples tended to be larger for those with combat injuries.
44
45
46
47
48
49
50
51
52

53 ***Limitations***

54
55 Although this study provides unique insights regarding the MAR of ectopic bone
56
57 following TJR, the principle limitation is that the small sample size, which does not allow
58
59
60
61
62
63
64
65

1
2
3
4 for robust statistical analysis. In order to fully understand ectopic bone architecture and
5
6
7 MAR, a larger, more highly powered study is required.
8
9

10 11 **CONCLUSION** 12

13
14 TJR is valuable surgical alternative for persons with limited range of motion or pain due
15
16 to degenerative, inflammatory, or post-traumatic arthrosis. This problem is further
17
18 compounded by the fact that there is limited association between histology and clinical
19
20 predictors for deciding when surgical intervention is appropriate. Data from this study
21
22 demonstrates that HO grew approximately 1.7x faster than non-pathological human bone,
23
24 and the type of HO bone may vary based on the patient population and injury mechanism.
25
26
27 Additional work is necessary to further elucidate HO pathophysiology and the
28
29 relationships between clinical criteria, histology/MAR, and HO recurrence.
30
31
32
33
34
35
36
37
38
39
40
41
42
43
44
45
46
47
48
49
50
51
52
53
54
55
56
57
58
59
60
61
62
63
64
65

REFERENCES

1. Isaacson BM, Brown AA, Brunker LB, Higgins TF, Bloebaum RD. Clarifying the structure and bone mineral content of heterotopic ossification. *The Journal of surgical research* 2011;167:e163-70.
2. Isaacson BM, Stinstra JG, MacLeod RS, Pasquina PF, Bloebaum RD. Developing a quantitative measurement system for assessing heterotopic ossification and monitoring the bioelectric metrics from electrically induced osseointegration in the residual limb of service members. *Annals of biomedical engineering* 2010;38:2968-78.
3. isaacson BM, Swanson TM, Potter BK, Pasquina P. Tourniquet Use in Combat-Injured Service Members: A Link with Heterotopic Ossification? *Journal of Othopedic Research & Reviews* 2014;6:27-31.
4. Isaacson BM, Weeks SR, Pasquina PF, Webster JB, Beck JP, Bloebaum RD. The road to recovery and rehabilitation for injured service members with limb loss: a focus on Iraq and Afghanistan. *US Army Medical Department journal* 2010:31-6.
5. Isaacson BM, Weeks SR, Potter BK, Pasquina P, Bloebaum RD. Relationship Between Volumetric Measurements of Heterotopic Ossification in Wounded Service Members and Clinically Available Screening Tools. *Journal of Prosthetics and Orthotics* 2012;24:138-43.
6. Cohn RM, Schwarzkopf R, Jaffe F. Heterotopic ossification after total hip arthroplasty. *American journal of orthopedics* 2011;40:E232-5.
7. DeLee J, Ferrari A, Charnley J. Ectopic bone formation following low friction arthroplasty of the hip. *Clin Orthop Relat Res* 1976:53-9.
8. Ahrengart L. Periarticular heterotopic ossification after total hip arthroplasty. Risk factors and consequences. *Clin Orthop Relat Res* 1991:49-58.
9. Errico TJ, Fetto JF, Waugh TR. Heterotopic ossification. Incidence and relation to trochanteric osteotomy in 100 total hip arthroplasties. *Clin Orthop Relat Res* 1984:138-41.
10. Hierton C, Blomgren G, Lindgren U. Factors associated with heterotopic bone formation in cemented total hip prostheses. *Acta Orthop Scand* 1983;54:698-702.
11. Kircher J, Martinek V, Mittelmeier W. Heterotopic ossification after minimally invasive rotator cuff repair. *Arthroscopy* 2007;23:1359 e1-3.
12. Ritter MA, Vaughan RB. Ectopic ossification after total hip arthroplasty. Predisposing factors, frequency, and effect on results. *The Journal of bone and joint surgery American volume* 1977;59:345-51.

13. Eggli S, Rodriguez J, Ganz R. Heterotopic ossification in total hip arthroplasty: the significance for clinical outcome. *Acta orthopaedica Belgica* 2000;66:174-80.
14. Goel A, Sharp DJ. Heterotopic bone formation after hip replacement. The influence of the type of osteoarthritis. *The Journal of bone and joint surgery British volume* 1991;73:255-7.
15. Iorio R, Healy WL. Heterotopic ossification after hip and knee arthroplasty: risk factors, prevention, and treatment. *The Journal of the American Academy of Orthopaedic Surgeons* 2002;10:409-16.
16. Schafer SJ, Schafer LO, Anglen JO, Childers M. Heterotopic ossification in rehabilitation patients who have had internal fixation of an acetabular fracture. *Journal of rehabilitation research and development* 2000;37:389-93.
17. Spencer JD, Missen GA. Pseudomalignant heterotopic ossification ("myositis ossificans"). Recurrence after excision with subsequent resorption. *J Bone Joint Surg Br* 1989;71:317-9.
18. Genet F, Marmorat JL, Lautridou C, Schnitzler A, Mailhan L, Denormandie P. Impact of late surgical intervention on heterotopic ossification of the hip after traumatic neurological injury. *J Bone Joint Surg Br* 2009;91:1493-8.
19. Brooker AF, Bowerman JW, Robinson RA, Riley LH, Jr. Ectopic ossification following total hip replacement. Incidence and a method of classification. *The Journal of bone and joint surgery American volume* 1973;55:1629-32.
20. Board TN, Karva A, Board RE, Gambhir AK, Porter ML. The prophylaxis and treatment of heterotopic ossification following lower limb arthroplasty. *The Journal of bone and joint surgery British volume* 2007;89:434-40.
21. Global Checkup: Most People Living Longer, But Sicker. *National Geographic*, 2012.
22. Neogi T. The epidemiology and impact of pain in osteoarthritis. *Osteoarthritis and cartilage / OARS, Osteoarthritis Research Society* 2013;21:1145-53.
23. Inpatient Surgery. 2010.
24. Potter BK, Forsberg JA, Davis TA, et al. Heterotopic ossification following combat-related trauma. *The Journal of bone and joint surgery American volume* 2010;92 Suppl 2:74-89.
25. Isaacson BM PB, Bloebaum RD, Epperson RT, Kawaguchi BS, Swanson TM, Pasquina PF. A Link Between Clinical Predictors of Heterotopic Ossification and Histological Analysis for Improved Surgical Planning in Combat Injured Service Members. *JBJS* 2015;(under review).

- 1
2
3
4 26. Kaplan FS, Craver R, MacEwen GD, et al. Progressive osseous heteroplasia: a
5 distinct developmental disorder of heterotopic ossification. Two new case reports and
6 follow-up of three previously reported cases. The Journal of bone and joint surgery
7 American volume 1994;76:425-36.
8
9
- 10 27. Forsberg JA, Potter BK. Heterotopic ossification in wartime wounds. J Surg
11 Orthop Adv 2010;19:54-61.
12
- 13 28. Bayley SJ. Funnybones: A Review of the Problem of Heterotopic Bone
14 Formation. Orthopaedic Review 1979;8:113-20.
15
- 16 29. Kubacek V, Fait M, Poul J. A case of heterotopic ossification in the hip joint area
17 following skin burn. Acta Chir Plast 1977;19:209-14.
18
- 19 30. Furman R, Nicholas JJ, Jivoff L. Elevation of the serum alkaline phosphatase
20 coincident with ectopic-bone formation in paraplegic patients. The Journal of bone and
21 joint surgery American volume 1970;52:1131-7.
22
- 23 31. Chalidis B, Stengel D, Giannoudis PV. Early excision and late excision of
24 heterotopic ossification after traumatic brain injury are equivalent: a systematic review of
25 the literature. Journal of neurotrauma 2007;24:1675-86.
26
- 27 32. Mavrogenis AF, Soucacos PN, Papagelopoulos PJ. Heterotopic ossification
28 revisited. Orthopedics 2011;34:177.
29
- 30 33. Potter BK, Burns TC, Lacap AP, Granville RR, Gajewski DA. Heterotopic
31 ossification following traumatic and combat-related amputations. Prevalence, risk factors,
32 and preliminary results of excision. The Journal of bone and joint surgery American
33 volume 2007;89:476-86.
34
- 35 34. Bloebaum RD, Rhodes DM, Rubman MH, Hofmann AA. Bilateral tibial
36 components of different cementless designs and materials: Microradiographic,
37 backscattered imaging, and histologic analysis. Clin Orthop Relat Res 1991;268:179-87.
38
- 39 35. Bloebaum RD, Rubman MH, Hofmann AA. Bone ingrowth into porous-coated
40 tibial components implanted with autograft bone chips: Analysis of ten consecutively
41 retrieved implants. J Arthroplasty 1992;7:483-93.
42
- 43 36. Willie BM, Bloebaum RD, Bireley WR, Bachus KN, Hofmann AA. Determining
44 relevance of a weight-bearing ovine model for bone ingrowth assessment. Journal of
45 biomedical materials research Part A 2004;69:567-76.
46
- 47 37. Behari J. Elements of Bone Biophysics Biophysical Bone Behaviour: Principles
48 and Applications. Singapore: John Wiley & Sons; 2009:1-52.
49
50
51
52
53
54
55
56
57
58
59
60
61
62
63
64
65

FIGURES LEGENDS

Figure 1: (A) BSE micrograph from Patient 1's resected HO. Note the dark grey areas (yellow arrows) of bone that indicate recently remodeling activity. (B) BSE micrograph showing a cluster of phosphorus (white) particles in the outer region of the specimen, which likely occurred during the removal since no foreign body responses were noted during light microscopy. Note: Grey=Bone and Black=Pore Space and Soft Tissue.

Figure 2: BSE micrograph from Patient 2 HO. Note the bone resorption (yellow arrows) at the outer boundaries and bone fragment (red arrow) within the ectopic bone.

Figure 3: BSE micrograph from Patient 3 showing a trabecular like bone structure of HO. Note the unincorporated bone chip (yellow arrows) and (b) bone chip (red arrow) that has been incorporated by new bone growth.

Figure 4: Light microscopy image from Patient 3 demonstrating that HO was (A) in a quiescent state (yellow arrows) and (B) bone chips that were observed (red arrow). Note: Pink=Bone, Blue=Tissue/Cells & White=Pore Space.

Figure 1
[Click here to download high resolution image](#)

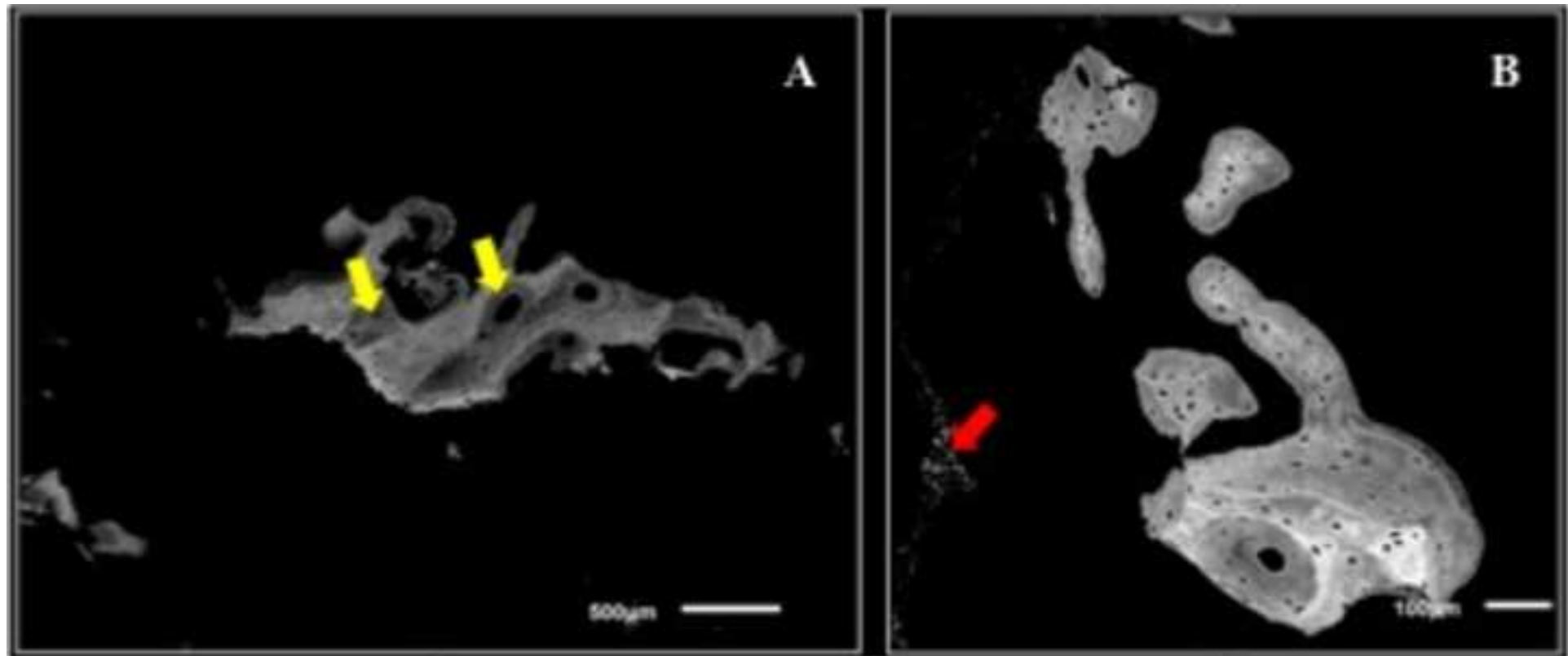

Figure 2
[Click here to download high resolution image](#)

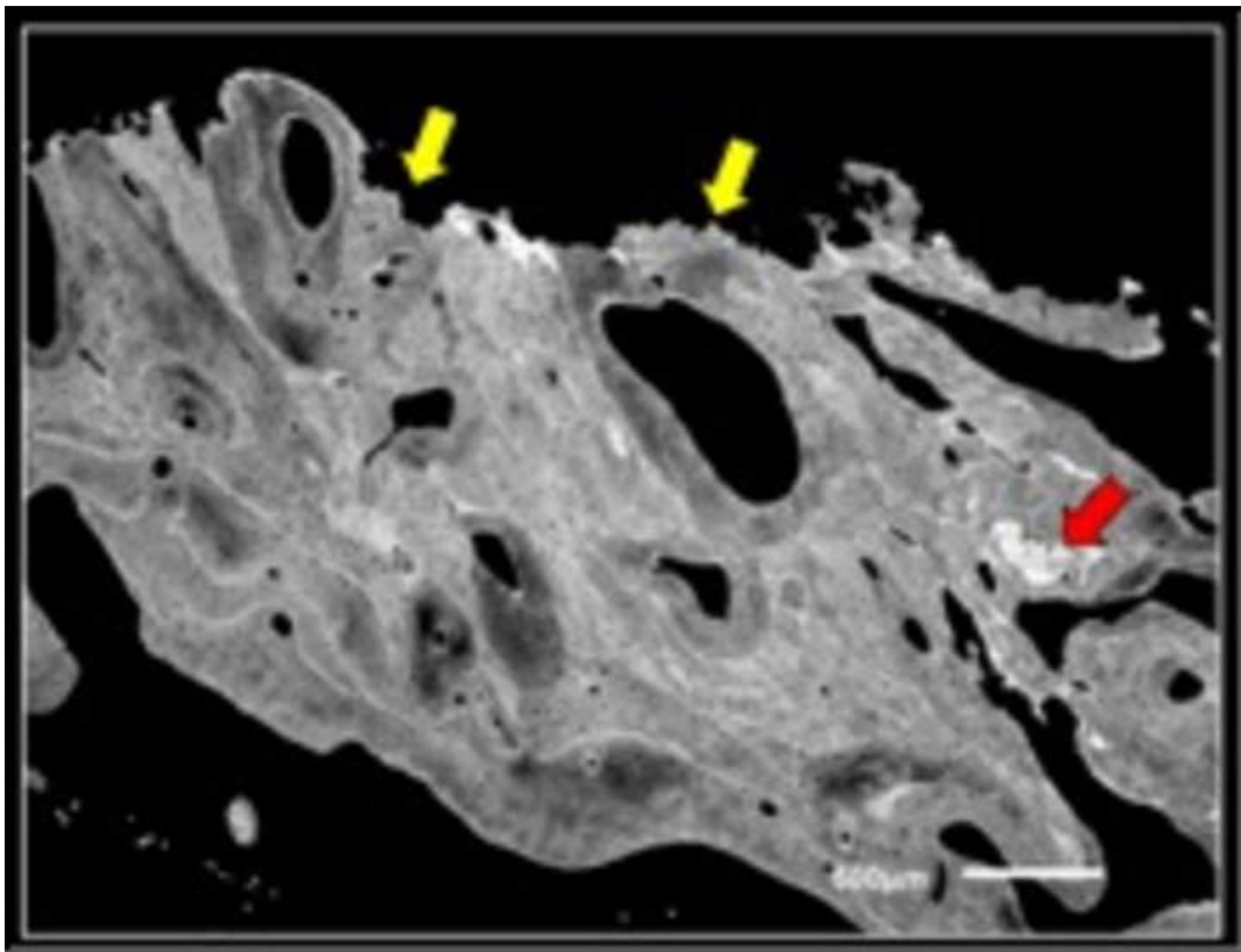

Figure 3
[Click here to download high resolution image](#)

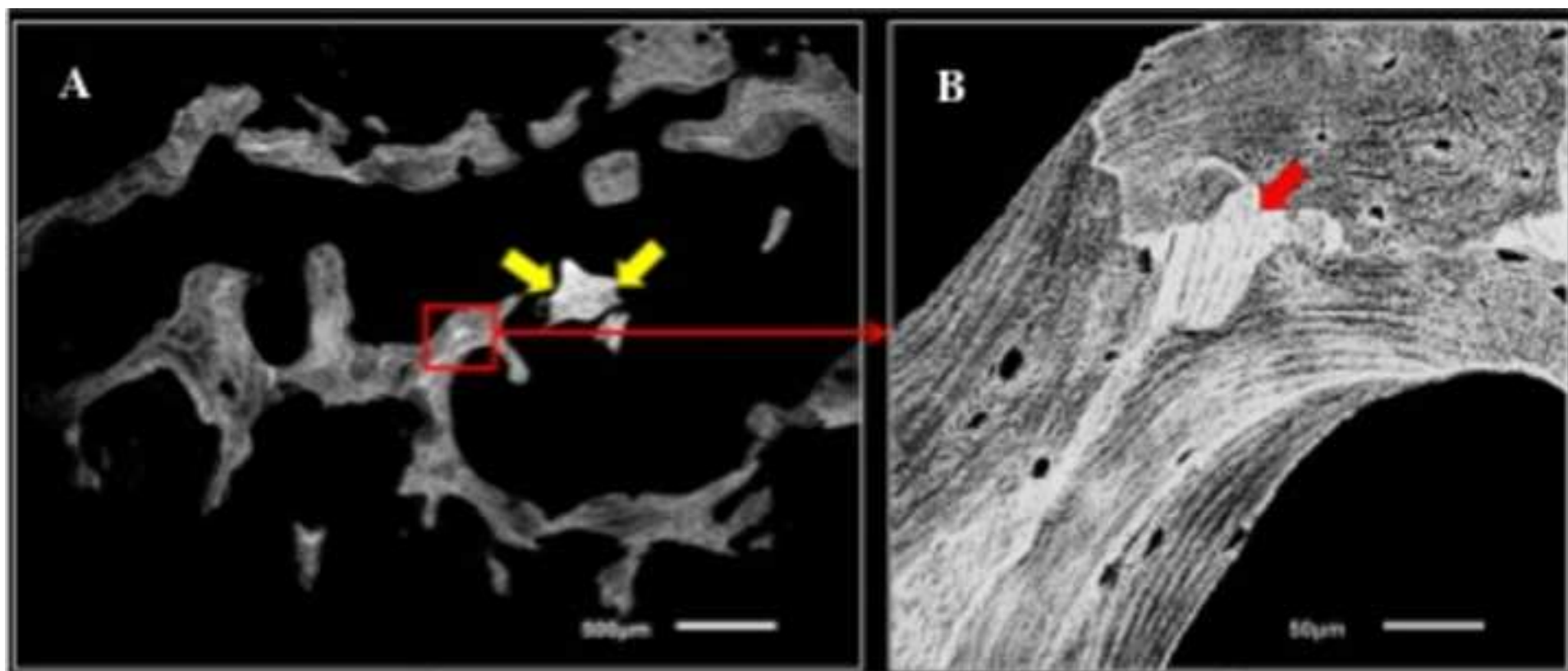

Figure 4
[Click here to download high resolution image](#)



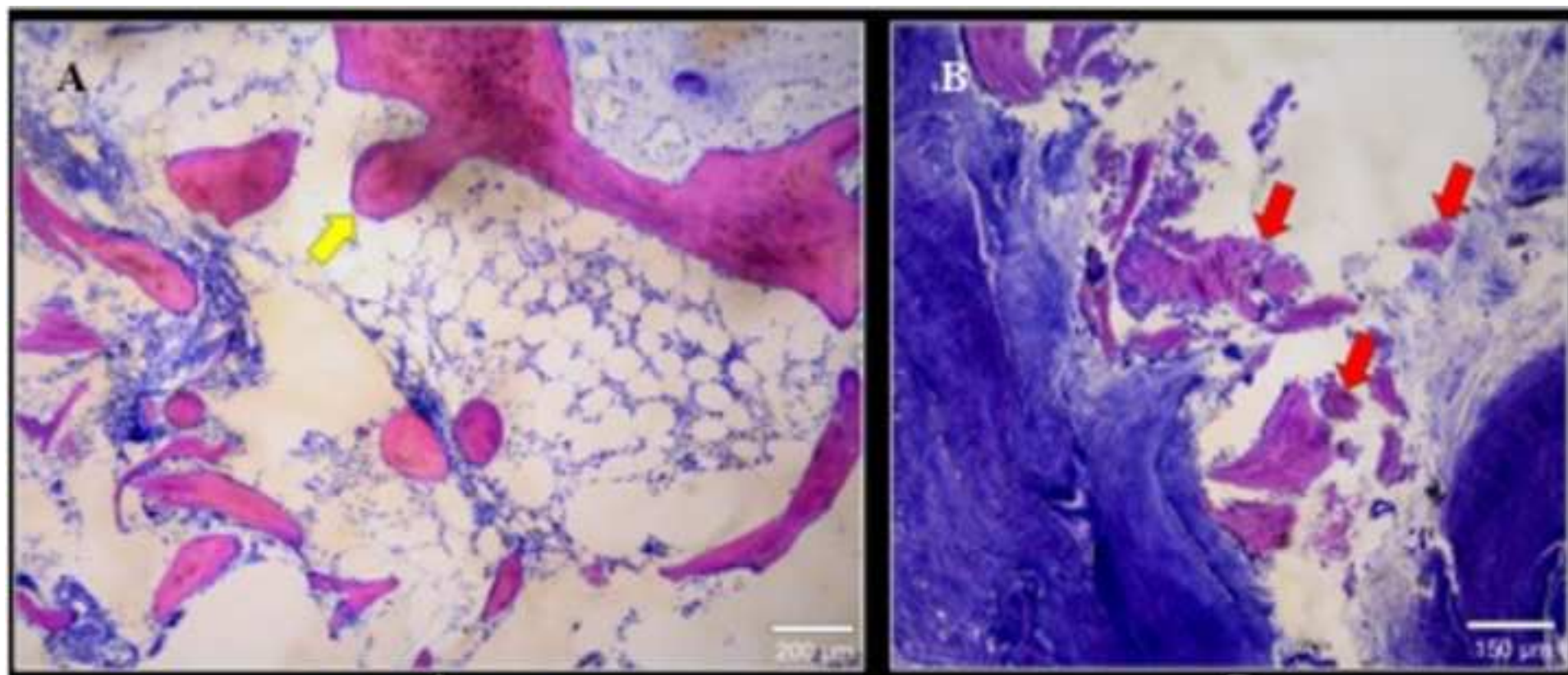

Tourniquet use in combat-injured service members: a link with heterotopic ossification?

Brad M Isaacson^{1,2}
 Thomas M Swanson^{1,2,4}
 Benjamin K Potter⁴
 Paul F Pasquina^{2,3}

¹The Henry M Jackson Foundation for the Advancement of Military Medicine,

²The Center for Rehabilitation Sciences Research, Department of Physical Medicine and Rehabilitation, Uniformed Services University of Health Sciences, ³Department of Rehabilitation, Walter Reed National Military Medical Center, ⁴Department of Orthopaedics, Walter Reed National Military Medical Center, Bethesda, MA, USA

Abstract: Tourniquet use during Operation Enduring Freedom (OEF) and Operation Iraqi Freedom (OIF) has contributed to the high survival rate of combat-injured service members. While preservation of a life – even at the potential expense of a limb – should always take precedence, delayed perfusion in traumatized residual limbs may alter the proliferation, differentiation, and function of endothelial and osteoprogenitor cells. Given the synergistic relationship between angiogenesis and osteogenesis, and the influence of environmental conditions on bone formation, hypoxic conditions from tourniquets may in part explain the higher frequency of heterotopic ossification (HO) present during OIF/OEF. Determining a correlation between tourniquet usage/duration on subsequent HO formation remains challenging. Long-term retrospective investigations have been limited, since the United States Army's Institute of Surgical Research did not standardized tourniquet issuance until July 2004. Thus, associating tourniquet-induced HO in previous military conflicts is not feasible, since poor medical documentation and inadequate application of these medical devices prevent large-scale meta-analyses. Therefore, this article focuses on the basics of bone biology and how tourniquet usage following combat trauma may impact osteogenesis, and subsequently, ectopic bone formation.

Keywords: heterotopic ossification, osteogenesis, combat, trauma, ectopic bone, osteoprogenitor cells, Operation Iraqi Freedom, Operation Enduring Freedom

Introduction

Medical advancements in Operation Enduring Freedom (OEF) and Operation Iraqi Freedom (OIF) have led to a 92% survival rate of combat-injured service members, a higher proportion than previous military conflicts.¹ Congressional databases have indicated that, as of December 2013, returning US military combatants have sustained 1,558 major limb amputations (762 from OEF and 796 from OIF/Operation New Dawn [OND]).² Utilizing tourniquets for controlling hemorrhaging on the battlefield has contributed to this progression, as 70% of injuries sustained in OIF and OEF have been to the musculoskeletal system,³ with uncontrolled bleeding accounting for 50% of all combat fatalities.⁴ While preservation of a life – even at the potential expense of a limb – has always taken and should always take precedence,⁵ concerns about gangrene and neuromuscular damage from prolonged vascular occlusion prevented widespread acceptance of tourniquets during World War I, World War II, and the Vietnam War.^{5,6} However, retrospective reviews from these military conflicts have noted that approximately 7%–9% of battlefield deaths may have been prevented with tourniquet usage.^{4,5} This statistic coupled with the rapid evacuation strategies in OIF/OEF and data from the Israeli Defense Forces

Correspondence: Brad M Isaacson
 316 Mill Street EXT, Lancaster,
 MA 01523, USA
 Tel +1 610 772 7252
 Email bmisacson@gmail.com

Medical Corps have demonstrated the effectiveness of tourniquets for preventing exsanguinations in the military pre-hospital setting.⁷ As such, each US service member is now equipped with a tourniquet.

When a tourniquet is appropriately applied and inflated to 300–400 mmHg in theater, all arterial bleeding within the extremity ceases⁸ and hypoxemic conditions remain until surgical intervention is possible. In some instances, postoperative wound hypoxia may persist upon tourniquet release, due to vasoconstriction and distal microvasculature blockage from cellular debris.⁸ Delayed perfusion in traumatized residual limbs may exacerbate damage to the underlying endothelial cells and initiate a cascade of potent mitogenic factors known to control the proliferation, differentiation, and function of osteoprogenitor cells.⁹ Given the synergistic relationship between angiogenesis and osteogenesis,¹⁰ and the influence of environmental conditions on bone formation,⁹ hypoxic conditions from tourniquets may in part explain the high frequency of heterotopic ossification (HO) seen during OIF/OEF.

HO is a pathological process characterized by ectopic bone growth in musculature and/or periarticular regions and frequently manifests following tissue trauma, traumatic limb amputation, and brain/spinal-cord injury^{11–16} (Figure 1). The occurrence of HO following combat-related injury has been reported in the US military medical literature since the Civil War¹⁷ and World War I;¹⁸ however, OEF and OIF have been unique. The peer-reviewed literature has indicated that approximately 63%–65% of wounded service members with traumatic combat-related limb loss have experienced HO during OIF/OEF,^{11,19,20} a much higher frequency than in other military conflicts. Ectopic bone growth has been significantly correlated with the trauma mechanism, zone of injury, and postoperative negative-pressure treatment,²¹ but, to the author's knowledge, to date, no studies have examined the potential link between tourniquet use/duration and the potential manifestation of ectopic bone formation in combat-injured service members.

Assessing hypoxia-induced HO from tourniquet usage remains challenging, as it was not until July 2004 that the United States Army's Institute of Surgical Research issued a recommendation that every soldier carry a modern tourniquet.²² Additionally, correlating tourniquet-induced HO in previous military conflicts is not feasible, since poor medical documentation and inadequate application of these medical devices prevent large-scale meta-analyses.⁵ Therefore, this article focuses on the basics of bone biology and how tourniquet usage following combat trauma



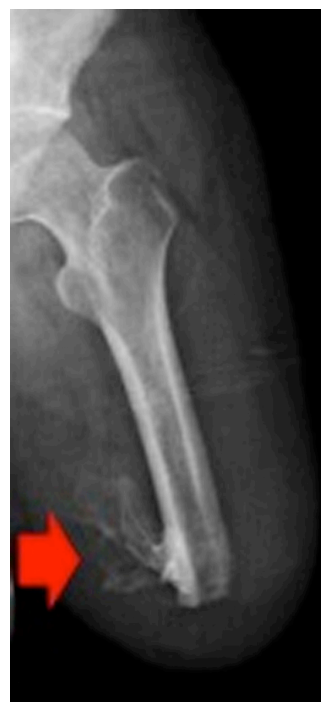

Figure 1 Radiographic image demonstrating heterotopic ossification within the residual limb of a combat-injured service member.

may impact osteogenesis, and subsequently, ectopic bone formation.

Narrative

Research has indicated that endothelial cells, which play a key role in angiogenesis, are of critical importance for bone formation, repair, and HO development.²³ Impairment to the underlying endothelial cells from an oxygen-deprived microenvironment (as is the case with tourniquet usage) sets off a cascade of events once hypoxia-inducible factor-1 alpha (HIF-1 α), an oxygen-sensitive proteolytic mechanism, becomes stabilized.¹⁰ HIF-1 α translocation from the cytoplasm to nucleus may initiate chemotactic agents, including upregulation of vascular endothelial growth factor (VEGF), transforming growth factor beta, fibroblast growth factor, and glucose transporters.²⁴ In fact, overexpression of HIF-1 α through the selective deletion of the *Von Hippel–Lindau* gene in a small-animal model has demonstrated a significant increase in VEGF, which resulted in extremely dense, well-vascularized bones.²⁴

Elevations in HIF-1 α and VEGF have been noted to directly influence blood-vessel invasion into ossification centers and are key to chondrocyte survival.²⁵ For instance, HIF-1 α levels impact chondrocyte proliferation at the epiphyseal plate,¹⁰ an anatomical location renowned for having an alkaline pH and decreased oxygen content²⁶ during skeletal

growth and development. Decreased oxygen content and hypoxic conditions have also been linked with increases in alkaline phosphatase (AP) levels²⁷ and HIF-2 α , which may regulate RunX2, a master osteoblast factor necessary for differentiation.¹⁰ These observations may in part explain the rise in tourniquet-induced hypoxic HO formation, as Isaacson et al previously noted that ectopic bone formation occurred from endochondral ossification (Figure 2).¹³

The hypoxic conditions that transpire following tourniquet usage may also influence mesenchymal stem cell (MSC) function. In vitro experimentation with bone-marrow stromal cells has shown that MSC differentiation accelerated threefold in hypoxic versus normoxic conditions;²⁷ while a separate study also indicated that a deoxygenated environment increases bone morphogenetic protein 2 messenger RNA expression 2.5-fold after only 2 hours.⁹ The importance of MSC function and its link with HO occurrence has previously been identified in war-traumatized muscle tissue.²⁸ In a study by Nesti et al, debrided muscle from soldiers sustaining traumatic open extremity injuries were harvested, enriched, expanded in culture, and exposed to induction media for osteogenesis, chondrogenesis, and adipogenesis.²⁸ Genetic markers in the traumatized tissue demonstrated the potential of these cells to differentiate into multiple mesenchymal lineages.²⁸ War-traumatized muscle tissue also exhibited a significant increase in AP activity, production of a mineralized bone matrix, and upregulation of osteoblast-associated gene *CBFA1*,²⁹ all of which are correlative factors for HO. Therefore, disruption of homeostatic MSC processes following tourniquet use may adversely mediate MSC differentiation through a similar mechanism as seen in war-traumatized soft tissues, with the mutual malefactor being extended peripheral hypoxia as a result of inadequate blood circulation.

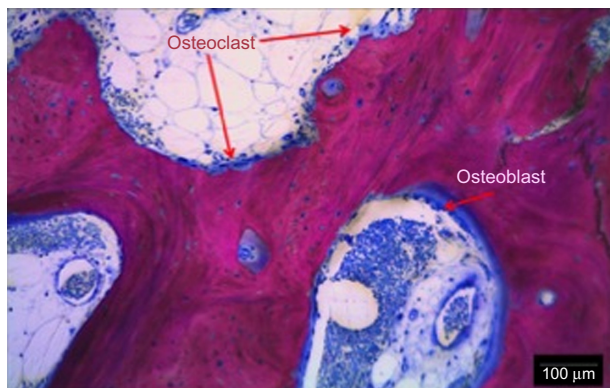

Figure 2 Heterotopic ossification bone sectioned, stained, and analyzed using light microscopy. Note the distinct regions of bone formation and resorption due to osteoblasts and osteoclasts.

Hypoxic environments and endothelial cell damage have been previously linked with ossification in two murine HO models; however, there remains a knowledge gap and translational concern between small-animal models and the clinical condition. In one study by Lounev et al, researchers isolated vascular endothelial and smooth-muscle cells to determine their respective contribution to stages of ectopic bone development.²³ Cells expressing the vascular endothelial tissue-specific Tie2/Tek marker at some point in their development contributed heavily to the osteogenic stages of HO, while the role of smooth-muscle cell lineages was negligible.²³ The identification of endothelial-specific precursors suggests the tissue plays a critical role in the disease's progression and may be a cause for HO resulting from hypoxia-induced cellular damage.

Understanding the link between tourniquet use, persistent tissue hypoxia, and HO formation may improve the standard of care for wounded service members suffering combat-related amputations. Persistent tissue hypoxia remains a frequent problem in the management of open wounds, as low oxygenation has been demonstrated to have deleterious effects on wound closure rates, latency to resumption of an unperturbed blood flow, and may delay the final stages of healing.³⁰ Although there are several diagnostic measures available to determine the rate of hypoxia in localized tissue, none of the methods is without its faults and requires strict adherence to protocols to collect reliable data. Direct measurement, albeit the most accurate method, is generally avoided due to its invasiveness.³¹ Several imaging-derived techniques (positron emission tomography and magnetic resonance imaging scans) are primarily applicable to research rather than clinical applications due to their costliness and lengthy procedures; while other techniques such as duplex ultrasonography and arteriography are most helpful for mapping the revascularization of under-perfused tissue.^{31,32} New techniques like near-infrared spectroscopy and blood oxygen level-dependent magnetic resonance imaging may provide noninvasive, precise, and time-effective means to determining tissue hypoxia, but their outputs still require fine-tuning by developers before they can become clinically relevant diagnostic tools.^{31,33}

Future directions

While this narrative provides plausible rationales as to why hypoxic environments, such as is the case with tourniquets, may be associated with the higher incidences of HO formation in our nation's service members during OIF/OEF/OND, further empirical evidence is required to fully understand the

etiology of HO. The next steps for assessing the link between tourniquet duration, tissue hypoxia, and HO formation may include conducting simulated blast-related ovine models (rather than small murine studies), since the mineral apposition rate of bone in these animals more closely matches that of human bone.³⁴ Improved diagnostic techniques are also required to better understand hypoxic tissue pathology independent of tourniquet use.^{31,33} By further developing these preclinical models, researchers may begin to bridge the current knowledge gap in HO research.

Acknowledgments

This material is based upon work supported by the United States Department of the Army under Award Numbers W81XWH-12-2-0017 to the Henry M Jackson Foundation for the Advancement of Military Medicine, Inc. (Fort Detrick, MD, USA) and NF90UG to the Center for Rehabilitation Science Research (Bethesda, MD, USA).

Disclaimer

The opinions or assertions contained herein are the private views of the authors and are not to be construed as official or as reflecting the views of the United States Department of the Army, the United States Department of Defense, or the US Government.

Disclosure

The authors declare that they have no conflicts of interest in this work.

References

- Isaacson BM, Weeks SR, Pasquina PF, Webster JB, Beck JP, Bloebaum RD. The road to recovery and rehabilitation for injured service members with limb loss: a focus on Iraq and Afghanistan. *US Army Med Dep J*. Jul-Sep 2010;31-36.
- Fisher H. A Guide to U.S. Military Casualty Statistics: Operation New Dawn, Operation Iraqi Freedom, and Operation Enduring Freedom. Available from: <http://www.fas.org/sgp/crs/natsec/RS22452.pdf>. Accessed February 27, 2014.
- Covey DC. Combat orthopaedics: a view from the trenches. *J Am Acad Orthop Surg*. 2006;14(10 Spec No):S10-S17.
- Walters TJ, Wenke JC, Kauvar DS, et al. Laboratory evaluation of battlefield tourniquets in human volunteers. *US Army Med Dep J*. Apr-Jun 2005;50-57.
- Richey SL. Tourniquets for the control of traumatic hemorrhage: a review of the literature. *World J Emerg Surg*. 2007;2:28.
- Walters TJ, Mabry RL. Issues related to the use of tourniquets on the battlefield. *Mil Med*. 2005;170(9):770-775.
- Lakstein D, Blumenfeld A, Sokolov T, et al. Tourniquets for hemorrhage control on the battlefield: a 4-year accumulated experience. *J Trauma*. 2003;54(Suppl 5):S221-S225.
- Clarke MT, Longstaff L, Edwards D, Rushton N. Tourniquet-induced wound hypoxia after total knee replacement. *J Bone Joint Surg Br*. 2001;83(1):40-44.
- Bouletreau PJ, Warren SM, Spector JA, et al. Hypoxia and VEGF up-regulate BMP-2 mRNA and protein expression in microvascular endothelial cells: implications for fracture healing. *Plast Reconstr Surg*. 2002;109(7):2384-2397.
- Riddle RC, Khatri R, Schipani E, Clemens TL. Role of hypoxia-inducible factor-1alpha in angiogenic-osteogenic coupling. *J Mol Med (Berl)*. 2009;87(6):583-590.
- Potter BK, Burns TC, Lacap AP, Granville RR, Gajewski DA. Heterotopic ossification following traumatic and combat-related amputations. Prevalence, risk factors, and preliminary results of excision. *J Bone Joint Surg Am*. 2007;89(3):476-486.
- Potter BK, Forsberg JA, Davis TA, et al. Heterotopic ossification following combat-related trauma. *J Bone Joint Surg Am*. 2010; 92 Suppl 2:74-89.
- Isaacson BM, Brown AA, Brunker LB, Higgins TF, Bloebaum RD. Clarifying the structure and bone mineral content of heterotopic ossification. *J Surg Res*. 2011;167(2):e163-e170.
- Shehab D, Elgazzar AH, Collier BD. Heterotopic ossification. *J Nucl Med*. 2002;43(3):346-353.
- Isaacson BM, Weeks SR, Potter BK, Pasquina P, Bloebaum RD. Relationship between volumetric measurements of heterotopic ossification in wounded service members and clinically available screening tools. *J Prosthet Orthot*. 2012;JPO 24-3B:138-143.
- Isaacson BM, Stinstra JG, MacLeod RS, Pasquina PF, Bloebaum RD. Developing a quantitative measurement system for assessing heterotopic ossification and monitoring the bioelectric metrics from electrically induced osseointegration in the residual limb of service members. *Annals of Biomedical Engineering*. 2010;38:2968-2978.
- Otis GA, Huntington DL. Wounds and complications. In: Barnes JK, editor. *The Medical and Surgical History of the War of the Rebellion*. Part 3, Vol 2, Surgical History. Washington DC: Government Printing Office; 1883:880.
- Brackett EG. Care of the amputated in the United States. In: Ireland MW, editor. *The Medical Department of the United States Army in the World War*. Vol 11. Part 1. Washington DC: Government Printing Office; 1927:713-748.
- Forsberg JA, Pepek JM, Wagner S, et al. Heterotopic ossification in high-energy wartime extremity injuries: prevalence and risk factors. *J Bone Joint Surg Am*. 2009;91(5):1084-1091.
- Forsberg JA, Potter BK. Heterotopic ossification in wartime wounds. *J Surg Orthop Adv*. 2010;19(1):54-61.
- Brown KV, Dharm-Datta S, Potter BK, et al. Comparison of development of heterotopic ossification in injured US and UK Armed Services personnel with combat-related amputations: preliminary findings and hypotheses regarding causality. *J Trauma*. 2010; 69 Suppl 1:S116-S122.
- Little R. US military widening use of tourniquets. *Baltimore Sun*. May 2, 2005. Available from: <http://www.baltimoresun.com/news/bal-te-tourniquets02may02,0,1361397.story>. Accessed January 15, 2014.
- Lounev VY, Ramachandran R, Wosczyzna MN, et al. Identification of progenitor cells that contribute to heterotopic skeletogenesis. *J Bone Joint Surg Am*. 2009;91(3):652-663.
- Wang Y, Wan C, Deng L, et al. The hypoxia-inducible factor alpha pathway couples angiogenesis to osteogenesis during skeletal development. *J Clin Invest*. 2007;117(6):1616-1626.
- Zelzer E, Mamluk R, Ferrara N, Johnson RS, Schipani E, Olsen BR. VEGFA is necessary for chondrocyte survival during bone development. *Development*. 2004;131(9):2161-2171.
- Brighton CT, Adler S, Black J, Itada N, Friedenberg ZB. Cathodic oxygen consumption and electrically induced osteogenesis. *Clin Orthop Relat Res*. 1975;(107):277-282.
- Ren H, Cao Y, Zhao Q, et al. Proliferation and differentiation of bone marrow stromal cells under hypoxic conditions. *Biochem Biophys Res Commun*. 2006;347(1):12-21.
- Nesti LJ, Jackson WM, Shanti RM, et al. Differentiation potential of multipotent progenitor cells derived from war-traumatized muscle tissue. *J Bone Joint Surg Am*. 2008;90(11):2390-2398.

29. Jackson WM, Aragon AB, Bulken-Hoover JD, Nesti LJ, Tuan RS. Putative heterotopic ossification progenitor cells derived from traumatized muscle. *J Orthop Res*. 2009;27(12):1645–1651.
30. Kivisaari J, Niinikoski J. Effects of hyperbaric oxygenation and prolonged hypoxia on the healing of open wounds. *Acta Chir Scand*. 1975;141(1):14–19.
31. Mathieu D, Mani R. A review of the clinical significance of tissue hypoxia measurements in lower extremity wound management. *Int J Low Extrem Wounds*. 2007;6(4):273–283.
32. Wimberley PD, Grønlund Pedersen K, Olsson J, Siggaard-Andersen O. Transcutaneous carbon dioxide and oxygen tension measured at different temperatures in healthy adults. *Clin Chem*. 1985;31(10):1611–1615.
33. Stefanovska A. Dynamics of blood oxygenation gives better insight into tissue hypoxia than averaged values. *Am J Physiol Heart Circ Physiol*. 2009;296(5):H1224–H1226.
34. Bloebaum RD, Willie BM, Mitchell BS, Hofmann AA. Relationship between bone ingrowth, mineral apposition rate, and osteoblast activity. *J Biomed Mater Res A*. 2007;81(2):505–514.

Orthopedic Research and Reviews

Publish your work in this journal

Orthopedic Research and Reviews is an international, peer-reviewed, open access journal focusing on the patho-physiology of the musculoskeletal system, trauma, surgery and other corrective interventions to restore mobility and function. Advances in new technologies, materials, techniques and pharmacological agents are particularly welcome. The journal welcomes

Submit your manuscript here: <http://www.dovepress.com/orthopedic-research-and-reviews-journal>

original research, clinical studies, reviews & evaluations, expert opinion and commentary, case reports and extended reports. The manuscript management system is completely online and includes a very quick and fair peer-review system, which is all easy to use. Visit <http://www.dovepress.com/testimonials.php> to read real quotes from published authors.

Dovepress

Osseointegration: a review of the fundamentals for assuring cementless skeletal fixation

Brad M Isaacson^{1,2}
Sujee Jeyapalina^{3,4}

¹Henry M Jackson Foundation for the Advancement of Military Medicine,

²The Center for Rehabilitation Sciences Research, Department of Physical Medicine and Rehabilitation, Uniformed Services University of Health Sciences, Bethesda, MD, USA; ³Department of Orthopedics, ⁴Orthopedic Research Laboratory, University of Utah, Salt Lake City, UT, USA

Abstract: Direct skeletal fixation, termed osseointegration, has expanded in the last century and includes use in total joint replacements, the edentulous mandible and maxilla, and percutaneous osseointegrated prosthetics. Although it is well known that titanium and bone have the ability to form a durable bone–implant interface, new applications have emerged in the field of orthopedics, which requires a more thorough assessment of the literature. This review aims to introduce the basic biological principles for attaining osseointegration and discusses the major factors for assuring successful cementless fixation.

Keywords: osseointegration, bone, skeletal attachment, total joint replacements, dental implants, percutaneous

Introduction to osseointegration

Surgical implantation of metals and ceramics has been used to restore function for individuals with diseased and compromised tissue for the past 200 years.¹ However, the success of direct skeletal attachment with metal substrates remained limited until Per-Ingvar Brånemark discovered the integration potential between titanium and bone.² Brånemark and his coworkers coined the term “osseointegration” (OI) to describe the ability of titanium to form a mechanical and functional interconnection with osseous tissue without the formation of interpositioned connective tissue.³ The definition of OI has continued to evolve over the years given the advancement in imaging and microscopic tools available for assessing the bone–implant interface (Table 1). Current descriptions of OI include the need of the periprosthetic bone to resist shear and tensile forces⁴ and to be within 50 µm distance from the implant surface to host bone to prevent fibrous tissue attachment.⁵

Since the initial scientific discovery by Brånemark and his colleagues, fixation of metallic and nonmetallic implants to bone has increased exponentially in the fields of dentistry and orthopedics. OI has been used as a means to fix dental implants, bone-anchored hearing aids, spinal fusion implants, and endo-exo prostheses. Clinical follow up of oral, craniofacial, and cementless total joint replacements (TJR) has reported long-term clinical success rates with high implant survivorship.^{6–17} The principle factors for achieving direct skeletal fixation have been reported to include: the implant surface properties; quality of the host bone; surgical site preparation; loading conditions; implant design; and preventing initial and chronic infections. These factors are reported within this review, with the goal of improving the current understanding of OI and spurring future innovation in this field.

Correspondence: Brad M Isaacson
Tel +1 610 772 7252
Email brad.isaacson.ctr@usuhs.edu

Table I Advantages and disadvantages of various testing modalities

Testing modality	Advantage	Disadvantage	References
Light microscopy	Inexpensive technique	Does not provide sufficient detail at the interfacial zone because the resolution capacity is only 0.1 mm	143
Microcomputed tomography (μ -CT)	Provides three-dimensional images of the bone–implant construct	Image artifacts occur due to the opaque nature of the titanium-based implant	144–148
Resonance frequency	A nondestructive technique shown to correlate with mechanical removal forces and bone ingrowth or ongrowth	Implant stability quotient values do not provide sufficient detail of host bone–implant integration	149–154
Backscatter electron imaging	High resolution	Expensive technique	155,156

Bone biology and osseointegration

The implant surface

Various metals, ceramics, and biostable polymers have been used to achieve OI. The major metal types have included: cobalt chromium,^{18–20} tantalum,²¹ stainless steel,^{19,20,22} zirconium,^{23,24} and commercial pure titanium and its alloys.^{19,20,22} However, titanium has been widely advocated as the most biocompatible material for promoting OI, due to its excellent mechanical properties,²⁵ resistance to corrosion,^{25,26} and its ability to develop an oxide layer on the surface (comprised of a dioxide chemical structure, TiO_2).^{27,28} Most interestingly, this oxide layer thickness has been noted to be dynamic, ranging between 1,000–2,000 Å at 7 years postoperative follow up – much higher than the initial measurement of 60–100 Å reported at the time of implantation.^{4,21} The ability for bone to both mechanically and chemically bind to the surface of titanium has been known to facilitate durable OI and long-term implant survivorship (Figure 1).

Roughness, porosity, topography, and surface energy all contribute to the host response to a titanium implant placed in apposition with cortical and/or cancellous bone.^{29,30} While a complete review of each of these topics is not within the scope of this paper, some brief generalizations regarding the material surface are worth noting. It is well observed that the implant

surface morphology directly influences osteoblast and osteoclast attachment and metabolism.³¹ Skeletal fixation is most effective when using porous implants (50–400 μm)³² with roughened surfaces, where ingrowth and interdigitation of the newly formed bone into the porous structure stabilizes the interface (Figure 2). As stated by Boyan et al, implant surfaces should have a 4–7 μm layer of roughness to ensure proper osteoblast cuboid morphology,³³ an essential characteristic for assuring OI. Osteoblasts seated on roughened surfaces have demonstrated increased proliferation, and previous in vivo animal models have reported that the textured surfaces required higher removal torques compared with smooth controls.²⁹

The implant surface is a key factor in direct skeletal fixation, with implant survivorship dependent upon the specific device design and anatomical location for OI. Given the differences in mechanical loading conditions, vascular integrity, host bone quality (bone mineral density [BMD] and bone mineral content [BMC]), and bone type (cortical vs cancellous), surface properties may in future be tailor-made for each unique application (Figure 3). While in general, smooth implants do not have a microtexture conducive for osteoconduction, Balshe et al noted, when comparing 2,182 smooth-surface dental implants and 2,425 roughened implants postoperatively, that survival rates were 94.0% and

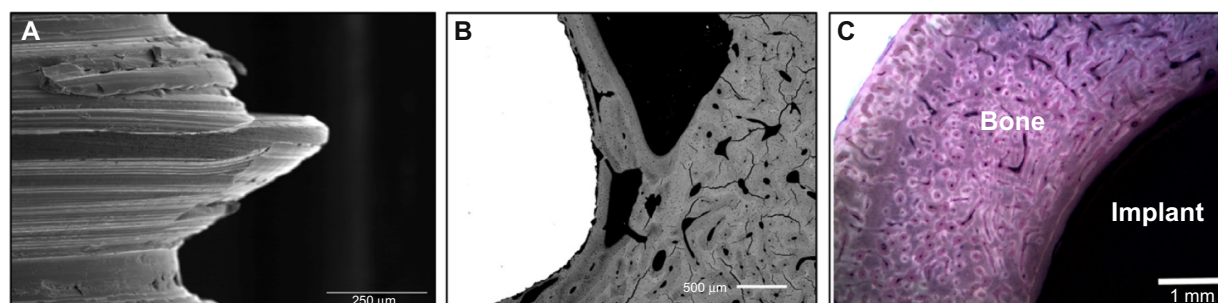

Figure 1 (A) Representative scanning electron microscope image demonstrating high resolution along the screw threads of an implant used for osseointegration. (B) BSE micrograph of bone–implant cross section, clearly depicting the bone on-growth (gray) onto the implant (white) within 50 μm . (C) Bone–implant cross-section stained with Sanderson's Rapid Bone Stain™ and counter stained with acid fuchsin, showing bone and implant interconnection.

Note: Sanderson's Rapid Bone Stain™ (Surgipath Medical Industries, Richmond, IL, USA).

Abbreviation: BSE, back-scattering electron.

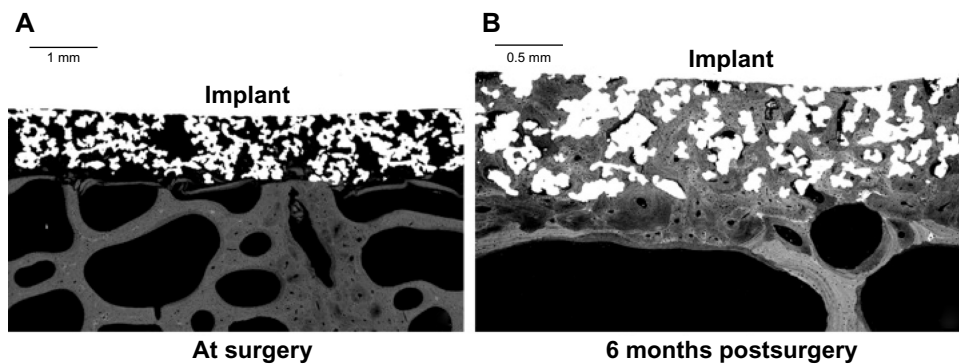

Figure 2 A representative set of BSE micrographs showing the ingrowth and interdigitation of new bone tissue into the porous, coated region at 6 months postsurgery (**B**) compared with time 0 (at surgery), when the implant was placed in close apposition with the host bone (**A**). The image shows porous coating (white), bone (gray), and marrow cellular components (black).

Abbreviation: BSE, back-scattering electron.

94.5%, respectively.³⁴ However, Balshe et al reported that the implant length and anatomic location were significant predictors for smooth implant failure³⁴ and that surface properties may be overridden when implants were placed at a sufficient depth within the osseous tissue. Pak et al³⁵ supported the potential for smooth implant attachment and noted, in their histomorphometric studies of dental implants with three separate surface treatments (commercially pure titanium, tricalcium phosphate, and anodic corrosion), that there were no differences in bone–implant contact or localized bone volume density at 3 and 6 weeks, respectively, thereby signifying the importance of proper implant “fit and fill.”

Quality of the host bone

Biological fixation between a titanium implant and host bone depends upon the quality and architecture of the supporting bone used in the OI procedure.³⁶ The human skeleton is com-

prised of approximately 80% cortical bone and 20% cancellous bone; however, the ratio between these bone types varies greatly between anatomical locations. For instance, the cortical to cancellous bone ratio of the vertebra is 25:75, compared with 50:50 in the femoral head and 95:5 in the radial diaphysis.³⁷ Given that cortical bone is typically less metabolically active than trabecular bone,³⁷ the placement of an orthopedic implant is critical for long-term success. Also, bone formation at the periprosthetic interface has shown to be a slow but a dynamic and tightly coupled process³⁸ coordinated between cells,³⁹ hormones,⁴⁰ and enzymes.³⁸ Modeling and remodeling of bone tissue around an OI implant results from complex chemical interactions and mechanical stimuli.

It has been largely accepted that bone adapts to mechanical loads in accordance with Wolff’s law.⁴¹ The functional adaption of bone, most studied in the proximal femur, demonstrates the unique ability of bone to alter its trabecular orientation as a result of loading conditions.⁴² Bone biologist, Harold Frost also described the transformation of bone as a strain-driven event.⁴³ Frost hypothesized that a “minimal effective strain” was required to maintain bone architecture⁴³ and that physiologic bone strains rarely exceeded 3% in vivo.⁴⁴ In the absence of the minimum effective strain, bone volume will be reduced (as was the case with early astronauts who went into space). Moreover, loss of crestal bone may also result from highly localized stresses that induce microfractures. Thus, in order to maintain a healthy host bone volume and to preserve bone tissue, dental and orthopedic implants should permit adequate mechanical stimulation to the surrounding skeletal tissue.

A complete review of bone biology and the mechanical effects on bone formation has been reported in the literature previously.^{45,46} However, it should be noted that both BMC and BMD significantly impact the durability of OI by altering cell proliferation and protein synthesis.⁴⁷ Minor increases in

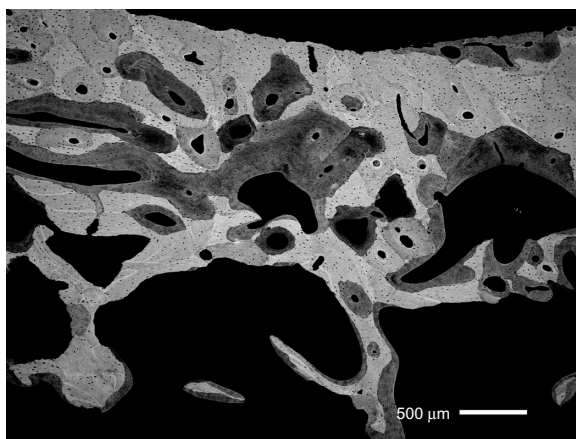

Figure 3 BSE micrograph demonstrating the wide range in bone mineralization levels during remodeling.

Abbreviation: BSE, back-scattering electron.

bone mineralization exponentially increase the modulus of elasticity of bone^{48,49} and subsequently, the durability of the bone–implant construct. However, there is a known inverse relationship between bone stiffness and fracture toughness, so minor decreases in BMC may allow the host bone to absorb higher energy prior to deformation.⁴⁹ This balance in BMC may affect the longevity of OI implant survivorship, as highly mineralized bones may fracture due to their inability to absorb the kinetic energy⁴⁹ – which may occur from an abrupt fall, to a patient with an OI implant.

In the case of OI within long bones, cortical bone porosity ranges between 5%–10% in skeletally mature individuals, while the porosity of cancellous bone varies between 50%–95%.³⁹ The increased pore space of cancellous bone results in an approximate three- to eightfold reduced bone density compared with cortical bone⁴⁴ and explains the 30-fold reduction in strength and stiffness between the two bone types.⁴⁴ Aside from the biomechanical advantage of cortical bone, Charnley also noted that cancellous bone does not have a periosteum along the surface of the trabeculae,⁵⁰ thus contributing to one of the known metabolic differences between cortical and cancellous bone remodeling.^{5,51,52} Moreover, cancellous bone heals in an appositional manner, with very little callus formation (<1%), which significantly differs from the healing patterns/cascades of fractured cortical bone; this would affect bone remodeling if accidental trauma occurred to the site where an osseointegrated implant was placed.

Surgical site preparation/implant stability

While proper instrumentation and operative techniques help to minimize disturbance to the localized vascular network during OI procedures, uncontrolled thermal or mechanical factors (reaming, rasping, or drilling) used to ensure proper implant “fit and fill” or fixation may damage the host bone’s ability to remodel.^{53,54} Insertion of an orthopedic implant into the host bone results in a localized region of necrotic tissue.⁵⁵ While it has been generally agreed upon that this amount of necrotic bone should be reduced during the initial implantation, Albrektsson et al have speculated that a minor region of dead bone may act as an early implant stabilizer during the preliminary phase of bone remodeling²¹ and may even be beneficial for anchoring osseointegrated implants *in situ*. In order to prevent premature implant failure, primary implant stability must occur immediately⁵⁶ to eliminate micromotion at the bone–implant site⁵⁷ and to also prevent fibrous tissue formation.⁵⁸ Gaps in excess of 50–150 μm between the implant surface texture and host bone may lead to fibrous tissue without skeletal attachment.^{5,59,60}

To improve the likelihood for dental implant survivorship, novel techniques have been developed that use computed tomography scans from the patient’s mouth, and computer-aided design.⁶¹ Advanced implant planning in a virtual environment may improve the accuracy of dental implant fabrication and provide patient-specific replicas for surgery. In fact, a study performed by Valente et al, using computer-aided oral surgery in a series of 25 patients resulted in a 96% implant survivorship, with mean deviations being less than 2 mm in any direction⁶² – thereby demonstrating the usefulness of this technique for positioning and for selecting an appropriate implant size.

Trauma to the host bone tissue during surgery may also accelerate local bone turnover.^{63–65} This has been termed the “regional acceleratory phenomenon” (RAP), which was first defined by Frost, using noxious stimuli, and then by Bloebaum et al.^{64,66,67} The RAP may occur for two reasons: the first being that placement of an intramedullary OI implant alters the dynamic strains to the host bone tissue. Depending on the “fit and fill,” the implant may result in high concentrations of localized stress or “stress shielding,”^{66,68,69} second, the surgical procedure itself disrupts the blood supply to the endosteal wall (which results in a local tissue response to reestablish bone vascularity) – thus causing an increase in cortical bone porosity.^{70,71} This increased vascular network is optimal for bone remodeling but will impact overall strength. Knowledge of the RAP is vital for the success of OI implants. In dentistry, increasing the severity of the RAP has been reported to accelerate the rate of orthodontic tooth movement.⁷²

Loading conditions

One challenge with cementless fixation has been preventing micromotion during the early phases of healing and allowing the bone to form a strong skeletal interlock;^{21,73} if this is not achieved, a fibrous tissue interface (Figure 4) may form and prevent OI.^{74–77} As noted above, limiting the initial forces on an OI implant has been based on the principle that stress must be exerted gradually to promote firm skeletal attachment since under- or overloading may compromise the integrity of the host bone. To prevent mechanical loosening at the bone–implant construct, OI procedures for dental applications initially have required periods of restricted load-bearing, to avert overloading.^{78–87} However, the dental and TJR literature now indicates that immediate implant loading may not compromise the integrity of the bone–implant interface or prevent OI if micromotion is controlled with properly designed implants.^{73,80–82,86–90} However, key design elements must be

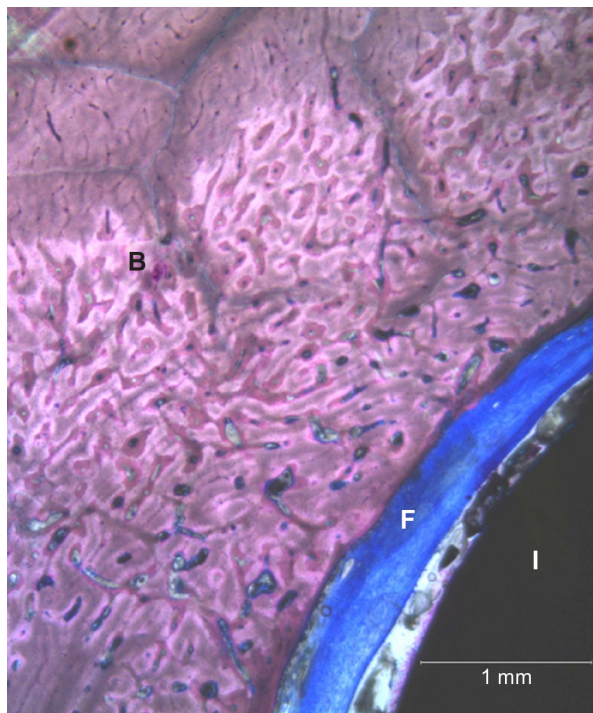

Figure 4 A representative bone-implant cross section that was stained with Sanderson's Rapid BoneStain™ showing the interpositioned fibrous capsule (F) between the implant (I) and the host bone tissue (B).

Note: Sanderson's Rapid Bone Stain™ (Surgipath Medical Industries, Richmond, IL, USA).

considered and include the implant neck design, screw shape, abutment design, etc during the oral implant design.

Most importantly, a delayed weight-bearing protocol deviates from the TJR paradigm, in which patients with total knee arthroplasty (TKA) or total hip arthroplasty (THA)

bear loads within hours of the procedure. Literature further indicates that immediate load-bearing may occur without compromising skeletal attachment.^{91,92} Implant-retrieval studies have further demonstrated that early load-bearing may be permitted if careful operative protocols and implant designs with optimal porous coatings are used.^{52,76,77}

Since the time when delayed loading for dental and orthopedic implants was first introduced, several authors have evaluated immediate loading and found high success rates that are comparable with or better than short-term protocols that require a “nondisturbed healing period.”^{93–97} Degidi and Piattelli studied the clinical prognosis of 646 immediately loaded dental implants placed in 152 patients and found only six failure cases within the first 6-month period.⁹⁸ Additionally, recent studies by Jeyapalina et al confirmed that when an immediate-loading protocol was used with percutaneous OI implants placed within the intramedullary canal, there were no signs of implant loosening postoperatively for up to 1 year.^{63,99–101} The appositional bone index, calculated at predetermined time points, demonstrated progressive bone interconnection and further validated the importance of “fit and fill” (Figure 5). These findings provide further evidence for an immediate implant loading once primary implant stability has been achieved.

Implant design

Novel designs for orthopedic implants have recently been developed using finite element analysis as a prerequisite. Hansson^{102,103} used computational modeling and finite element analysis of the femoral neck to reduce the peak

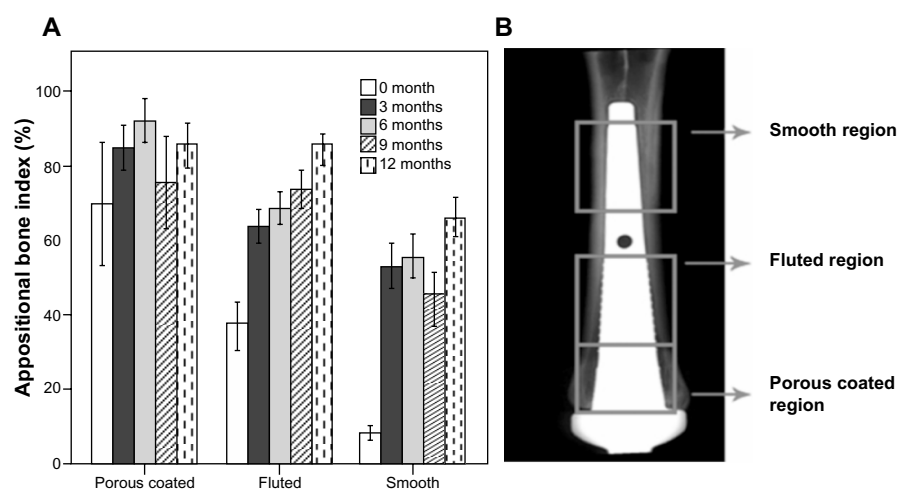

Figure 5 (A) ABI values at the time of the surgery (time 0) and at 3, 6, 9, and 12 months postsurgery. Data was obtained from a translational animal model, where sheep were implanted with a percutaneous OI implant in their fused right metacarpal III, IV bone. Statistically significant differences were found, between time 0 and all other time points, of fluted and smooth regions. **(B)** A radiographic image of the intramedullary implant, schematically showing the regions used for the ABI measurements.

Notes: ABI values are expressed as %. The error bars indicate 95% CI ($P < 0.05$).

Abbreviations: ABI, average appositional bone index; CI, confidence interval; OI, osseointegration.

interfacial shear forces and promote axial load transfer over a greater area of peri-implant bone interfaces. Furthermore, tapered implants using this design approach and microtextured surface features, such as a porous coating, may provide more effective force dissipation over a greater bone volume – thus improving the likelihood of successful OI.¹² For instance, follow up studies of the Zweymüller® hip implant system (Zimmer Holdings, Inc., Warsaw, IN, USA) have demonstrated no stem revisions and exceptionally high implant survivorship using a tapered design.^{104,105}

Preventing and treating initial and delayed infections

Although most of the OI procedures performed in controlled sterile clinical settings are successful, implant failures have been reported and may require revision surgery. The three primary reasons for OI implant revisions are due to 1) osteolysis and related aseptic implant loosening; 2) mechanical failures due to lack of OI; and/or 3) infection.^{106,107} A discussion of infection is as follows.

Total joint replacement

Implant-related infection is one of the challenging obstacles to THA and TKA. It has been reported that 0.8%–1.9% of TKAs and 0.3%–1.7% of primary THAs fail due to infection, aseptic loosening, dislocation, or fracture.¹⁰⁸ In the case of infection, the most common conventional therapy is antibiotics. However, if antibiotic therapies are unsuccessful, then the implant is often removed and reimplanted in a revision surgery. However during the revision surgery, the risk of infection is increased and has been reported to be as high as 10%¹⁰⁹ (this is because the dermal barrier is broken once more, allowing bacteria to reach the surgical site). In some instances the pathogen may include methicillin-resistant *Staphylococcus aureus*, which has high patient morbidity and mortality. One study by Mortazavi et al noted that 57% of the staphylococcal organisms cultured following deep infections after revision TKA were methicillin-resistant.¹¹⁰ Further compounding this problem, these bacteria may establish biofilms (sessile communities), which are difficult to eradicate with conventional antibiotic therapy.^{111,112} Since most chronic infections are attributed to biofilms, reoccurring deep tissue infection that cannot be managed by antibiotic therapy may require removal of all infected, devitalized, and foreign materials including the arthroplasty components. Often, the biofilm-forming bacteria may readhere to the implant if they are still present within the surrounding tissue. Therefore, in order for OI between the implant and host tissue to be successful, the revised implant must be placed in a sterile environment. To ensure sterility of the site, a two-stage

reconstruction surgery is often considered, with local and systemic antibiotic treatments used in between the surgeries for cementless fixation.^{113–115}

Dental OI implants

Bacterial colonization on dental implants may not lead to ultimate implant failure; however, prolonged exposures may generate host tissue inflammatory reactions, which slow OI progression. There are two major types of dental implant infection: peri-implant mucositis and peri-implantitis.¹¹⁶ While peri-implant mucositis is defined as a reversible inflammatory reaction in soft tissues surrounding an OI dental implant, peri-implantitis is considered to be an inflammatory reaction with the loss of supporting bone surrounding an implant.^{116,117} Pontoriero et al studied the clinical and microbiological response to the development of experimental gingivitis and experimental peri-implant mucositis and concluded that there were no significant differences found between them.¹¹⁸ The treatment option for peri-implant mucositis largely is based upon the management of plaque control, where surface debridement constitutes the basic element for treatment.

Peri-implantitis has an overall incidence rate of 12%–43%.¹¹⁹ If the early stages of peri-implantitis persist, implant–bone integration may be compromised, and subsequently, the implant will be lost. Presently, no single pathogen has been closely associated with infection of any implant system;¹²⁰ however, the microbial floras of failing implants have been associated with the pathogens of periodontitis.¹²⁰ Several reports cited that these implants were colonized with putative periodontal pathogens, including *Peptostreptococcus micros*, *Fusobacterium* spp., enteric gram-negative rods, and yeast.^{120–123} Moreover, the frequency of peri-implantitis in patients with a history of periodontitis has been reported to be four- to fivefold higher than that of individuals with no histology of periodontitis,¹²⁴ thereby indicating a closer tie between both types of infections. A review of the treatment used for peri-implantitis has revealed that surgical removal of the lesion followed by cleaning of the affected implant with hydrogen peroxide, chlorhexidine, citric acid, tetracycline, lasers, etc, and a systemic antibiotic therapy are effective methods.^{120,122,125–128}

Craniofacial OI implants

Given the reduced number of craniofacial implants performed annually, less data is available for scrutinizing bacterial colonization on these implants. However, clinical studies on the skin penetrating abutments in the temporal region show that infections are rare. As reported by Albrektsson et al, 96% of the cases of craniofacial implant had minimal

to no skin irritation.¹²⁹ When infections have occurred, they have often been mitigated by proper implant site hygiene. Topical applications of antibiotics have been used to control superficial infection, if present.

Percutaneous OI implants

Although over 200 percutaneous OI prostheses have been fit to European patients with limb loss,^{130–132} there have been limited published reports on infection outcomes.^{130,133–136} When an infection signal is present, these have been frequently treated with topical/systemic antibiotic treatment and cleaning of the device abutment. However, with deep infections, device removal becomes almost necessary. The clinical resolution of deep infections for these OI prosthetic systems resembles that of the two-stage treatment protocol used in TJR surgeries, where, the first-stage is the removal of the infected endoprosthetic components and insertion of temporary spacer with antibiotic treatment, followed by a second-stage operation to insert a new implant system.¹³⁰

Although Gunterberg et al reported 75% superficial and 37.5% deep infections in his earlier patient population of 16 individuals,¹³⁴ their infection rate decreased to 37% and 18%, respectively over a 3-year study period after a standardized treatment protocol was introduced in 1999.¹³³ The suspected pathogens in these cases were reported to be *S. aureus*, coagulase-negative *Staphylococcus* spp., *Enterococcus faecalis*, and *Escherichia coli*.¹³³ The reported rate was also in agreement with the UK experience of the Brånemark OI system, which had deep infection rate of approximately 18% and in some cases, required implant removal.¹³⁷ In spite of the significant improvements – such as surgical techniques, implant design, material selection, and implant exit site hygiene – infection still remains a concern with this implant system. Bragdon et al reported approximately one infection per 2 patient-years with the OPRA (Osseointegrated Prostheses for the Rehabilitation of Amputees) implant system (Integrum AB, Mölndal, Sweden).¹³⁸

A publication by Juhnke et al from Lübeck, Germany appears promising.¹³⁶ After initially having a high frequency of stomal-associated infections and revision surgery (70%), this team reduced infections to 0% in their final design iteration.¹³⁶ The researchers reported that the best infection prevention strategy is daily cleansing of the skin/implant stoma with water and a mild soap and gentle debridement of the detritus and biofilm from the interface using a shaving brush. Finally, the data from an ongoing UK clinical trial led by Dr. Blunn indicated a successful skin-to-implant integration when HA coating is used.¹³¹ A recent personal communication with this group revealed a great clinical success of this implant type in 15 transfemoral amputees. One of these

amputees has already climbed mount Kilimanjaro with his percutaneous OI device.

Conclusion

Titanium and its alloys have been used in orthopedic and dental applications for the past 200 years and have significantly improved functionality for patients. While novel surface treatments continue to be developed, the basic bone healing principles still remain pertinent for OI and skeletal attachment. The initial attachment at the bone–implant construct is a vital prerequisite for successful OI. Durable biological fixation relies heavily on implant design and sizing in order to limit micromotion. The long-term implant survivorship varies based on the anatomical location and mechanical loading conditions.

In order to achieve durable implant–bone contact, adequate implant surface characteristics (roughness, porosity, depth of pores, etc)³² must be carefully designed to achieve skeletal fixation. Excessive micromotion between the implant and host bone will not have the structural integrity needed to withstand the dynamic shear/tensile/compressive forces occurring with load-bearing during ambulation.¹³⁹ While initial implant fixation is required to prevent micromotion and fibrous encapsulation,^{5,29,59,74,79,82,140–142} the long-term success of OI implants requires firm skeletal attachment, which may take up to 3 to 9 months postoperatively in human cancellous bone.⁷⁹ Immediate full load-bearing in the postoperative period has several benefits, including a shorter hospital stay, lower hospitalization cost, and an earlier return to daily living.

Acknowledgments

This material is based upon work supported by the United States Department of the Army under Award Numbers W81XWH-12-2-0017 to the Henry M Jackson Foundation for the Advancement of Military Medicine, Inc. for Heterotopic Ossification, and NF90UG to the Henry M Jackson Foundation in support of the Uniformed Services University of Health Sciences' Center for Rehabilitation Science Research. Additional support is provided by the University of Utah School of Medicine, and the US Department of Defense, Peer Reviewed Medical Research Program (Grant PR054520).

Disclosure

The authors report no conflicts of interest in this work.

References

1. Williams DL, Isaacson BM. The 5 Hallmarks of Biomaterials Success: An Emphasis on Orthopaedics. *Adv Biosci Biotechnol*. 2014;5: 283–293.
2. Brånemark PI. Vital microscopy of bone marrow in rabbit. *Scand J Clin Lab Invest*. 1959;11 Supp 38:S1–S82.

3. Brånemark PI, Hansson BO, Adell R, et al. Osseointegrated implants in the treatment of the edentulous jaw. Experience from a 10-year period. *Scand J Plast Reconstr Surg Suppl.* 1977;16:1–132.
4. Albrektsson T, Albrektsson B. Osseointegration of bone implants. A review of an alternative mode of fixation. *Acta Orthop Scand.* 1987;58(5):567–577.
5. Bloebaum RD, Bachus KN, Momberger NG, Hofmann AA. Mineral apposition rates of human cancellous bone at the interface of porous coated implants. *J Biomed Mater Res.* 1994;28(5):537–544.
6. Brånemark PI, Gröndahl K, Worthington P. *Osseointegration and Autogenous Onlay Bone Grafts: Reconstruction of the Edentulous Atrophic Maxilla.* Hanover Park, IL: Quintessence Publishing Co, Inc.; 2001.
7. Brånemark PI, de Oliveira MF, editors. *Craniofacial Prostheses: Anaplastology and Osseointegration.* Hanover Park, IL: Quintessence Publishing Co, Inc.; 1997.
8. Brånemark P-I, Rydevik BL, Skalak R, editors. *Osseointegration in Skeletal Reconstruction and Joint Replacement: Proceedings of the Second International Workshop on Osseointegration in Skeletal Reconstruction and Joint Replacement, Rancho Santa Fe, CA, October 27–29, 1994.* Hanover Park, IL: Quintessence Publishing Co, Inc.; 1997.
9. Brånemark PI, Tolman DE, editors. *Osseointegration in Craniofacial Reconstruction.* Hanover Park, IL: Quintessence Publishing Co, Inc.; 1998.
10. Brånemark P-I, Chien S, Grondahl H-G, Robinson K, editors. *The Osseointegration book: from Calvarium to Calcaneus.* Hanover Park, IL: Quintessence Publishing Co, Inc.; 2005.
11. Worthington P, Brånemark PI. *Advanced Osseointegration Surgery: Applications in the Maxillofacial Region.* Hanover Park, IL: Quintessence Publishing Co, Inc.; 1992.
12. Ellingsen JE, Lyngstadaas SP. *Bio-Implant Interface: Improving Biomaterials and Tissue Reactions.* Boca Raton, FL, London: CRC Press, Inc.; 2003.
13. Jokstad A, editor. *Osseointegration and Dental Implants.* Hoboken, NJ: Wiley-Blackwell; 2009.
14. Zarb GA, Albrektsson T, Baker G, Eckert SE, Stanford C, Tarnow DP, et al, editors. *Osseointegration: On Continuing Synergies in Surgery, Prosthodontics, and Biomaterials.* Hanover Park, IL: Quintessence Publishing Co, Inc.; 2008.
15. Granström G. Craniofacial osseointegration. *Oral Dis.* 2007;13(3):261–269.
16. Gumieiro EH, Dib LL, Jahn RS, et al. Bone-anchored titanium implants for auricular rehabilitation: case report and review of literature. *Sao Paulo Med J.* 2009;127(3):160–165.
17. Goodman SB, Gómez Barrera E, Takagi M, Konttinen YT. Biocompatibility of total joint replacements: A review. *J Biomed Mater Res A.* 2009;90(2):603–618.
18. Heath JC, Freeman MA, Swanson SA. Carcinogenic properties of wear particles from prostheses made in cobalt-chromium alloy. *Lancet.* 1971;1(7699):564–566.
19. Rae T. The haemolytic action of particulate metals (Cd, Cr, Co, Fe, Mo, Ni, Ta, Ti, Zn, Co-Cr alloy). *J Pathol.* 1978;125(2):81–89.
20. Rae T. The toxicity of metals used in orthopaedic prostheses. An experimental study using cultured human synovial fibroblasts. *J Bone Joint Surg Br.* 1981;63-B(3):435–440.
21. Albrektsson T, Brånemark PI, Hansson HA, Lindström J. Osseointegrated titanium implants. Requirements for ensuring a long-lasting, direct bone-to-implant anchorage in man. *Acta Orthop Scand.* 1981;52(2):155–170.
22. Rae T. Comparative laboratory studies on the production of soluble and particulate metal by total joint prostheses. *Arch Orthop Trauma Surg.* 1979;95(1–2):71–79.
23. Deppe R, Zipprich H, Ommerborn M, et al. Osseointegration of zirconia implants compared with titanium: an in vivo study. *Head Face Med.* 2008;4:30.
24. Thomsen P, Larsson C, Ericson LE, Sennery L, Lausmaa J, Kasemo B. Structure of the interface between rabbit cortical bone and implants of gold, zirconium and titanium. *J Mater Sci Mater Med.* 1997;8(11):653–665.
25. Agins HJ, Alcock NW, Bansal M, et al. Metallic wear in failed titanium-alloy total hip replacements. A histological and quantitative analysis. *J Bone Joint Surg Am.* 1988;70(3):347–356.
26. Tummeler HP, Thull R, Schaldach M. The mechanism of repassivation and the concentration of corrosion products shown on TiALV. Proceedings of the World Congress on Medical Physics and Biomedical Engineering, 13th International Conference on Medical and Biological Engineering, and 6th International Conference on Medical Physics; September 5–11, 1982; Hamburg, Germany.
27. Aaron RK, Herr HM, Ciombor DM, et al. Horizons in prosthesis development for the restoration of limb function. *J Am Acad Orthop Surg.* 2006;14(10 Spec No):S198–S204.
28. Palmquist A, Omar OM, Esposito M, Lausmaa J, Thomsen P. Titanium oral implants: surface characteristics, interface biology and clinical outcome. *J R Soc Interface.* 2010;7 Suppl 5:S515–S527.
29. Kieswetter K, Schwartz Z, Dean DD, Boyan BD. The role of implant surface characteristics in the healing of bone. *Crit Rev Oral Biol Med.* 1996;7(4):329–345.
30. Meyer AE, Baier RE, Natiella JR, Meenaghan MA. Investigation of tissue/implant interactions during the first two hours of implantation. *J Oral Implantol.* 1988;14(3):363–379.
31. Novaes AB, de Souza SL, de Barros RR, Pereira KK, Iezzi G, Piattelli A. Influence of implant surfaces on osseointegration. *Braz Dent J.* 2010;21(6):471–481.
32. Bobyn JD, Pilliar RM, Cameron HU, Weatherly GC. The optimum pore size for the fixation of porous-surfaced metal implants by the ingrowth of bone. *Clin Orthop Relat Res.* 1980;(150):263–270.
33. Boyan BD, Lohmann CH, Dean DD, Sylvia VL, Cochran DL, Schwartz Z. Mechanisms involved in osteoblast response to implant surface morphology. *Annu Rev Mater Res.* 2001;31:357–371.
34. Balshe AA, Assad DA, Eckert SE, Koka S, Weaver AL. A retrospective study of the survival of smooth- and rough-surface dental implants. *Int J Oral Maxillofac Implants.* 2009;24(6):1113–1118.
35. Pak HS, Yeo IS, Yang JH. A histomorphometric study of dental implants with different surface characteristics. *J Adv Prosthodont.* 2010;2(4):142–147.
36. Ritman EL, Bolander ME, Fitzpatrick LA, Turner RT. Micro-CT imaging of structure-to-function relationship of bone microstructure and associated vascular involvement. *Technol Health Care.* 1998;6(5–6):403–412.
37. Clarke B. Normal bone anatomy and physiology. *Clin J Am Soc Nephrol.* 2008;3 Suppl 3:S131–S139.
38. Sela J, Gross UM, Kohavi D, et al. Primary mineralization at the surfaces of implants. *Crit Rev Oral Biol Med.* 2000;11(4):423–436.
39. Behari J. Elements of bone biophysics. In: Behari J. *Biophysical Bone Behaviour: Principles and Applications.* Chichester: John Wiley & Sons, Ltd; 2009:1–52.
40. Ross FP, Christiano AM. Nothing but skin and bone. *J Clin Invest.* 2006;116(5):1140–1149.
41. Wolff J. *Das Gesetz der Transformation der Knochen, Hirschwald [The Law of Bone Remodeling].* Berlin: Springer-Verlag; 1892. German.
42. Skedros JG, Baucom SL. Mathematical analysis of trabecular ‘trajectories’ in apparent trajectorial structures: the unfortunate historical emphasis on the human proximal femur. *J Theor Biol.* 2007;244(1):15–45.
43. Frost HM. Mechanical determinants of bone modeling. *Metab Bone Dis Rel Res.* 1982;4(4):217–229.
44. Currey JD. The mechanical properties of bone. *Clin Orthop Relat Res.* 1970;(73):210–231.
45. Isaacson BM, Bloebaum RD. Bone bioelectricity: what have we learned in the past 160 years? *J Biomed Mater Res A.* 2010;95(4):1270–1279.
46. Buckwalter JA, Glimcher MJ, Cooper RR, Recker R. Bone biology. *J Bone Joint Surg.* 1995;77:1276–1289.
47. Dimitriou R, Babis GC. Biomaterial osseointegration enhancement with biophysical stimulation. *J Musculoskelet Neuronal Interact.* 2007;7(3):253–265.

48. Currey JD. Mechanical properties of bone tissues with greatly differing functions. *J Biomech.* 1979;12(4):313–319.
49. Currey JD. Effects of differences in mineralization on the mechanical properties of bone. *Philos Trans R Soc Lond B Biol Sci.* 1984;304(1121): 509–518.
50. Charnley J. Anchorage of the femoral head prosthesis to the shaft of the femur. *J Bone Joint Surg Br.* 1960;42-B:28–30.
51. Parfitt AM. Misconceptions (2): turnover is always higher in cancellous than in cortical bone. *Bone.* 2002;30(6):807–809.
52. Bloebaum RD, Bachus KN, Jensen JW, Hofmann AA. Postmortem analysis of consecutively retrieved asymmetric porous-coated tibial components. *J Arthroplasty.* 1997;12(8):920–929.
53. Eriksson AR, Albrektsson T. Temperature threshold levels for heat-induced bone tissue injury: a vital-microscopic study in the rabbit. *J Prosthet Dent.* 1983;50(1):101–107.
54. Rafel SS. Temperature changes during high-speed drilling on bone. *J Oral Surg Anesth Hosp Dent Serv.* 1962;20:475–477.
55. Ling RS. Observations on the fixation of implants to the bony skeleton. *Clin Orthop Relat Res.* 1986;(210):80–96.
56. Abrahamsson I, Linder E, Lang NP. Implant stability in relation to osseointegration: an experimental study in the Labrador dog. *Clin Oral Implants Res.* 2009;20(3):313–318.
57. Collier JP, Mayor MB, Chae JC, Surprenant VA, Surprenant HP, Dauphinais LA. Macroscopic and microscopic evidence of prosthetic fixation with porous-coated materials. *Clin Orthop Relat Res.* 1988;(235):173–180.
58. Bobyn JD, Cameron HU, Abdulla D, Pilliar RM, Weatherly GC. Biologic fixation and bone modeling with an unconstrained canine total knee prosthesis. *Clin Orthop Relat Res.* 1982;(166):301–312.
59. Pilliar RM, Lee JM, Maniopoulos C. Observations on the effect of movement on bone ingrowth into porous-surfaced implants. *Clin Orthop Relat Res.* 1986;(208):108–113.
60. Søballe K, Hansen ES, Brockstedt-Rasmussen H, Bünger C. Hydroxyapatite coating converts fibrous tissue to bone around loaded implants. *J Bone Joint Surg Br.* 1993;75(2):270–278.
61. Cantoni T, Giovanni P. Implant treatment planning in fresh extraction sockets: use of a novel radiographic guide and CAD/CAM technology. *Quintessence Int.* 2009;40(9):773–781.
62. Valente F, Schirotti G, Sbrenna A. Accuracy of computer-aided oral implant surgery: a clinical and radiographic study. *Int J Oral Maxillofac Implants.* 2009;24(2):234–242.
63. Jeyapalina S, Beck JP, Bachus KN, Bloebaum RD. Cortical bone response to the presence of load-bearing percutaneous osseointegrated prostheses. *Anat Rec (Hoboken).* 2012;295(9):1437–1445.
64. Bloebaum RD, Willie BM, Mitchell BS, Hofmann AA. Relationship between bone ingrowth, mineral apposition rate, and osteoblast activity. *J Biomed Mater Res A.* 2007;81(2):505–514.
65. Irish J, Viridi AS, Sena K, McNulty MA, Sumner DR. Implant placement increases bone remodeling transiently in a rat model. *J Orthop Res.* 2013;31(5):800–806.
66. Frost HM. Perspectives on artificial joint design. *J Long Term Eff Med Implants.* 1992;2(1):9–35.
67. Frost HM. The Utah paradigm of skeletal physiology: an overview of its insights for bone, cartilage and collagenous tissue organs. *J Bone Miner Metab.* 2000;18(6):305–316.
68. HM. A determinant of bone architecture. The minimum effective strain. *Clin Orthop Relat Res.* 1983(175):286–292.
69. Frost HM. The regional acceleratory phenomenon: a review. *Henry Ford Hosp Med J.* 1983;31(1):3–9.
70. Bourne GH, editor. *The Biochemistry and Physiology of Bone.* 2nd ed. New York, NY; London: Academic Press; 1972.
71. Rhinelander FW. The normal circulation of bone and its response to surgical intervention. *J Biomed Mater Res.* 1974;8(1):87–90.
72. Cohen G, Campbell PM, Rossouw PE, Buschang PH. Effects of increased surgical trauma on rates of tooth movement and apical root resorption in foxhound dogs. *Orthod Craniofac Res.* 2010;13(3): 179–190.
73. Meyer U, Joos U, Mythili J, et al. Ultrastructural characterization of the implant/bone interface of immediately loaded dental implants. *Biomaterials.* 2004;25(10):1959–1967.
74. Bloebaum RD, Bachus KN, Rubman MH, Dorr LD. Postmortem comparative analysis of titanium and hydroxyapatite porous-coated femoral implants retrieved from the same patient. A case study. *J Arthroplasty.* 1993;8(2):203–211.
75. Hofmann AA, Bachus KN, Bloebaum RD. Comparative study of human cancellous bone remodeling to titanium and hydroxyapatite-coated implants. *J Arthroplasty.* 1993;8(2):157–166.
76. Bloebaum RD, Mihalopoulos NL, Jensen JW, Dorr LD. Postmortem analysis of bone growth into porous-coated acetabular components. *J Bone Joint Surg Am.* 1997;79(7):1013–1022.
77. Bloebaum RD, Bachus KN, Jensen JW, Scott DF, Hofmann AA. Porous-coated metal-backed patellar components in total knee replacement. A post-mortem retrieval analysis. *J Bone Joint Surg Am.* 1998;80(4):518–528.
78. Hagberg K, Brånemark R. Consequences of non-vascular trans-femoral amputation: a survey of quality of life, prosthetic use and problems. *Prosthet Orthot Int.* 2001;25(3):186–194.
79. Hofmann AA, Bloebaum RD, Bachus KN. Progression of human bone ingrowth into porous-coated implants. Rate of bone ingrowth in humans. *Acta Orthop Scand.* 1997;68(2):161–166.
80. Slaets E, Naert I, Carmeliet G, Duyck J. Early cortical bone healing around loaded titanium implants: a histological study in the rabbit. *Clin Oral Implants Res.* 2009;20(2):126–134.
81. Duyck J, Vandamme K, Geris L, et al. The influence of micro-motion on the tissue differentiation around immediately loaded cylindrical turned titanium implants. *Arch Oral Biol.* 2006;51(1):1–9.
82. Szmukler-Moncler S, Salama H, Reingewirtz Y, Dubruille JH. Timing of loading and effect of micromotion on bone-dental implant interface: review of experimental literature. *J Biomed Mater Res.* 1998;43(2):192–203.
83. Glauser R, Sennarby L, Meredith N, et al. Resonance frequency analysis of implants subjected to immediate or early functional occlusal loading. Successful vs failing implants. *Clin Oral Implants Res.* 2004;15(4): 428–434.
84. Meredith N, Alleyne D, Cawley P. Quantitative determination of the stability of the implant-tissue interface using resonance frequency analysis. *Clin Oral Implants Res.* 1996;7(3):261–267.
85. Röser K, Johansson CB, Donath K, Albrektsson T. A new approach to demonstrate cellular activity in bone formation adjacent to implants. *J Biomed Mater Res.* 2000;51(2):280–291.
86. Nkenke E, Lehner B, Weinzierl K, et al. Bone contact, growth, and density around immediately loaded implants in the mandible of mini pigs. *Clin Oral Implants Res.* 2003;14(3):312–321.
87. Slaets E, Carmeliet G, Naert I, Duyck J. Early trabecular bone healing around titanium implants: a histologic study in rabbits. *J Periodontol.* 2007;78(3):510–517.
88. Piattelli A, Corigliano M, Scarano A, Costigliola G, Paolantonio M. Immediate loading of titanium plasma-sprayed implants: an histologic analysis in monkeys. *J Periodontol.* 1998;69(3):321–327.
89. Vandamme K, Naert I, Vander Sloten J, Puers R, Duyck J. Effect of implant surface roughness and loading on peri-implant bone formation. *J Periodontol.* 2008;79(1):150–157.
90. Peñarrocha M, Boronat A, Garcia B. Immediate loading of immediate mandibular implants with a full-arch fixed prosthesis: a preliminary study. *J Oral Maxillofac Surg.* 2009;67(6):1286–1293.
91. Hofmann AA, Evanich JD, Ferguson RP, Camargo MP. Ten- to 14-year clinical followup of the cementless Natural Knee system. *Clin Orthop Relat Res.* 2001;(388):85–94.
92. Eswaramoorthy V, Moonot P, Kalairajah Y, Biant LC, Field RE. The Metasul metal-on-metal articulation in primary total hip replacement: clinical and radiological results at ten years. *J Bone Joint Surg Br.* 2008;90(10):1278–1283.
93. Rocci A, Martignoni M, Gottlow J. Immediate loading of Brånemark System TiUnite and machined-surface implants in the posterior mandible: a randomized open-ended clinical trial. *Clin Implant Dent Relat Res.* 2003;5 Suppl 1:S57–S63.

94. Chaushu G, Chaushu S, Tzohar A, Dayan D. Immediate loading of single-tooth implants: immediate versus non-immediate implantation. A clinical report. *Int J Oral Maxillofac Implants*. 2001;16(2):267–272.
95. Ericsson I, Nilson H, Lindh T, Nilner K, Randow K. Immediate functional loading of Brånemark single tooth implants. An 18 months' clinical pilot follow-up study. *Clin Oral Implants Res*. 2000;11(1):26–33.
96. Calandriello R, Tomatis M, Vallone R, Rangert B, Gottlow J. Immediate occlusal loading of single lower molars using Brånemark System Wide-Platform TiUnite implants: an interim report of a prospective open-ended clinical multicenter study. *Clin Implant Dent Relat Res*. 2003;5 Suppl 1:S74–S80.
97. Calandriello R, Tomatis M, Rangert B. Immediate functional loading of Brånemark System implants with enhanced initial stability: a prospective 1- to 2-year clinical and radiographic study. *Clin Implant Dent Relat Res*. 2003;5 Suppl 1:S10–S20.
98. Degidi M, Piattelli A. Immediate functional and non-functional loading of dental implants: a 2- to 60-month follow-up study of 646 titanium implants. *J Periodontol*. 2003;74(2):225–241.
99. Jeyapalina S, Beck JP, Bloebaum RD, Bachus KN. Progression of Bone Ingrowth and Attachment Strength for Stability of Percutaneous Osseointegrated Prostheses. *Clin Orthop Relat Res*. Epub 2013 Nov 21.
100. Jeyapalina S, Beck JP, Bachus KN, Williams DL, Bloebaum RD. Efficacy of a porous-structured titanium subdermal barrier for preventing infection in percutaneous osseointegrated prostheses. *J Orthop Res*. 2012;30(8):1304–1311.
101. Shelton TJ, Beck JP, Bloebaum RD, Bachus KN. Percutaneous osseointegrated prostheses for amputees: Limb compensation in a 12-month ovine model. *J Biomech*. 2011;44(15):2601–2606.
102. Hansson S. The implant neck: smooth or provided with retention elements. A biomechanical approach. *Clin Oral Implants Res*. 1999;10(5):394–405.
103. Hansson S. A conical implant-abutment interface at the level of the marginal bone improves the distribution of stresses in the supporting bone. An axisymmetric finite element analysis. *Clin Oral Implants Res*. 2003;14(3):286–293.
104. Pospula W, Noor TA, Al Rowaih A. Cementless Zweymüller hip replacement: a short-term follow-up in Al Razi Hospital, Kuwait. *Med Princ Pract*. 2005;14(4):255–259.
105. Vervest TM, Anderson PG, Van Hout F, Wapstra FH, Louwerse RT, Koetsier JW. Ten to twelve-year results with the Zweymüller cementless total hip prosthesis. *J Arthroplasty*. 2005;20(3):362–368.
106. Clohisy JC, Calvert G, Tull F, McDonald D, Maloney WJ. Reasons for revision hip surgery: a retrospective review. *Clin Orthop Relat Res*. 2004;(429):188–192.
107. Fehring TK, Odum S, Griffin WL, Mason JB, Nadaud M. Early failures in total knee arthroplasty. *Clin Orthop Relat Res*. 2001;(392):315–318.
108. Del Pozo J, Patel R. Clinical practice. Infection associated with prosthetic joints. *N Engl J Med*. 2009;361(8):787–794.
109. Craig MR, Poelstra KA, Sherrell JC, Kwon MS, Belzile EL, Brown TE. A novel total knee arthroplasty infection model in rabbits. *J Orthop Res*. 2005;23(5):1100–1104.
110. Mortazavi SM, Schwarzenberger J, Austin MS, Purtill JJ, Parvizi J. Revision total knee arthroplasty infection: incidence and predictors. *Clin Orthop Relat Res*. 2010;468(8):2052–2059.
111. Williams DL, Bloebaum RD. Observing the biofilm matrix of *Staphylococcus epidermidis* ATCC 35984 grown using the CDC biofilm reactor. *Microsc Microanal*. 2010;16(2):143–152.
112. Williams DL, Woodbury KL, Haymond BS, Parker AE, Bloebaum RD. A modified CDC biofilm reactor to produce mature biofilms on the surface of peek membranes for an in vivo animal model application. *Curr Microbiol*. 2011;62(6):1657–1663.
113. Fehring TK, Calton TF, Griffin WL. Cementless fixation in 2-stage reimplantation for periprosthetic sepsis. *J Arthroplasty*. 1999;14(2):175–181.
114. Masri BA, Panagiotopoulos KP, Greidanus NV, Garbuz DS, Duncan CP. Cementless two-stage exchange arthroplasty for infection after total hip arthroplasty. *J Arthroplasty*. 2007;22(1):72–78.
115. Toulson C, Walcott-Sapp S, Hur J, et al. Treatment of infected total hip arthroplasty with a 2-stage reimplantation protocol: update on “our institution’s” experience from 1989 to 2003. *J Arthroplasty*. 2009;24(7):1051–1060.
116. Norowski PA, Bumgardner JD. Biomaterial and antibiotic strategies for peri-implantitis: a review. *J Biomed Mater Res B Appl Biomater*. 2009;88(2):530–543.
117. Albrektsson T, Isidor F. Consensus report of session IV. In: Lang NP, Karring T, editors. *Proceedings of the First European Workshop on Periodontology*. London: Quintessence Publishing Co, Inc.; 1994; 365–369.
118. Pontoriero R, Tonelli MP, Carnevale G, Mombelli A, Nyman SR, Lang NP. Experimentally induced peri-implant mucositis. A clinical study in humans. *Clin Oral Implants Res*. 1994;5(4):254–259.
119. Lindhe J, Meyle J; Group D of European Workshop on Periodontology. Peri-implant diseases: Consensus Report of the Sixth European Workshop on Periodontology. *J Clin Periodontol*. 2008;35(Suppl 8):S282–S285.
120. Pye AD, Lockhart DEA, Dawson MP, Murray CA, Smith AJ. A review of dental implants and infection. *J Hosp Infect*. 2009;72(2):104–110.
121. Klinge B, Hultin M, Berglundh T. Peri-implantitis. *Dent Clin North Am*. 2005;49(3):661–676.
122. Roos-Jansåker AM, Renvert S, Egelberg J. Treatment of peri-implant infections: a literature review. *J Clin Periodontol*. 2003;30(6):467–485.
123. Tanner A, Maiden MF, Lee K, Shulman LB, Weber HP. Dental implant infections. *Clin Infect Dis*. 1997;25 Suppl 2:S213–S217.
124. Karoussis IK, Salvi GE, Heitz-Mayfield LJ, Brägger U, Hammerle CH, Lang NP. Long-term implant prognosis in patients with and without a history of chronic periodontitis: a 10-year prospective cohort study of the ITI Dental Implant System. *Clin Oral Implants Res*. 2003;14(3):329–339.
125. Klinge B, Gustafsson A, Berglundh T. A systematic review of the effect of anti-infective therapy in the treatment of peri-implantitis. *J Clin Periodontol*. 2002;29 Suppl 3:S213–S225; discussion 232–233.
126. Leonhardt A, Dahlén G, Renvert S. Five-year clinical, microbiological, and radiological outcome following treatment of peri-implantitis in man. *J Periodontol*. 2003;74(10):1415–1422.
127. Renvert S, Roos-Jansåker AM, Claffey N. Non-surgical treatment of peri-implant mucositis and peri-implantitis: a literature review. *J Clin Periodontol*. 2008;35(Suppl 8):S305–S315.
128. Claffey N, Clarke E, Polyzois I, Renvert S. Surgical treatment of peri-implantitis. *J Clin Periodontol*. 2008;35(Suppl 8):S316–S332.
129. Albrektsson T, Brånemark PI, Jacobsson M, Tjellström A. Present clinical applications of osseointegrated percutaneous implants. *Plast Reconstr Surg*. 1987;79(5):721–731.
130. Hagberg K, Brånemark R. One hundred patients treated with osseointegrated transfemoral amputation prostheses – rehabilitation perspective. *J Rehabil Res Dev*. 2009;46(3):331–344.
131. Kang NV, Pendegrass C, Marks L, Blunn G. Osseocutaneous integration of an intraosseous transcutaneous amputation prosthesis implant used for reconstruction of a transhumeral amputee: case report. *J Hand Surg Am*. 2010;35(7):1130–1134.
132. Aschoff HH, Clausen A, Hoffmeister T. [The endo-exo femur prosthesis – a new concept of bone-guided, prosthetic rehabilitation following above-knee amputation]. *Z Orthop Unfall*. 2009;147(5):610–615. German.
133. Tillander J, Hagberg K, Hagberg L, Brånemark R. Osseointegrated titanium implants for limb prostheses attachments: infectious complications. *Clin Orthop Relat Res*. 2010;468(10):2781–2788.
134. Gunterberg B, Brånemark PI, Brånemark R, Bergh P, Rydevik B. Osseointegrated prosthesis in lower limb amputation. The development of a new concept. In: Program and abstracts of the IXth World Congress of the International Society for Prosthetics and Orthotics; June 28–July 3, 1998; Amsterdam, The Netherlands.

135. Aschoff HH, Kennon RE, Keggi JM, Rubin LE. Transcutaneous, distal femoral, intramedullary attachment for above-the-knee prostheses: an endo-exo device. *J Bone Joint Surg Am.* 2010;92 Suppl 2:S180–S186.
136. Juhnke D-L. *Über die Endo-Exo-Femurprothese: Erarbeitung von Konzepten für die Qualitätssicherung knochengeführter Oberschenkelprothesen durch ganganalytische Bestimmungen und Auswertung von Druckverläufen unter dem Fuß.* München, Germany: Medizinische Fakultät, Ludwig-Maximilians-Universität München; 2010.
137. Sullivan J, Uden M, Robinson KP, Sooriakumaran S. Rehabilitation of the trans-femoral amputee with an osseointegrated prosthesis: the United Kingdom experience. *Prosthet Orthot Int.* 2003;27(2): 114–120.
138. Bragdon, CR, Nebergall AK, Antonellis A, Kärrholm J, Brånemark R, Örtan B, Malchau H. RSA evaluation of an implant system for above the knee amputee patients. Oral presentation at the 4th International Conference on Advances in Orthopaedic Osseointegration; February 10, 2012; San Francisco, CA.
139. Hacking SA, Bobyn JD, Toh K, Tanzer M, Krygier JJ. Fibrous tissue ingrowth and attachment to porous tantalum. *J Biomed Mater Res.* 2000;52(4):631–638.
140. Brånemark PI, Albrektsson T. Titanium implants permanently penetrating human skin. *Scand J Plast Reconstr Surg.* 1982;16(1): 17–21.
141. Vandamme K, Naert I, Geris L, Sloten JV, Puers R, Duyck J. Histodynamics of bone tissue formation around immediately loaded cylindrical implants in the rabbit. *Clin Oral Implants Res.* 2007;18(4): 471–480.
142. Uhthoff HK, Germain JP. The reversal of tissue differentiation around screws. *Clin Orthop Relat Res.* 1977;(123):248–252.
143. Albrektsson T, Johansson C. Osteoinduction, osteoconduction and osseointegration. *Eur Spine J.* 2001;10 Suppl 2:S96–S101.
144. Morinaga K, Kido H, Sato A, Watazu A, Matsuura M. Chronological changes in the ultrastructure of titanium-bone interfaces: analysis by light microscopy, transmission electron microscopy, and micro-computed tomography. *Clin Implant Dent Relat Res.* 2009;11(1):59–68.
145. Stoppie N, van der Waerden JP, Jansen JA, Duyck J, Wevers M, Naert IE. Validation of microfocus computed tomography in the evaluation of bone implant specimens. *Clin Implant Dent Relat Res.* 2005;7(2): 87–94.
146. Huja SS, Roberts WE. Mechanism of osseointegration: characterization of supporting bone with indentation testing and backscattered imaging. *Semin Orthod.* 2004;10(2):162–173.
147. Tuan HS, Hutmacher DW. Application of micro CT and computation modeling in bone tissue engineering. *Comput Aided Des.* 2005;37(11): 1151–1161.
148. Yip G, Schneider P, Roberts EW. Micro-computed tomography: high resolution imaging of bone and implants in three dimensions. *Semin Orthod.* 2004;10(2):174–187.
149. Huang HM, Chiu CL, Yeh CY, Lee SY. Factors influencing the resonance frequency of dental implants. *J Oral Maxillofac Surg.* 2003;61(10):1184–1188.
150. Pattijn V, Jaecques SV, De Smet E, et al. Resonance frequency analysis of implants in the guinea pig model: influence of boundary conditions and orientation of the transducer. *Med Eng Phys.* 2007;29(2): 182–190.
151. Pattijn V, Van Lierde C, Van der Perre G, Naert I, Vander Sloten J. The resonance frequencies and mode shapes of dental implants: Rigid body behaviour versus bending behaviour. A numerical approach. *J Biomech.* 2006;39(5):939–947.
152. Schliephake H, Sewing A, Aref A. Resonance frequency measurements of implant stability in the dog mandible: experimental comparison with histomorphometric data. *Int J Oral Maxillofac Surg.* 2006;35(10): 941–946.
153. Veltri M, Balleri B, Goracci C, Giorgetti R, Balleri P, Ferrari M. Soft bone primary stability of 3 different miniscrews for orthodontic anchorage: a resonance frequency investigation. *Am J Orthod Dentofacial Orthop.* 2009;135(5):642–648.
154. Isaacson BM, Vance RE, Chou TG, Bloebaum RD, Bachus KN, Webster JB. Effectiveness of resonance frequency in predicting orthopedic implant strength and stability in an in vitro osseointegration model. *J Rehabil Res Dev.* 2009;46(9):1109–1120.
155. Bloebaum RD, Rubman MH, Hofmann AA. Bone ingrowth into porous-coated tibial components implanted with autograft bone chips. Analysis of ten consecutively retrieved implants. *J Arthroplasty.* 1992;7(4):483–493.
156. Bloebaum RD, Rhodes DM, Rubman MH, Hofmann AA. Bilateral tibial components of different cementless designs and materials. Microradiographic, backscattered imaging, and histologic analysis. *Clin Orthop Relat Res.* 1991;179–199:1187.

Orthopedic Research and Reviews

Publish your work in this journal

Orthopedic Research and Reviews is an international, peer-reviewed, open access journal focusing on the patho-physiology of the musculoskeletal system, trauma, surgery and other corrective interventions to restore mobility and function. Advances in new technologies, materials, techniques and pharmacological agents are particularly welcome. The journal welcomes

Submit your manuscript here: <http://www.dovepress.com/orthopedic-research-and-reviews-journal>

original research, clinical studies, reviews & evaluations, expert opinion and commentary, case reports and extended reports. The manuscript management system is completely online and includes a very quick and fair peer-review system, which is all easy to use. Visit <http://www.dovepress.com/testimonials.php> to read real quotes from published authors.

Dovepress

The 5 Hallmarks of Biomaterials Success: An Emphasis on Orthopaedics

Dustin L. Williams^{1,2}, Brad M. Isaacson^{3,4}

¹Bone & Joint Research Laboratory, Department of Veterans Affairs, Salt Lake City, USA

²Department of Orthopaedics, University of Utah, Salt Lake City, USA

³The Henry M. Jackson Foundation for the Advancement of Military Medicine, Bethesda, USA

⁴The Center for Rehabilitation Sciences Research, Department of Physical Medicine and Rehabilitation, Uniformed Services University of Health Sciences, Bethesda, USA

Email: dustin.williams@utah.edu, brad.isaacson.ctr@usuhs.edu

Received 21 November 2013; revised 25 January 2014; accepted 19 February 2014

Copyright © 2014 by authors and Scientific Research Publishing Inc.

This work is licensed under the Creative Commons Attribution International License (CC BY).

<http://creativecommons.org/licenses/by/4.0/>



Open Access

Abstract

Over the past 200 years, there has been significant advancements in the fields of bioengineering and orthopaedics. Investigators, clinicians and manufactures are learning that the success of implant systems is not limited to a single factor, but a combination of variables that must work in unison to provide stability and high survivorship. Innovations continue to advance these fields and include: biomimetic alterations, three-dimensional, patient-specific reconstructions and novel coatings to mitigate aseptic loosening or other pathologies. However, implant systems continue to fail in clinical practice since they do not adhere to key fundamental principles. Therefore, this article is intended to highlight 5 hallmarks of biomaterials that should be considered during design, surgery, and post-operative rehabilitation.

Keywords

Biomaterials; Orthopaedics; Implant; Bone; Biofilm

1. Introduction

Much of what is known about biomaterials derived from non-biomedical engineering endeavors. For example, during World War II pilots who sustained windshield shrapnel in their eyes from combat experienced a minimal foreign body reaction. Thus Dr. Harold Ridley investigated polymethylmethacrylate (PMMA) as a biocompatible material for lens replacement [1]. Similarly, the large-scale production of titanium for jet aircrafts prompted researchers to investigate its use as a biomaterial (due to its excellent mechanical properties and resistance to

corrosion [2] [3]).

In the mix of the war, Bothe *et al.* published results suggesting for the first time that bone may fuse with titanium [4]. Eleven years later, Leventhal published further results demonstrating minimal soft tissue reaction to titanium and its potential use as a metal in orthopaedic applications [5]. Approximately the same time as Leventhal, Per-Ingvar Brånemark independently observed that bone attached to titanium chambers that were used to visualize blood cell formation in rabbit marrow. However, it is Brånemark's research with titanium and bone integration that is mostly recognized as contributing to the current understanding of "osseointegration" [6]. From this work, titanium has become commonplace in dental implants, total joint replacements, fracture fixation plates, intramedullary nails and external fixators [7] [8].

Prior to the use of titanium as an orthopaedic implant, various other metals—including stainless steel and Vitallium™—were used for fracture fixation plates [5] and dental implants [9] [10], but these metals were not investigated as a substitute for hip replacements until the 1940s [11]. Stemming from the work by Glück in 1891, who used ivory as a ball and socket joint to create a hip fixation implant, Moore was the first surgeon to implant a total hip fixation device made of Vitallium™ [12]. Sir John Charnley then revolutionized the design by developing a separate acetabular cup and femoral component made of Teflon™ and titanium respectively, which were cemented into place with PMMA. The use of Teflon™ by Charnley marked one of the early uses of a polymer in orthopaedic implants. However, because of premature wear [13]–[15], Teflon™ was found to not be a suitable material for acetabular components, and by 1962 was replaced by ultra-high-molecular-weight-polyethylene (UHMWPE) since it produced fewer wear particles during cyclic loading [13] [16]. This pioneering work by Charnley prompted joint arthroplasty, which once was a rare procedure, to become commonplace [17]. Total knee arthroplasty (TKA) in particular, is one of the most frequent elective surgical procedures and accounts for 450,000 cases in the United States annually [18].

The success of orthopaedic implants (similar to those designed by Brånemark, Glück, Charnley, etc.) cannot be attributed solely to good intuition or the material type alone. While titanium is a preferred biomaterial for many orthopaedic applications, additional factors significantly impact implant survivorship. Therefore, this article is intended to provide an overview of critical principles and will discuss what we define as the 5 hallmarks of orthopaedic biomaterials success: 1) biocompatibility, 2) physician technique, 3) design, 4) mechanical stability/initial fixation, and 5) infection prevention.

1.1. Biocompatibility

Over the past two decades, several definitions of "biocompatibility" have been proposed. Williams stated that "biocompatibility is the ability of a material to perform with an appropriate host response in a specific application" [19]. Mardis and Kroeger defined biocompatibility as being "the utopian state where a biomaterial presents an interface with a physiologic environment without the material adversely affecting the environment or the environment adversely affecting the material" [20]. These definitions have provided general guidelines for which researchers have compared the response of host tissue to biomaterials, and vice versa. However, as discoveries continue to be made, these definitions must be modified to conform to the ever-increasing understanding of biomaterial-host interactions.

Although no material known to man is completely biocompatible (*i.e.* no wound will heal in the same manner when a biomaterial is present than if it is not), it may be that our understanding of protein-surface interactions contributes most significantly to how we define biocompatibility. More specifically, shortly after implanting a biomaterial in the body, a conditioning film containing small molecules including water, electrolytes, cholesterol, complement, vitamins, lipids and proteins (such as albumin, IgG, fibronectin, fibrinogen, laminin, collagen and of interest to orthopaedics, osteopontin) forms on the surface of the implant long before cells are present and reach a state of equilibrium thereon [21]–[23]. This layer is dynamic and ever changing due to the differential diffusion and mass transport of these molecules/cells toward the implant surface. Competitive binding occurs on the surface due to the affinity of the molecules/cells towards the surface. Thus, it can be hypothesized that cells never "see" the entire surface of a biomaterial, but more correctly respond to and interact with the conditioning film that already developed *in situ*. The same would be true for bacteria that might be present near the implant surface (discussed in subsequent sections).

Attachment-dependent cells secure themselves to these proteins or protein matrices using integrin receptors, thus this conditioning film becomes very important in the reaction of cells to the surface of an orthopaedic biomaterial.

terial. This interface is what has prompted researchers to investigate protein-preconditioned surfaces of biomaterials [24]. Importantly, this conditioning film plays a significant role in biocompatibility because of the conformational changes that occur to adsorbed proteins, which often result in proinflammatory signals by the host immune system. As proteins adsorb to a biomaterial surface, they often change conformation and expose epitopes that are not typically identified as self-produced by the body's immune cells [23]. Immune cells then react as they detect what once were normal physiological proteins as foreign body materials. The result of this effect may be a cascade of blood coagulation and/or chronic inflammation, which can further lead to occlusion of nutrients, changes in oxygen tension, excessive fibrous capsule formation [25] and most importantly rejection of an implant system.

The extent of protein deformation and the assortment of proteins that adsorb onto an orthopaedic implant vary based on the material type [23] [26] [27]. For example, in an attempt to make metal surfaces more "passive," *i.e.* more resistant to corrosion, chemical treatments are often added during the manufacturing process. Passivation with nitric acid of stainless steel devices creates a less reactive oxide layer for enhanced biocompatibility. However, passivation also has one added benefit; it serves as a means for removing foreign material from the surface of metals such as machining oil and bacteria, (including bacteria that reside in a biofilm) [28]-[31]. However, our team recently grew biofilms of *Staphylococcus epidermidis* on the surface of titanium metal and found that despite being sonicated in detergent, passivated with nitric acid, rinsed with copious amounts of water and autoclaved, the surface of titanium still contained biofilm on the surface in over 30% of cases (unpublished data). Thus, if bacteria remain on the surface of an implant, dead or alive, their foreign materials and endotoxins may foster inflammation and lead to subsequent implant failure.

In the case of titanium, these specific metals naturally develop an oxide layer on the surface [32] which helps chemically bond the surface with the osseous cells during cementless skeletal fixation. While this is generally desired, in specific applications, long chain alcohol treatment of titanium may be used to make the surface more hydrophobic [33]; generally, hydrophilic surfaces have greater biocompatibility due to water retention at the surface. Therefore, a unique surface may be developed if only transient bone attachment is desired. Hydrophobic surfaces are also more apt to attract the adsorption of albumin, the most abundant protein in plasma that contains several hydrophobic residues. It is almost always undesirable to have albumin on the surface of an orthopaedic implant due to the inability of attachment-dependent cells to adhere to it. If albumin is the dominating protein at the surface, greater fibrous capsule formation occurs and there is problems maintaining a durable cementless skeletal fixation. An implant which does not remain fixed at the bone-implant construct may generate more wear particulate and this leads to bone loss and implant loosening [34] [35]. Taken together, any change in the treatment/production of orthopaedic implants should be noted and the success rate of the implants documented to determine the effect of treatments and modifications.

1.2. Physician Techniques

Perhaps the most difficult measure for predicting the success of an implanted device is the variation of physician technique. Multiple instruments have been designed to optimize the approach to total joint replacements (TJR), however, the aspect of human variability will never be entirely removed. Importantly, it should be recognized that despite a surgeon's best efforts, the dissimilarity of each patient's bone quality, porosity, vasculature and lifestyle play a significant role in the success of an implant [36]-[39].

One option for reducing host rejection of orthopaedic implants requires careful surgical procedures and controlled drilling techniques. Attention must be paid to the temperature of the implantation site since excessive heat generated from frictional forces may lead to necrosis of the host bed—thus increasing the likelihood of scar tissue formation, which lacks the tensile strength of normal connective tissue and cannot sustain the loads exerted on an orthopedic implant [40]. Once a soft-tissue reaction has occurred, the healing process resembles pseudarthrosis, and repair is unlikely [41]. Determining the critical temperature of bone necrosis also compounds this problem. Literature indicates that that temperatures must be maintained below 56°C since alkaline phosphatase (AP) is denatured at this temperature threshold [42]. AP is an enzyme produced during osteogenesis and may be an important phosphate transporter [43]. However, during conventional surgery, temperatures may exceed 65°C [44] and have been recorded as high as 89°C [41].

1.3. Design

An ideal implant design is one that models the anatomical geometry of living tissue and contains the same ratios

of physiological byproducts. However, tissue engineering models are still in their infancy and will require years of research prior to widespread usage during orthopaedic applications. Biocompatible metals and non-biodegradable polymers, on the other hand, are readily available and have been used for hundreds of years [45]. Despite the host of available bioactive agents which may be deposited to the exterior of a material surface, the fixation of all orthopedic implants depends on establishing a strong mechanical interlock with the bone, proper surgical technique, and the implant design altogether [46].

Because TJRs are subjected to high cyclic loads, clinical reports have indicated that approximately 25% of surgical implants fail from aseptic loosening and have been attributed to wear from articular bearings [47]. Altered loading patterns on newly implanted TJRs may compromise the material integrity since hip contact forces may exceed 409% the body weight with disturbed gait patterns [48]. Abnormally high non-physiological loads may not be supported and wear improperly given that hip and knee joints are cyclically loaded approximately 2×10^6 times annually [3].

To prevent implant loosening and ensure firm skeletal attachment, the orthopaedic industry has looked to porous coated surface treatments. Increasing implant roughness has improved the longevity of TJRs, but has also raised concerns with coating disassociation at the bone-implant interface. Metal particulate released from orthopaedic implants have been noted to appear in the urine, blood, and lungs remote from an implantation site [49]; and some of the metal alloys may be toxic and dissolve in the body fluids [50]. While there has not been a direct association with detached coatings and health problems due to underpowered studies [51], high aggregations of metal from orthopaedic implants may be linked with pathological diseases such as marrow fibrosis [52], cystic destruction of bone [52], granulomatosis [53], necrosis of the bone marrow [54], neoplasia [55]-[57], sarcoma [58]-[60], bone resorption [61], cardiomyopathy [62] and thyroid dysfunction [62].

1.4. Mechanical Stability/Initial Fixation

Attaining a strong skeletal interlock at the bone-implant interface is a prerequisite for long-term implant function and stability [63] [64]. While PMMA may be used for patients with inadequate bone stock, evidence of monomer leakage or exothermic curing reactions [41] [65] [66] are some reasons why some patients advocate for osseointegration procedures. Immediate weight bearing in joint arthroplasty is often advocated and does not compromise the integrity of the periprosthetic bone as long as micromotion is carefully controlled [64] [67]-[71].

Despite the signs of adequate implant “fit and fill”, “it is evident that there must always be some movement between and artificial joint component and bone, even if its amplitude is minuscule and the precise site of its occurrence obscure [46].” However, the complete lack of integration between the host bone and implant leads to excessive micromotion and premature failure. This condition does not provide the skeletal attachment required for secondary implant stability (which results from bone remodeling that occurs over time [72]) and does not have the structural integrity to withstand the dynamic mechanical forces from during ambulation [73]. While initial implant fixation is required to prevent micromotion and fibrous encapsulation [7] [69] [74]-[80], the long-term success of orthopaedic implants requires firm skeletal attachment, which may require up to 9 months in human cancellous bone [74]. Therefore, the primary step in initial implant fixation is to minimize gaps greater than 50 μm since this has been noted to be unstable and prevents integration [7].

Roughness, porosity and surface topography may be specifically tailored based on the application and will impact the host response to an implant [76] [81]. More specifically, the implant surface is vital in cementless skeletal fixation, as specific profiles influence osteoblast and osteoclast attachment and metabolism [82]. Boyan *et al.* previously noted that implant surfaces should be between 4 - 7 μm in roughness to ensure proper osteoblast cuboid morphology [83]; while others in the peer-reviewed literature note that skeletal fixation is most effective with porous implants in the 50 - 400 μm range [84] and with roughened surfaces. This hallmark has been demonstrated by observing that osteoblasts seated on roughened surfaces have increased proliferation and *in vivo* animal models revealed that textured surfaces required higher removal torques compared with smooth controls during bone-implant removal [76].

1.5. Infection Prevention

Orthopaedic implant-related infections are catastrophic to patients and physicians. These occurrences are often accompanied by extensive and expensive strategies of debridement, implant removal, antibiotic therapy and rehabilitation. The severity and concern of implant-related infections has been amplified in the past several dec-

ades with an increased understanding of bacterial biofilms that have the potential to form on the surface of implanted materials [85]-[93]. Biofilms are communities of bacteria that have the ability to communicate, transfer genetic material, protect themselves with secreted polymeric substances that encapsulate the community in a hydrated matrix and preferentially adhere to solid surfaces [86] [87] [90] [93]. Biofilms may serve as reservoirs of infection in patients who have indwelling devices [91]. More specifically, as antibiotics are administered, planktonic cells within the body may be killed and alleviate symptoms of infection short term. However, once antibiotic treatment has been discontinued, infection may recur. This cycle may continue for years until a biofilm-ridden device or tissue is removed [89] [91] [94] [95].

In light of the ever-present risk of biofilm implant-related infection, emphasis is placed on rigorous sterilization techniques for instrumentation and implants prior to surgery [86]. Yet despite these efforts, infection remains a significant problem. Adherence of bacteria to orthopaedic devices begins with contamination of the surgical site or implant. This contamination may come from multiple sources, the most likely of which is the patient, surgeon, or healthcare worker. The surrounding environment, such as air from filtration systems, may likewise contain bacteria. As noted by Williams and Costerton [96], skin preps have the ability to remove the top few layers of skin and kill approximately 99.9% of bacteria, *i.e.*, a 3 log₁₀ reduction [96]. However, mature bacterial biofilms may reside up to 7 layers deep in human skin [97]. Thus, when an incision is made, contamination of tissues may follow despite extensive treatment with surgical prep packs. In addition, bacteria may be released from the nose, mouth or skin of surgeons, a patient or healthcare workers in an operating room. Ventilation systems may also transport bacteria from one room to another even in laminar flow surgical suites.

Once an incision site has been contaminated, microorganisms reproduce in high quantity. The adhesion process becomes almost irreversible as extracellular polymeric substances act as an adhesive between the biofilm and an implant surface [98]. Bacteria express membrane adhesins, which help to prevent phagocytosis by neutrophils and adhere to host cells, thus increasing their virulence. One of the most difficult aspects of orthopaedic device-related infections is the diagnosis of biofilm-related infections. For example, Sir John Charnley, credited with the creation of the artificial hip, was unaware of biofilm formation in the early 1970s and noted “a rather high incidence of manifestations of infections, months or years after the implant was made... which might be blood-borne in origin or even the result of chemical reaction [99].” Failure of orthopedic implants is often misclassified as aseptic because due to the lack of clinical evidence [100]. However, new promising technologies involve 16s DNA sequencing to identify non-culturable bacteria, may improve diagnosis and increase implant success [101]-[103].

Once a medical device is placed *in vivo*, biofilms may cause damage by inducing a significant inflammatory response and colonizing the host tissue [86]. Biofilm-related infections may develop months or years after implantation and often require excision of necrotic bone or implant removal [86]. Once the onset of infection has been determined, antibiotics may be administered, but have marginal efficacy since biofilms require exponentially higher antibiotic concentrations [104] [105]. It has been reported that biofilms are between 500 - 5000x more difficult to eradicate because they are in a non-planktonic form [86] [99] [106] [107].

In short, understanding the development of sessile, biofilm communities is a fundamental factor for determining how to prevent biofilm implant-related infections from occurring. In an attempt to prevent these infections, multiple technologies have been developed including: passive and active release antimicrobial coatings, antimicrobial loaded bone cements and beads, antimicrobial loaded sleeves for fracture fixation plates, and novel antimicrobial compounds that are specifically synthesized to be active against biofilms [108]-[117].

2. Conclusion

Orthopaedic devices are expected to be implanted at much higher rates in the upcoming decades since individuals are living longer and still demand the same quality of life. Successful procedures will continue to improve based on optimized surgical technique and advanced implant designs/coatings. However, to further increase the likelihood for long-term implant survivorship, the 5 hallmarks for biomaterials noted above should be considered. While this narrative is intended to provide an overview, the authors recognize that there is not a perfect roadmap to prevent early implant loosening, infection or other failures. Adherence to these principles may not guarantee success, however, ignoring these principles will likely yield future complications. In conclusion, future designs should emphasize infection prevention, early mechanical stability and geometry which ensure proper fit and fill.

Acknowledgements

This material is based upon work supported by the Department of the US Army under award numbers W81XWH-12-2-0017 to the Henry M. Jackson Foundation for the Advancement of Military Medicine, Inc. (Fort Detrick, MD) the Center for Rehabilitation Science Research NF90UG, (Bethesda, MD). Content was also supported by award number R01AR057185 from the National Institute of Arthritis and Musculoskeletal and Skin Diseases.

References

- [1] Apple, D.J. and Sims, J. (1996) Harold Ridley and the Invention of Intraocular Lens. *Survey of Ophthalmology*, **40**, 279-292. [http://dx.doi.org/10.1016/S0039-6257\(96\)82003-0](http://dx.doi.org/10.1016/S0039-6257(96)82003-0)
- [2] Agins, H.J., Alcock, N.W., Bansal, M., Salvati, E.A., Wilson, P.D., Pellicci, P.M., *et al.* (1988) Metallic Wear in Failed Titanium-Alloy Total Hip Replacements. *The Journal of Bone & Joint Surgery*, **70-A**, 347-356.
- [3] Tummeler, H.-P., Thull, R. and Schaldach, M. (1982) The Mechanism of Repassivation and the Concentration of Corrosion Products Shown on TIALV. *Proceedings of the World Congress on Medical Physics and Biomedical Engineering, 13th International Conference on Medical and Biological Engineering, 6th International Conference on Medical Physics*, Congress Centrum Hamburg, Germany, 3-11.
- [4] Bothe, R.T., Beaton, L.E. and Davenport, H.A. (1940) Reaction of Bone to Multiple Metallic Implants. *Surgery, Gynecology and Obstetrics*, **71**, 598-602.
- [5] Leventhal, G.S. (1951) Titanium, a Metal for Surgery. *Journal of Bone and Joint Surgery*, **33A**, 473-474.
- [6] Brånemark, P.-I. (2005) The Biologic Origin of Osseointegration. *The Osseointegration Book: From Calvarium to Calcaneus*. Quintessence Books, Berlin, 22.
- [7] Bloebaum, R.D., Bachus, K.N., Momberger, N.G. and Hofmann, A.A. (1994) Mineral Apposition Rates of Human Cancellous Bone at the Interface of Porous Coated Implants. *Journal of Biomedical Materials Research*, **28**, 537-544. <http://dx.doi.org/10.1002/jbm.820280503>
- [8] Bloebaum, R.D., Willie, B.M., Mitchell, B.S. and Hofmann, A.A. (2007) Relationship between Bone Ingrowth, Mineral Apposition Rate, and Osteoblast Activity. *Journal of Biomedical Materials Research, Part A*, **81**, 505-514. <http://dx.doi.org/10.1002/jbm.a.31087>
- [9] Gore, D., Frazer, R., Kovarik, R. and Yepes, J. (2005) Vitallium. *Journal of Long-Term Effects of Medical Implants*, **15**, 673-686. <http://dx.doi.org/10.1615/JLongTermEffMedImplants.v15.i6.90>
- [10] Davis, J.R. (2006) Metallic Materials. In: Davis, J.R., Ed., *Handbook of Materials for Medical Devices*, ASM International, Materials Park, 31.
- [11] Gore, D.R., Frazer, R.Q., Kovarik, R.E. and Yepes, J.F. (2005) Vitallium. *Journal of Long-Term Effects of Medical Implants*, **15**, 673-686. <http://dx.doi.org/10.1615/JLongTermEffMedImplants.v15.i6.90>
- [12] Gomez, P.F. and Morcuende, J.A. (2005) Early Attempts at Hip Arthroplasty—1700s to 1950s. *The Iowa Orthopaedic Journal*, **25**, 5-9.
- [13] Charnley, J. (1966) Letter to the Editor. *The Journal of Bone and Joint Surgery*, **48-A**, 819.
- [14] Charnley, J. (1976) The Wear of Plastics Materials in the Hip-Joint. *Plastics and Rubber*, **1**, 59-63.
- [15] Charnley, J., Kamangar, A. and Longfield, M.D. (1969) The Optimum Size of Prosthetic Heads in Relation to the Wear of Plastic Sockets in Total Replacement of the Hip. *Medical and Biological Engineering*, **7**, 31-39. <http://dx.doi.org/10.1007/BF02474667>
- [16] Good, V.D., Clarke, I.C., Gustafson, G.A., Downs, B., Anissian, L. and Sorensen, K. (2000) Wear of Ultra-High Molecular Weight Polyethylene and Polytetrafluorethylene in a Hip Simulator. *Acta Orthopaedica*, **71**, 365-369. <http://dx.doi.org/10.1080/000164700317393358>
- [17] Kennedy, W.F., Roberts, C.G., Zuege, R.C. and Dicus, W.T. (1993) Use of Pulsed Electromagnetic Fields in Treatment of Loosened Cemented Hip Prostheses. A Double-Blind Trial. *Clinical Orthopaedics and Related Research*, **286**, 198-205.
- [18] Ilfeld, B.M., Mariano, E.R., Williams, B.A., Woodard, J.N. and Macario, A. (2007) Hospitalization Costs of Total Knee Arthroplasty with a Continuous Femoral Nerve Block Provided only in the Hospital versus on an Ambulatory Basis: A Retrospective, Case-Control, Cost-Minimization Analysis. *Regional Anesthesia and Pain Medicine*, **32**, 46-54.
- [19] Williams, D.F. (2004) Definitions in Biomaterials. Proceedings of a Consensus Conference of the European Society for Biomaterials. March 2-5, 1986. In: Ratner, B.D., Hoffman, A.S., Schoen, F.J. and Lemons, J.E., Eds., *Biomaterials*

Science: An Introduction to Materials in Medicine, 2 Edition, Academic Press, 2.

- [20] Mardis, H.K. and Kroeger, R.M. (1988) Ureteral Stents. *The Urologic Clinics of North America*, **15**, 471-479.
- [21] Furno, F. and Bayston, R. (2008) Antimicrobial/Antibiotic (Infection Resistance) Materials. In: Wnek, G.E. and Bowlin, G.L., Eds., *Encyclopedia of Biomaterials and Biomedical Engineering*, Informa Healthcare, New York, 61.
- [22] Koenig, A.L., Gambillara, V. and Grainger, D.W. (2002) Correlating Fibronectin Adsorption with Endothelial Cell Adhesion and Signaling on Polymer Substrates. *Journal of Biomedical Materials Research Part A*, **64**, 20-37.
- [23] Thevenot, P., Hu, W. and Tang, L. (2008) Surface Chemistry Influences Implant Biocompatibility. *Current Topics in Medicinal Chemistry*, **8**, 270-280. <http://dx.doi.org/10.2174/156802608783790901>
- [24] Reid, G. (1999) Biofilms in Infectious Disease and on Medical Devices. *International Journal of Antimicrobial Agents*, **11**, 223-226. [http://dx.doi.org/10.1016/S0924-8579\(99\)00020-5](http://dx.doi.org/10.1016/S0924-8579(99)00020-5)
- [25] Bruder, S.P., Fink, D.J. and Caplan, A.I. (1994) Mesenchymal Stem Cells in Bone Development, Bone Repair, and Skeletal Regeneration Therapy. *Journal of Cellular Biochemistry*, **56**, 283-294. <http://dx.doi.org/10.1002/jcb.240560303>
- [26] Nygren, H. (1996) Initial Reactions of Whole Blood with Hydrophilic and Hydrophobic Titanium Surfaces. *Colloids and Surfaces B*, **6**, 329-333. [http://dx.doi.org/10.1016/0927-7765\(96\)01270-2](http://dx.doi.org/10.1016/0927-7765(96)01270-2)
- [27] Eriksson, C. and Nygren, H. (2001) Polymorphonuclear Leukocytes in Coagulating Whole Blood Recognize Hydrophilic and Hydrophobic Titanium Surfaces by Different Adhesion Receptors and Show Different Patterns of Receptor Expression. *Journal of Laboratory and Clinical Medicine*, **137**, 296-302. <http://dx.doi.org/10.1067/mlc.2001.114066>
- [28] Blumenfeld, T.J. and Bargar, W.L. (2006) Early Aseptic Loosening of a Modern Acetabular Component Secondary to a Change in Manufacturing. *Journal of Arthroplasty*, **21**, 689-695. <http://dx.doi.org/10.1016/j.arth.2005.10.010>
- [29] Bloebaum, R.D., Ferguson, R.P., Neff, C.M., Gorp, C.V., Woolley, D.L. and Hofmann, A.A. (2004) Bone Viability Determination in Human Cancellous Bone from Patients Undergoing Revision Hip Arthroplasty. *The Journal of Arthroplasty*, **19**, 745-750. <http://dx.doi.org/10.1016/j.arth.2004.03.008>
- [30] Campbell, P., Mirra, J. and Catelas, I. (2002) Histopathology of Tissues from Inter-Op Acetabular Sockets. *48th Annual Meeting of the Orthopaedic Research Society*, Dallas.
- [31] Spiegelberg, S., Deluzio, K. and Muratoglu, O. (2003) Extractable Residue from Recalled Inter-Op Acetabular Shells. *49th Annual Meeting of Orthopaedic Research Society*, New Orleans.
- [32] Aaron, R.K., Herr, H.M., Ciombor, D.M., Hochberg, L.R., Donoghue, J.P., Briant, C.L., *et al.* (2006) Horizons in Prosthesis Development for the Restoration of Limb Function. *Journal of the American Academy of Orthopaedic Surgeons*, **14**, S198-S204.
- [33] Nygren, H. (1996) Initial Reactions of Whole Blood with Hydrophilic and Hydrophobic Titanium Surfaces. *Colloids Surf B: Biointerfaces*, **6**, 329-333. [http://dx.doi.org/10.1016/0927-7765\(96\)01270-2](http://dx.doi.org/10.1016/0927-7765(96)01270-2)
- [34] Jacobs, J.J. (2001) What Are the Systemic Consequences of Wear Debris Clinically? In: Wright, T.M. and Goodman, S.B., Eds., *Implant Wear in Total Joint Replacement: Clinical and Biologic Issues, Material and Design Considerations*, American Academy of Orthopedic Surgeons, Rosemont, 31-42.
- [35] Purdue, P., Koulouvaris, P., Nestor, B. and Sculco, T. (2006) The Central Role of Wear Debris in Periprosthetic Osteolysis. *HSS Journal*, **2**, 102-113. <http://dx.doi.org/10.1007/s11420-006-9003-6>
- [36] Meldrum, R.D., Wurtz, L.D., Feinberg, J.R. and Capello, W.N. (2005) Does Smoking Affect Implant Survivorship in Total Hip Arthroplasty? A Preliminary Retrospective Case Series. *The Iowa Orthopaedic Journal*, **25**, 17-24.
- [37] Santaguida, P.L., Hawker, G.A., Hudak, P.L., Glazier, R., Mahomed, N.N., Kreder, H.J., Coyte, P.C. and Wright, J.G. (2008) Patient Characteristics Affecting the Prognosis of Total Hip and Knee Joint Arthroplasty: A Systematic Review. *Canadian Journal of Surgery*, **51**, 428-436.
- [38] Nixon, M., Taylor, G., Sheldon, P., Iqbal, S.J. and Harper, W. (2007) Does Bone Quality Predict Loosening of Cemented Total Hip Replacements? *The Journal of Bone and Joint Surgery (British volume)*, **89-B**, 1303-1308. <http://dx.doi.org/10.1302/0301-620X.89B10.19038>
- [39] Abdul Kadir, M. and Kamsah, N. (2009) The Effect of Bone Properties due to Skeletal Diseases on Stability of Cementless Hip Stems. *American Journal of Applied Sciences*, **6**, 1988-1994. <http://dx.doi.org/10.3844/ajassp.2009.1988.1994>
- [40] Delforge, G. (2002) Soft Tissue Connective Repair. *Musculoskeletal Trauma: Implications for Sports Injury Management*, Human Kinetics, Champaign, 44.
- [41] Albrektsson, T. and Albrektsson, B. (1987) Osseointegration of Bone Implants. A Review of an Alternative Mode of Fixation. *Acta Orthopaedica Scandinavica*, **58**, 567-577.
- [42] Eriksson, A.R. and Albrektsson, T. (1983) Temperature Threshold Levels for Heat-Induced Bone Tissue Injury: A Vital-

- Microscopic Study in the Rabbit. *Journal of Prosthetic Dentistry*, **50**, 101-107. [http://dx.doi.org/10.1016/0022-3913\(83\)90174-9](http://dx.doi.org/10.1016/0022-3913(83)90174-9)
- [43] Sela, J., Gross, U.M., Kohavi, D., Shani, J., Dean, D.D., Boyan, B.D. and Schwartz, Z. (2000) Primary Mineralization at the Surfaces of Implants. *Critical Reviews in Oral Biology & Medicine*, **11**, 423-436. <http://dx.doi.org/10.1177/10454411000110040301>
- [44] Rafel, S.S. (1962) Temperature Changes during High-Speed Drilling on Bone. *Journal of Oral Surgery, Anesthesia, and Hospital Dental Service*, **20**, 475-477.
- [45] Williams, D.F. (1982) Biocompatibility of Orthopedic Implants. Volume I. In: Williams, D.F., Ed., *CRC Series in Biocompatibility*, CRC Press, Liverpool, 141-195.
- [46] Ling, R.S. (1986) Observations on the Fixation of Implants to the Bony Skeleton. *Clinical Orthopaedics and Related Research*, **210**, 80-96.
- [47] Wooley, P.H., Nasser, S. and Fitzgerald Jr., R.H. (1996) The Immune Response to Implant Materials in Humans. *Clinical Orthopaedics & Related Research*, **326**, 63-70. <http://dx.doi.org/10.1097/00003086-199605000-00008>
- [48] Bergmann, G., Deuretzbacher, G., Heller, M., Graichen, F., Rohlmann, A., Strauss, J. and Duda, G.N. (2001) Hip Contact Forces and Gait Patterns from Routine Activities. *Journal of Biomechanics*, **34**, 859-871. [http://dx.doi.org/10.1016/S0021-9290\(01\)00040-9](http://dx.doi.org/10.1016/S0021-9290(01)00040-9)
- [49] Ducheyne, P., Willems, G., Martens, M. and Helsen, J. (1984) *In Vivo* Metal-Ion Release from Porous Titanium-Fiber Material. *Journal of Biomedical Materials Research*, **18**, 293-308. <http://dx.doi.org/10.1002/jbm.820180306>
- [50] Rae, T. (1981) The Toxicity of Metals Used in Orthopaedic Prostheses. An Experimental Study Using Cultured Human Synovial Fibroblasts. *Journal of Bone and Joint Surgery*, **63-B**, 435-440.
- [51] MacDonald, S.J. (2004) Can a Safe Level for Metal Ions in Patients with Metal-On-Metal Total Hip Arthroplasties be Determined? *Journal of Arthroplasty*, **19**, 71-77. <http://dx.doi.org/10.1016/j.arth.2004.09.008>
- [52] Dannenmaier, W.C., Haynes, D.W. and Nelson, C.L. (1985) Granulomatous Reaction and Cystic Bony Destruction Associated with High Wear Rate in a Total Knee Prosthesis. *Clinical Orthopaedics and Related Research*, **198**, 224-230.
- [53] Tallroth, K., Eskola, A., Santavirta, S., Kontinen, Y.T. and Lindholm, T.S. (1989) Aggressive Granulomatous Lesions after Hip Arthroplasty. *Journal of Bone and Joint Surgery*, **71**, 571-575.
- [54] Amstutz, H.C., Campbell, P., Kossovsky, N. and Clarke, I.C. (1992) Mechanism and Clinical Significance of Wear Debris-Induced Osteolysis. *Clinical Orthopaedics and Related Research*, **276**, 7-18.
- [55] Goodfellow, J. (1992) Malignancy and Joint Replacement. *Journal of Bone and Joint Surgery (British volume)*, **74-B**, 645.
- [56] Apley, A.G. (1989) Malignancy and Joint Replacement: The Tip of an Iceberg? *Journal of Bone and Joint Surgery*, **71-B**, 1.
- [57] Black, J. (1988) Does Corrosion Matter? *Journal of Bone and Joint Surgery (British volume)*, **70-B**, 517-520.
- [58] Hamblen, D.L. and Carter, R.L. (1984) Sarcoma and Joint Replacement. *Journal of Bone and Joint Surgery*, **66-B**, 625-626.
- [59] Penman, H.G. and Ring, P.A. (1984) Osteosarcoma in Association with Total Hip Replacement. *Journal of Bone and Joint Surgery*, **66-B**, 632-634.
- [60] Bagó-Granell, J., Aguirre-Canyadell, M., Nardi, J. and Tallada, N. (1984) Malignant Fibrous Histiocytoma of Bone at the Site of a Total Hip Arthroplasty. *Journal of Bone and Joint Surgery*, **66-B**, 38-40.
- [61] Jasty, M., Jiranek, W. and Harris, W.H. (1992) Acrylic Fragmentation in Total Hip Replacements and Its Biological Consequences. *Clinical Orthopaedics and Related Research*, **285**, 116-128.
- [62] Khan, W.S., Agarwal, M., Malik, A.A., Cox, A.G., Denton, J. and Holt, E.M. (2008) Chromium, Cobalt and Titanium Metallosis Involving a Nottingham Shoulder Replacement. *Journal of Bone and Joint Surgery (British volume)*, **90**, 502-505. <http://dx.doi.org/10.1302/0301-620X.90B4.20302>
- [63] Albrektsson, T., Branemark, I.I., Hansson, H.A. and Lindstrom, J. (1981) Osseointegrated Titanium Implants. *Acta Orthopaedica*, **52**, 155-170. <http://dx.doi.org/10.3109/17453678108991776>
- [64] Meyer, U., Joos, U., Mythili, J., Stamm, T., Hohoff, A., Fillies, T., Stratmann, U. and Wiesmann, H.P. (2004) Ultrastructural Characterization of the Implant/Bone Interface of Immediately Loaded Dental Implants. *Biomaterials*, **25**, 1959-1967. <http://dx.doi.org/10.1016/j.biomaterials.2003.08.070>
- [65] Albrektsson, T. and Linder, L. (1984) Bone Injury Caused by Curing Bone Cement. An *in Vivo* Study in Rabbit Tibia. *Clinical Orthopaedics and Related Research*, **183**, 280.
- [66] Laing, P.G., Ferguson Jr., A.B. and Hodge, E.S. (1967) Tissue Reaction in Rabbit Muscle Exposed to Metallic Implants. *Journal of Biomedical Materials Research*, **1**, 135-149. <http://dx.doi.org/10.1002/jbm.820010113>

- [67] Nkenke, E., Lehner, B., Weinzierl, K., Thams, U., Neugebauer, J., Steveling, H., Radespiel-Tröger, M. and Neukam, F.W. (2003) Bone Contact, Growth, and Density around Immediately Loaded Implants in the Mandible of Mini Pigs. *Clinical Oral Implants Research*, **14**, 312-321. <http://dx.doi.org/10.1034/j.1600-0501.2003.120906.x>
- [68] Piattelli, A., Corigliano, M., Scarano, A., Costigliola, G. and Paolantonio, M. (1998) Immediate Loading of Titanium Plasma-Sprayed Implants: An Histologic Analysis in Monkeys. *Journal of Periodontology*, **69**, 321-327. <http://dx.doi.org/10.1902/jop.1998.69.3.321>
- [69] Szmukler-Moncler, S., Salama, H., Reingewirtz, Y. and Dubruille, J.H. (1998) Timing of Loading and Effect of Micromotion on Bone-Dental Implant Interface: Review of Experimental Literature. *Journal of Biomedical Materials Research*, **43**, 192-203. [http://dx.doi.org/10.1002/\(SICI\)1097-4636\(199822\)43:2<192::AID-JBM14>3.0.CO;2-K](http://dx.doi.org/10.1002/(SICI)1097-4636(199822)43:2<192::AID-JBM14>3.0.CO;2-K)
- [70] Slaets, E., Carmeliet, G., Naert, I. and Duyck, J. (2007) Early Trabecular Bone Healing around Titanium Implants: A Histologic Study in Rabbits. *Journal of Periodontology*, **78**, 510-517. <http://dx.doi.org/10.1902/jop.2007.060183>
- [71] Vandamme, K., Naert, I., Vander Sloten, J., Puers, R. and Duyck, J. (2008) Effect of Implant Surface Roughness and Loading on Peri-Implant Bone Formation. *Journal of Periodontology*, **79**, 150-157. <http://dx.doi.org/10.1902/jop.2008.060413>
- [72] Bloebaum, R.D., Rubman, M.H. and Hofmann, A.A. (1992) Bone Ingrowth into Porous-Coated Tibial Components Implanted with Autograft Bone Chips: Analysis of Ten Consecutively Retrieved Implants. *Journal of Arthroplasty*, **7**, 483-493. [http://dx.doi.org/10.1016/S0883-5403\(06\)80069-0](http://dx.doi.org/10.1016/S0883-5403(06)80069-0)
- [73] Hacking, S.A., Bobyn, J.D., Toh, K., Tanzer, M. and Krygier, J.J. (2000) Fibrous Tissue Ingrowth and Attachment to Porous Tantalum. *Journal of Biomedical Materials Research*, **52**, 631-638. [http://dx.doi.org/10.1002/1097-4636\(20001215\)52:4<631::AID-JBM7>3.0.CO;2-6](http://dx.doi.org/10.1002/1097-4636(20001215)52:4<631::AID-JBM7>3.0.CO;2-6)
- [74] Hofmann, A.A., Bloebaum, R.D. and Bachus, K.N. (1997) Progression of Human Bone Ingrowth into Porous-Coated Implants. *Acta Orthopaedica*, **68**, 161-166. <http://dx.doi.org/10.3109/17453679709004000>
- [75] Pilliar, R.M., Lee, J.M. and Maniopoulos, C. (1986) Observations on the Effect of Movement on Bone Ingrowth into Porous-Surfaced Implants. *Clinical Orthopaedics and Related Research*, **208**, 108-113.
- [76] Kieswetter, K., Schwartz, Z., Dean, D.D. and Boyan, B.D. (1996) The Role of Implant Surface Characteristics in the Healing of Bone. *Critical Reviews in Oral Biology & Medicine*, **7**, 329-345. <http://dx.doi.org/10.1177/10454411960070040301>
- [77] Branemark, P.I. and Albrektsson, T. (1982) Titanium Implants Permanently Penetrating Human Skin. *Journal of Plastic Surgery and Hand Surgery*, **16**, 17-21. <http://dx.doi.org/10.3109/02844318209006565>
- [78] Bloebaum, R.D., Bachus, K.N., Rubman, M.H. and Dorr, L.D. (1993) Postmortem Comparative Analysis of Titanium and Hydroxyapatite Porous Coated Femoral Implants Retrieved from the Same Patient. *Journal of Arthroplasty*, **8**, 203-211. [http://dx.doi.org/10.1016/S0883-5403\(09\)80014-4](http://dx.doi.org/10.1016/S0883-5403(09)80014-4)
- [79] Vandamme, K., Naert, I., Geris, L., Sloten, J.V., Puers, R. and Duyck, J. (2007) Histodynamics of Bone Tissue Formation around Immediately Loaded Cylindrical Implants in the Rabbit. *Clinical Oral Implants Research*, **18**, 471-480. <http://dx.doi.org/10.1111/j.1600-0501.2007.01339.x>
- [80] Uthoff, H.K. and Germain, J.P. (1977) The Reversal of Tissue Differentiation around Screws. *Clinical Orthopaedics and Related Research*, **123**, 248-252.
- [81] Meyer, A.E., Baier, R.E., Natiella, J.R. and Meenaghan, M.A. (1988) Investigation of Tissue/Implant Interactions during the First Two Hours of Implantation. *The Journal of Oral Implantology*, **14**, 363-379.
- [82] Novaes Jr., A.B., Souza, S.L., Barros, R.R., Pereira, K.K., Iezzi, G. and Piattelli, A. (2010) Influence of Implant Surfaces on Osseointegration. *Brazilian Dental Journal*, **21**, 471-481.
- [83] Boyan, B.D., Lohmann, C.H., Dean, D., Sylvia, V.L., Cochran, D.L. and Schwartz, Z. (2001) Mechanisms Involved In Osteoblast Response to Implant Surface Morphology. *Annual Review of Materials Research*, **31**, 357-371. <http://dx.doi.org/10.1146/annurev.matsci.31.1.357>
- [84] Bobyn, J.D., Pilliar, R.M., Cameron, H.U. and Weatherly, G.C. (1980) The Optimum Pore Size for the Fixation of Porous-Surfaced Metal Implants by the Ingrowth of Bone. *Clinical Orthopaedics and Related Research*, **150**, 263-270.
- [85] Brady, R.A., Leid, J.G., Calhoun, J.H., Costerton, J.W. and Shirliff, M.E. (2007) Osteomyelitis and the Role of Biofilms in Chronic Infection. *FEMS Immunology & Medical Microbiology*, **52**, 13-22. <http://dx.doi.org/10.1111/j.1574-695X.2007.00357.x>
- [86] Costerton, J.W. (2005) Biofilm Theory Can Guide the Treatment of Device-Related Orthopaedic Infections. *Clinical Orthopaedics and Related Research*, **437**, 7-11. <http://dx.doi.org/10.1097/00003086-200508000-00003>
- [87] Costerton, J.W., Geesey, G.G. and Cheng, K.J. (1978) How Bacteria Stick. *Scientific American*, **238**, 86-95. <http://dx.doi.org/10.1038/scientificamerican0178-86>
- [88] Geesey, G.G., Richardson, W.T., Yeomans, H.G., Irvin, R.T. and Costerton, J.W. (1977) Microscopic Examination of

- Natural Sessile Bacterial Populations from an Alpine Stream. *Canadian Journal of Microbiology*, **23**, 1733-1736. <http://dx.doi.org/10.1139/m77-249>
- [89] Gristina, A.G. and Costerton, J.W. (1984) Bacteria-Laden Biofilms: A Hazard to Orthopedic Prostheses. *Infections in Surgery*, **3**, 655-662.
- [90] Lawrence, J.R., Korber, D.R., Hoyle, B.D., Costerton, J.W. and Caldwell, D.E. (1991) Optical Sectioning of Microbial Biofilms. *Journal of Bacteriology*, **173**, 6558-6567.
- [91] Marrie, T., Nelligan, J. and Costerton, J.A. (1982) Scanning and Transmission Electron Microscopic Study of an Infected Endocardial Pacemaker Lead. *Circulation*, **66**, 1339-1341. <http://dx.doi.org/10.1161/01.CIR.66.6.1339>
- [92] Nickel, J.C., Ruseska, I., Wright, J.B. and Costerton, J.W. (1985) Tobramycin Resistance of *Pseudomonas aeruginosa* Cells Growing as a Biofilm on Urinary Catheter Material. *Antimicrobial Agents and Chemotherapy*, **27**, 619-624. <http://dx.doi.org/10.1128/AAC.27.4.619>
- [93] ZoBell, C.E. (1943) The Effect of Solid Surfaces upon Bacterial Activity. *Journal of Bacteriology*, **46**, 39-56.
- [94] Costerton, J., Stewart, P. and Greenberg, E. (1999) Bacterial Biofilms: A Common Cause of Persistent Infections. *Science*, **284**, 1318-1322. <http://dx.doi.org/10.1126/science.284.5418.1318>
- [95] James, G.A., Swogger, E., Wolcott, R., Pulcini, E.D., Secor, P., Sestrich, J., Costerton, J.W. and Stewart, P.S. (2008) Biofilms in Chronic Wounds. *Wound Repair and Regeneration*, **16**, 37-44. <http://dx.doi.org/10.1111/j.1524-475X.2007.00321.x>
- [96] Williams, D.L. and Costerton, J.W. (2011) Using Biofilms as Initial Inocula in Animal Models of Biofilm-Related Infections. *Journal of Biomedical Materials Research. Part B*, **100**, 1163-1169.
- [97] Costerton, J.W. (2007) The Microbiology of the Healthy Human Body. In: Costerton, J.W., Ed., *The Biofilm Primer*, Springer, Heidelberg, 107-128. http://dx.doi.org/10.1007/978-3-540-68022-2_4
- [98] van der Borden, A.J., van der Werf, H., van der Mei, H.C. and Busscher, H.J. (2004) Electric Current-Induced Detachment of *Staphylococcus epidermidis* Biofilms from Surgical Stainless Steel. *Applied and Environmental Microbiology*, **70**, 6871-6874. <http://dx.doi.org/10.1128/AEM.70.11.6871-6874.2004>
- [99] Charnley, J. (1972) Postoperative infection after Total Hip Replacement with Special Reference to Air Contamination in the Operating Room. *Clinical Orthopaedics and Related Research*, **87**, 167-187. <http://dx.doi.org/10.1097/00003086-197209000-00020>
- [100] Nelson, C.L., McLaren, A.C., McLaren, S.G., Johnson, J.W. and Smeltzer, M.S. (2005) Is Aseptic Loosening Truly Aseptic? *Clinical Orthopaedics and Related Research*, **437**, 25-30. <http://dx.doi.org/10.1097/01.blo.0000175715.68624.3d>
- [101] Uchida, K., Yayama, T., Kokubo, Y., Miyazaki, T., Nakajima, H., Negoro, K., Takeno, K., Mwaka, E.S., Orwotho, N.T., Shimadzu, M., Kobayashi, S. and Baba, H. (2009) Direct Detection of Pathogens in Osteoarticular Infections by Polymerase Chain Reaction Amplification and Microarray Hybridization. *Journal of Orthopaedic Science*, **14**, 471-483. <http://dx.doi.org/10.1007/s00776-009-1373-4>
- [102] Harris, K.A., Fidler, K.J., Hartley, J.C., Vogt, J., Klein, N.J., Monsell, F. and Novelli, V.M. (2002) Unique Case of *Helicobacter* sp. Osteomyelitis in an Immunocompetent Child Diagnosed by Broad-Range 16s PCR. *Journal of Clinical Microbiology*, **40**, 3100-3103. <http://dx.doi.org/10.1128/JCM.40.8.3100-3103.2002>
- [103] Stoodley, P., Nistico, L., Johnson, S., Lasko, L.A., Baratz, M., Gahlot, V., Ehrlich, G.D. and Kathju, S. (2008) Direct Demonstration of Viable *Staphylococcus aureus* Biofilms in an Infected Total Joint Arthroplasty: A Case Report. *Journal of Bone and Joint Surgery*, **90**, 1751-1758.
- [104] Blenkinsopp, S.A., Khoury, A.E. and Costerton, J.W. (1992) Electrical Enhancement of Biocide Efficacy against *Pseudomonas Aeruginosa* Biofilms. *Applied and Environmental Microbiology*, **58**, 3770-3773.
- [105] Patel, R., Osmon, D.R. and Hanssen, A.D. (2005) The Diagnosis of Prosthetic Joint Infection: Current Techniques and Emerging Technologies. *Clinical Orthopaedics and Related Research*, **437**, 55-58. <http://dx.doi.org/10.1097/01.blo.0000175121.73675.fd>
- [106] van der Borden, A.J., Maathuis, P.G., Engels, E., Rakhorst, G., van der Mei, H.C., Busscher, H.J. and Sharma, P.K. (2007) Prevention of Pin Tract Infection in External Stainless Steel Fixator Frames Using Electric Current in a Goat Model. *Biomaterials*, **28**, 2122-2126. <http://dx.doi.org/10.1016/j.biomaterials.2007.01.001>
- [107] van der Borden, A.J., van der Mei, H.C. and Busscher, H.J. (2005) Electric Block Current Induced Detachment from Surgical Stainless Steel and Decreased Viability of *Staphylococcus epidermidis*. *Biomaterials*, **26**, 6731-6735. <http://dx.doi.org/10.1016/j.biomaterials.2004.04.052>
- [108] Hetrick, E.M. and Schoenfisch, M.H. (2006) Reducing Implant-Related Infections: Active Release Strategies. *Chemical Society Reviews*, **35**, 780-790. <http://dx.doi.org/10.1039/b515219b>
- [109] Williams, D.L., Haymond, B.S., Beck, J.P., Savage, P.B., Chaudhary, V., Epperson, R.T., Kawaguchi, B. and Bloer-

- baum, R.D. (2012) *In Vivo* Efficacy of a Silicone-Cationic Steroid Antimicrobial Coating to Prevent Implant-Related Infection. *Biomaterials*, **33**, 8641-8656. <http://dx.doi.org/10.1016/j.biomaterials.2012.08.003>
- [110] Darouiche, R.O. (2007) Antimicrobial Coating of Devices for Prevention of Infection: Principles and Protection. *The International Journal of Artificial Organs*, **30**, 820-827.
- [111] Kalicke, T., Schierholz, J., Schlegel, U., Frangen, T.M., Koller, M., Printzen, G., *et al.* (2006) Effect on Infection Resistance of a Local Antiseptic and Antibiotic Coating on Osteosynthesis Implants: An *in Vitro* and *in Vivo* Study. *Journal of Orthopaedic Research*, **24**, 1622-1640. <http://dx.doi.org/10.1002/jor.20193>
- [112] Lockwood, N., Hergenrother, R., Patrick, L., Stucke, S., Steendam, R., Pacheco, E., Virmani, R., Kolodgie, F.D. and Hubbard, B. (2010) *In Vitro* and *in Vivo* Characterization of Novel Biodegradable Polymers for application as Drug-Eluting Stent Coatings. *Journal of Biomaterials Science, Polymer Edition*, **21**, 529-552. <http://dx.doi.org/10.1163/156856209X429175>
- [113] Lucke, M., Schmidmaier, G., Sadoni, S., Wildemann, B., Schiller, R., Haas, N.P. and Raschke, M. (2003) Gentamicin Coating of Metallic Implants Reduces Implant-Related Osteomyelitis in Rats. *Bone*, **32**, 521-531. [http://dx.doi.org/10.1016/S8756-3282\(03\)00050-4](http://dx.doi.org/10.1016/S8756-3282(03)00050-4)
- [114] Sinclair, K.D., Farnsworth, R.J., Loc-Carrillo, C., Williams, D.L. and Bloebaum, R.D. (2012) Model Development for Determining the Efficacy of a Combination Coating for the Prevention Perioperative Device Related Infections: A Pilot Study. *Journal of Biomedical Materials Research. Part B*, **101**, 1143-1153.
- [115] Sinclair, K.D., Pham, T.X., Farnsworth, R.W., Williams, D.L., Loc-Carrillo, C., Horne, L.A., Ingebretsen, S.H. and Bloebaum, R.D. (2012) Development of a Broad Spectrum Polymer-Released Antimicrobial Coating for the Prevention of Resistant Strain Bacterial Infections. *Journal of Biomedical Materials Research. Part A*, **100**, 2732-2738. <http://dx.doi.org/10.1002/jbm.a.34209>
- [116] Williams, D.L., Sinclair, K.D., Jeyapalina, S. and Bloebaum, R.D. (2012) Characterization of a Novel Active Release Coating to Prevent Biofilm Implant-Related Infections. *Journal of Biomedical Materials Research. Part B*, **101**, 1078-1089.
- [117] Zhao, L., Chu, P.K., Zhang, Y. and Wu, Z. (2009) Antibacterial Coatings on Titanium Implants. *Journal of Biomedical Materials Research Part B*, **91B**, 470-480. <http://dx.doi.org/10.1002/jbm.b.31463>

Relationship Between Volumetric Measurements of Heterotopic Ossification in Wounded Service Members and Clinically Available Screening Tools

Brad M. Isaacson, PhD, Sharon R. Weeks, BS, Kyle Potter, MD, Paul F. Pasquina, MD, Roy D. Bloebaum, PhD

ABSTRACT

Heterotopic ossification (HO) often causes symptoms requiring surgical resection and may delay rehabilitation regimens for wounded service members. Clinical screening tools for assessing HO have included serum alkaline phosphatase (AP), nuclear scintigraphic activity, and patient pain scores. However, no studies to date have investigated the relationship of these clinical predictors with HO incidence and volume. Ten servicemen with transfemoral amputations were included in this retrospective study. Volumetric measurements of HO were calculated using thresholding software, and computed tomography scans were performed 12.6 ± 6.8 months after injury. Subject AP levels, white blood cell (WBC) counts, and pain scores were assessed to determine if these factors were predictors of ectopic bone volumes. The mean volume of HO was $44.73 \pm 39.35 \text{ cm}^3$. Statistical analysis demonstrated that the volume of HO and serum AP levels were significantly correlated ($p = 0.002$). However, average pain scores were not a significant predictor of HO volume ($p = 0.212$). Infections developed in 9 of the 10 subjects, and WBC counts and HO volumes were significantly correlated ($p = 0.028$). The magnitude of serum AP levels and WBC counts may be effective factors for predicting the expected volume of ectopic bone in combat-injured service members with transfemoral amputations. (*J Prosthet Orthot.* 2012;24:138–143.)

KEY INDEXING TERMS: heterotopic ossification, ectopic bone, alkaline phosphatase, bone growth, infection

Heterotopic ossification (HO) refers to ectopic bone formation, typically in residual limbs and/or periarticular regions, after trauma and injury.¹ This pathological process manifests outside the skeleton² and is composed of a

BRAD M. ISAACSON, PhD; SHARON R. WEEKS, BS; KYLE POTTER, MD, and PAUL F. PASQUINA, MD, are affiliated with the Department of Orthopedics and Rehabilitation, Walter Reed National Military Medical Center, Bethesda, Maryland.

BRAD M. ISAACSON, PhD, is affiliated with Henry M. Jackson Foundation, Bethesda, Maryland.

ROY D. BLOEBAUM, PhD, is affiliated with the Department of Veterans Affairs, Salt Lake City, Utah; and the Department of Bioengineering, Department of Orthopaedics, and Department of Biology, University of Utah, Salt Lake City.

Disclosure: The authors declare no conflict of interest.

Grant and financial support: This material is based upon work supported by the Veterans Affairs Office of Research and Development, Rehabilitation R&D Service, DVA SLC Health Care System, Salt Lake City, UT, USA; the Albert & Margaret Hofmann Chair and the Department of Orthopaedics, University of Utah School of Medicine, Salt Lake City; the Technology Commercialization Office, University of Utah, Salt Lake City; the Department of the US Army under award no. W81XWH-06-2-0073 to the Henry M. Jackson Foundation for the Advancement of Military Medicine, Inc, Fort Detrick, MD, USA; the Center for Rehabilitation Sciences Research, Bethesda, MD, USA; and the Department of Defense, DMRDP-IIIRA Broad Agency Announcement (BAA11-1) contract W81XWH-12-2-0017.

Disclaimer: The opinions or assertions contained herein are the private views of the authors and are not to be construed as official or as reflecting the views of the Department of the Army, the Department of Defense, or the US government.

Copyright © 2012 American Academy of Orthotists and Prosthetists.

Correspondence to: Brad M. Isaacson, PhD, 316 Mill Street EXT, Lancaster, MA 01523; e-mail: bmisacson@gmail.com

hybrid of cortical and cancellous bone.³ Heterotopic ossification was first reported by El Zahrawi (Albucasis) in 1000 CE, in which he noted that stony hard prominences occasionally developed during fracture healing and demanded urgent removal.⁴ Although the etiology of HO has not been elucidated in the 1000 years since its initial observance,^{5,6} there has been a general agreement in the orthopedic literature that HO is induced from damage to soft tissue and inflammation,^{5,7} and ectopic bone growth has been most frequently observed after combat-related trauma to service members with blast injuries.⁸

Reviews of orthopedic injuries from Operation Enduring Freedom (OEF) and Operation Iraqi Freedom (OIF) have reported that approximately 70% of war wounds have involved the musculoskeletal system,⁹ largely in part from the use of improvised explosive devices (IEDs) and rocket-propelled grenades (RPGs). Given the intense nature of blast injuries, which require rapid tourniquet use, debridement, and surgical intervention, HO has been reported to occur in approximately 63% to 65% of wounded service members.^{10–12} Reports of recent OIF and OEF combat-related amputees with known HO have indicated that approximately 7% required surgery to excise their bony masses.¹³ Symptomatic HO may delay rehabilitation regimens, as ectopic bone resection often requires modifications to prosthetic limb componentry and socket size.^{13,14}

Current methods for assessing HO growth in periarticular regions have involved the collection of serum alkaline phosphatase (AP) during inpatient care, nuclear scintigraphic (i.e., “bone scan”) activity, patient pain scores, observation of redness to the affected region, and radiographic/radiologic evidence of HO maturity based on the appearance of a clearly defined cortical rind. Most physicians note that the osseous overgrowth should not be removed until HO has fully matured^{7,15–17} and/or until patients have demonstrated normalized AP levels.¹¹ However, other surgeons have cautioned

against using this approach, as AP levels may not correlate with the severity of HO,¹⁸ and in some instances, HO may manifest within normal AP levels.¹⁹ To date, no clear experimental findings have indicated a mechanism for quelling or preventing metabolically active HO.¹ Correlative factors such as sex,^{1,20} genetics,^{7,19,21,22} bioelectric signals,⁷ infection,²³ and age²⁰ have been associated with ectopic bone growth, but HO studies have often lacked histologic corroboration or advanced radiologic quantification.²⁴

The gold standard for assessing periarticular HO severity after total hip arthroplasty (THA) was developed by Brooker et al.,²⁵ in which supine anteroposterior radiographs were used to classify ectopic bone on a I–IV grading scale. Although the criteria of Brooker et al.²⁵ are acceptable for ranking periarticular HO after total joint replacement, this method lacks reliable objectivity and is an insufficient tool for assessing HO in the residual limb. To offset this limitation, Potter et al.¹² developed a scale for assessing the magnitude of HO within the residual limb of injured service members using anteroposterior and lateral radiographs and by grouping individuals based on the cross-sectional area of ectopic bone within their residual limb (<25%, mild; 25% to 50%, moderate; >50%, severe). However, a more thorough method for calculating HO volumes has since been developed by Isaacson et al.¹ for quantifying the volume of ectopic bone formation within the residual limb or at other anatomic locations. We hypothesized that by using the method developed by Isaacson et al.,¹ there would be a direct correlation between volumetric HO calculations and clinical factors including serum AP levels, subjective pain scores, and white blood cell (WBC) counts.

MATERIALS AND METHODS

STUDY POPULATION

To determine if a relationship existed between the volume of HO in the residual limb of service members and currently

used clinical assessment tools, previous computed tomography (CT) scans were collected in accordance with Walter Reed National Military Medical Center (WRNMMC) and University of Utah Institutional Review Board approvals.¹ Ten servicemen with prior CT scans of their transfemoral amputations were included in this study. Computed tomography was selected as the preferred imaging modality because this diagnostic tool provided clear distinction between tissue types and was necessary for determining the volume of HO. The small study population was necessitated by the frequent presence of metal fragments or fixation devices within the residual limbs of many amputees in the WRNMMC database at the time of radiologic review. Metal debris has been well known for generating image artifacts during three-dimensional reconstructions and thus would have created errors during volume calculations.²⁶ Subjects were on average 22.0 ± 5.2 years old at the time of injury and sustained limb loss because of combat-related injuries. In this study, IEDs accounted for the highest frequency of traumatic amputations, occurring in 9 of 10 subjects, whereas an RPG served as the other mechanism for limb loss (Table 1). Of the 10 patients included in this study, 3 did not have radiologic signs of HO and were included to establish baseline AP levels, WBC counts, and subject pain scores.

DATA COLLECTION

The 10 servicemen included in this retrospective study were monitored as inpatients for up to 3 months to access fluctuations in AP levels, pain score ratings, and WBC counts starting at the date of their arrival at WRNMMC. Because HO has been noted to occur within several weeks after combat-related trauma, a 3-month assessment period ensured that ectopic bone formation had adequate time to manifest within the residual limb. Heterotopic ossification formations were confirmed to be mature at the time of radiologic review, and CT scans were performed an average of 12.6 ± 6.2 months (range, 6–22 months) after injury.

Table 1. Demographic information and collected data from the 10 service members

Subject no.	Age, y	Injury mechanism	Volume of HO, cm ³	Pain score rating, mean \pm SD	WBC count, mean \pm SD, $\times 10^3/\mu\text{L}$	AP levels, mean \pm SD, U/L	TBI
1	27	IED	47.88	1.93 \pm 2.03	15.95 \pm 7.43	212.12 \pm 163.99	Yes
2	24	IED	74.25	1.65 \pm 2.66	17.95 \pm 6.26	243.01 \pm 166.84	Yes
3	22	IED	115.96	3.64 \pm 2.53	14.90 \pm 7.22	461.22 \pm 380.94	No
4	32	IED	00.00	5.01 \pm 2.72	4.69 \pm 1.40	—	No
5	30	IED	26.53	2.06 \pm 2.32	9.20 \pm 3.61	114.29 \pm 32.80	No
6	39	RPG	00.00	3.40 \pm 2.47	10.20 \pm 4.24	126.89 \pm 10.39	No
7	24	IED	12.75	5.33 \pm 2.01	8.20 \pm 0.97	88.00 \pm 12.33	No
8	28	IED	47.78	3.56 \pm 1.74	8.83 \pm 3.30	135.08 \pm 70.54	No
9	23	IED	77.43	3.73 \pm 2.65	9.10 \pm 5.17	170.46 \pm 103.68	No
10	31	IED	00.00	5.12 \pm 2.97	6.10 \pm 1.16	45.50 \pm 0.50	Yes

— indicates no data available for retrospective review.

HO, heterotopic ossification; WBC, white blood cell; AP, alkaline phosphatase; TBI, traumatic brain injury; IED, improvised explosive device; RPG, rocket-propelled grenade.

Subject chart reviews were used for reporting localized and systemic infections, and bacterial colonization was determined by using wound cultures, blood cultures, and in specific cases, peritoneal fluid (Table 2). Pain score ratings were documented twice daily using a Likert scale, and subjects were asked to rate their pain on a measure of 0 to 10, with 0 being absolutely no pain and 10 representing excruciating pain (Table 1). Alkaline phosphatase levels and WBC counts were recorded daily.

VOLUMETRIC MEASUREMENTS

Ectopic bone volume was computed using a model developed previously by Isaacson et al.¹ In short, software that multiplied voxel height and width by CT slice thickness was used to determine the volume of HO (Analyze 9.0, Mayo Clinic, OH, USA). Axial CT slices were manually inspected to determine HO connected to the periosteum and bony islands, which manifested within the soft tissue (Fig.1). All HO sections were identified, thresholded, and computed separately to determine ectopic bone volumes.

STATISTICAL EVALUATION

Serum AP levels, WBC counts, and subject pain scores were independently assessed to determine if these factors were significant predictors of HO volume. To accurately associate the

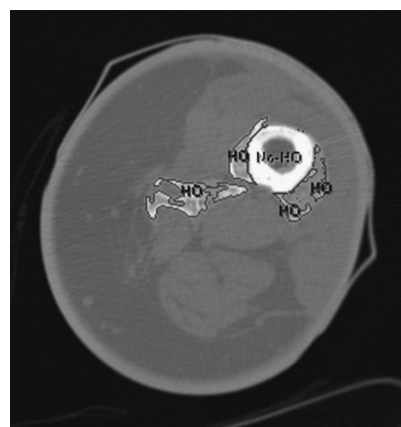

Figure 1. Axial cross-section demonstrating HO in the residual limb of an injured service member. Note that the ectopic bone connects to the periosteum and manifests as bony islands in the musculature. Each axial slice was combined in Analyze 9.0 to compute HO volumes. HO, heterotopic ossification.

predictor and outcome measures, without introducing over fitting or having confounding variables, each factor was correlated independently. All statistical evaluations were performed using a linear regression and were conducted with commercially available software at $\alpha \leq 0.05$ (SPSS, Inc, Chicago, IL, USA).

RESULTS

Ten service members were included in this retrospective study to assess the relationship between HO volumes, AP levels, WBC counts, and patient pain scores. However, one subject (serviceman 4) did not have AP laboratory documentation and was omitted from the HO volume and AP level assessment. Data from 9 of the 10 servicemen indicated that the volume of HO ($44.73 \pm 39.35 \text{ cm}^3$) and average serum AP levels ($177.40 \pm 122.39 \text{ U/L}$) were significantly correlated ($p = 0.002$). An R^2 value of 0.782 indicated that a positive linear relationship existed, in which higher volumes of HO were associated with elevated AP levels. When average pain scores (3.5 ± 1.3) were compared with HO volumes to assess if ectopic bone formation increased subject pain, this association was not significantly correlated ($p = 0.212$). An R^2 value of 0.187 demonstrated no relationship between these two variables. However, there is reason to believe that disassociation between pain and HO volumes may have been influenced by subject comorbidities or neurological complications such as a traumatic brain injury (TBI). Traumatic brain injuries occurred in 3 of the 10 servicemen. In almost all cases, the service members in this patient series experienced concurrent bone fractures and soft tissue injuries aside from HO formation. This likely skewed patient pain scores as values were not solely dependent on just ectopic bone formation.

Infection and tissue culture data were reported for 9 of 10 servicemen. For the one subject without documented infection data (serviceman 10), medical records did not indicate positive or negative cultures, and therefore, this person was not included in this phase of analysis. Review of

Table 2. Infection data from the 10 service members

Subject no.	Infection	Organism type	Culture location
1	Yes	<i>Acinetobacter baumannii</i>	Blood
		<i>Pseudomonas aeruginosa</i>	Wound site
2	Yes	<i>Stenotrophomonas maltophilia</i>	Wound site
		<i>Aspergillus</i>	Tracheal aspirate
3	Yes	<i>Staphylococcus</i>	Wound site
		<i>Acinetobacter baumannii</i>	
4	Yes	<i>Klebsiella Pneumonia</i>	Wound site
		<i>Acinetobacter baumannii</i>	
5	Yes	<i>Acinetobacter baumannii</i>	Blood
		Peritoneal fluid	
6	Yes	<i>Acinetobacter baumannii</i>	Wound site
7	Yes	<i>Staphylococcus</i>	Wound site
8	Yes	<i>Enterococcus</i>	Blood
9	Yes	<i>Acinetobacter baumannii</i>	Tracheal aspirate
10	No	—	—

Of the 10 servicemen, 9 had an infection, with 4 of 10 experiencing infections from multiple strains of bacteria. — indicates no report of positive or negative cultures.

the subjects' medical records indicated that bacterial colonization consisted of *Acinetobacter baumannii*, *Pseudomonas aeruginosa*, *Aspergillosis*, *Staphylococcus*, *Klebsiella pneumoniae*, and *Enterococcus* (Table 2). In fact, four of the nine of the subjects with positive infection signs also had multiple strains of cultured bacteria. When WBC count was compared with the volume of HO to determine if this was a predictor for ectopic bone growth, there was a significant correlation ($p = 0.028$). An R^2 value of 0.474 indicated a low to moderate association.

DISCUSSION

The prevalence of HO in combat-wounded servicemen and women has been reported to be approximately 63% to 65% for those returning from theater,^{10–12} a significantly higher proportion than the documented HO rate within civilian trauma facilities. Because blast injuries sustained in OIF and OEF induce orthopedic trauma, neurovascular damage, and soft tissue injuries (key contributors to HO induction¹), ectopic bone formation has and will remain a challenging orthopedic and rehabilitation issue. Therefore, the objective of this study was to use a novel HO volume measurement method to determine if a relationship existed between ectopic bone formation and serum AP levels, WBC counts, and patient pain scores. To the authors' knowledge, directly computing HO volume has not been evaluated by any other team to date.²⁷ Conventional methods for assessing ectopic bone development have included measuring the length of HO using anteroposterior or lateral radiographs²⁸ and by developing grading scales to group HO severity based on a percentage of occupied space around the affected region.⁵ However, direct HO volumetric measurements serve as a more accurate mechanism for assessing ossification severity, preventing observer bias, and, of course, providing quantitative data of ectopic bone volume.

It is worth noting that ectopic bone formation is not unique to combat-related blast injuries, as HO has been reported after burns,²⁹ TBIs,³⁰ spinal cord injuries (SCIs),^{16,20} rotator cuff surgery,³¹ and THA.^{5,32} However, the severity/magnitude of HO has been most pronounced in the residual limbs of individuals with combat wounds, potentially because of the greater volume of space for ectopic bone to manifest as well as the massive zones of polysystemic injury and associated inflammation. Ectopic bone percentages have been known to drastically differ based on the injury mechanism. In the case of THA, HO has been most noted to occur in approximately 10% to 30% of patients,³³ in 3.1% of burn victims,¹⁵ and in 63% to 65% of the military population injured in theater.^{10–12} Ectopic bone formation continues to be a problem for wounded service members with limb loss who wish to return to active duty or an energetic lifestyle,³⁴ as an improper interface between the residual limb and prosthetic socket may lead to skin breakdown³⁵ and significantly limit their mobility.^{8,36}

Although an association between serum AP levels and HO formation seems conceptually clear (given that AP is an en-

zyme secreted by osteoblast and has long been associated with calcification),³⁷ the relationship between AP and HO development has been subject to frequent debate in the literature. Mollan³⁷ previously reported in his study of 131 THA patients that elevated serum AP levels resulted in an almost threefold increase in postoperative HO. Data from the present study agreed with the reported relationship between HO and elevated AP levels, as a direct positive correlation existed between AP and the volume of HO within the residual limb of injured service members.

The data from our study are also supported by Kjaersgaard-Andersen et al.,³⁸ who noted that an increase in AP levels of greater than 250 IU/L 12 weeks after surgery was associated with the development of severe heterotopic bone in 13 of 17 patients. In this study, the highest serum AP level occurred in subject 3 (461.22 ± 380.94 U/L), who also had the largest volume of ectopic bone formation within their residual limb (115.96 cm^3). Therefore, it may be postulated that AP levels monitored within 3 months of combat-injured service members may be an accurate predictor for developing HO and may directly correlate with ectopic bone volume.

Increased ectopic bone volume because of neurological impairment remains highly likely, as Forsberg et al.¹⁰ noted that the presence and severity of a TBI were significantly associated with HO. Studies conducted on neurological-based HO by Furman et al.¹⁶ noted that ectopic bone formation occurred in 47% (7/15) of his patient population with SCIs and that HO development was accompanied by elevations in serum AP. Hsu et al.¹⁸ also reported that 100% (20/20) of their SCI subjects had periarticular HO around the hip and experienced increased AP levels as well. Data from this patient series demonstrated that TBIs occurred in 30% of the patient population, a higher rate than that reported in the literature and was likely attributed to the subject sample size. Symptomatic HO requiring surgical intervention has been noted to occur in approximately 11% of patients with a TBI and 20% of SCI patients.^{39,40} Although a correlation between HO volumes and neurological-based HO was not possible in this study, it is worth noting that two of the three subjects with TBIs had the third and fourth highest volumes of HO present within their residual limb. Future studies assessing if a relationship exists between HO volumes and TBI and SCI subjects would provide valuable data as to the impact of nervous system damage and ectopic bone volume.

One prospective HO induction factor underreported in the orthopedic literature has been the potential of elevated WBC counts or infection for increasing the likelihood of HO development. Potter et al.²³ noted that although it has been well regarded that infections inhibit bone formation and fracture healing, six of six service members who had intraoperative cultures during surgical resection of HO all tested positive for bacterial contamination. Data from our study confirms the ability for HO to manifest concurrently with positive infection signals; however, it is important to note that the only 6 of the 10 servicemen in our study had a documented infection on their residual limb, whereas the

remaining positive cultures were determined using tracheal aspirate, blood, and peritoneal fluid. Therefore, before conclusions can be made on the association between combat-injured service members with infections and HO induction, a large retrospective study must be performed within the military healthcare facilities to ensure adequate statistical power.

Lastly, subjective patient pain scores demonstrated to not be an effective tool for assessing HO development, as this quantitative data did not correlate with HO volumes. Although HO development is often observed using the four cardinal signs of inflammation (redness, swelling, heat, and pain), the sole factor of pain alone was not a predictor for the servicemen included in this study. One explanation for this disassociation may have been the individualized pharmacologic regimens, extensive comorbidities and concurrent injuries, and variable personal pain tolerances. When subjects reported their pain scores, the Likert-based scale used in this study did not distinguish between overall pain and pain related to HO, and therefore, pain was grouped based as a personal whole.

CONCLUSION

Although ectopic bone formation has been previously categorized using bone scans and serum AP levels, no quantitative measurement method has existed for assessing HO volume. In a previous study by Isaacson et al.,¹ the coauthors used a thresholding tool to determine the volume of HO within the residual limb of service members but did not corroborate this model with clinical predictors of HO presence, maturation, or severity. Data from this study indicated that serum AP levels and WBC counts were significant predictors of HO volumes. However, patient pain scores were not a valid predictor. In the future, the magnitude of serum AP levels and WBC counts may better predict the expected volume of trauma-related HO, but requires large-scale studies with adequate power to confirm the findings of this small patient series. Improved ectopic bone diagnostic tools in both the military and general populations have high clinical relevance, as these may influence HO prognostication, operative resection timing, and treatment strategies and subsequently reduce recurrence rates.

ACKNOWLEDGMENTS

Gratitude is expressed to Gwenevere Shaw for support with manuscript preparation and to Rob MacLeod and Jeroen Stinstra for providing technical support.

REFERENCES

1. Isaacson BM, Stinstra JG, Macleod RS, et al. Developing a quantitative measurement system for assessing heterotopic ossification and monitoring the bioelectric metrics from electrically induced osseointegration in the residual limb of service members. *Ann Biomed Eng* 2010;38:2968–2978.
2. Brown KV, Dharm-Datta S, Potter BK, et al. Comparison of development of heterotopic ossification in injured US and UK Armed Services personnel with combat-related amputations: preliminary findings and hypotheses regarding causality. *J Trauma* 2010;69(suppl 1):S116–S122.
3. Isaacson BM, Brown AA, Brunner LB, Higgins TF, Bloebaum RD, et al. Clarifying the structure and bone mineral content of heterotopic ossification. *J Surg Res* 2011;167:e163–e170.
4. Potter BK, Forsberg JA, Davis TA, et al. Heterotopic ossification following combat-related trauma. *J Bone Joint Surg Am* 2010;92(suppl 2):74–89.
5. Errico TJ, Fetto JF, Waugh TR. Heterotopic ossification. Incidence and relation to trochanteric osteotomy in 100 total hip arthroplasties. *Clin Orthop Relat Res* 1984;190:138–141.
6. Riegler HF, Harris CM. Heterotopic bone formation after total hip arthroplasty. *Clin Orthop Relat Res* 1976;117:209–216.
7. Bayley SJ. Funnybones: a review of the problem of heterotopic bone formation. *Orthop Rev* 1979;8:113–120.
8. Potter BK, Scoville CR. Amputation is not isolated: an overview of the US Army Amputee Patient Care Program and associated amputee injuries. *J Am Acad Orthop Surg* 2006;14(10 spec no.):S188–S190.
9. Covey DC. Combat orthopaedics: a view from the trenches. *J Am Acad Orthop Surg* 2006;14(10 spec no.):S10–S17.
10. Forsberg JA, Pepek JM, Wagner S, et al. Heterotopic ossification in high-energy wartime extremity injuries: prevalence and risk factors. *J Bone Joint Surg Am* 2009;91:1084–1091.
11. Forsberg JA, Potter BK. Heterotopic ossification in wartime wounds. *J Surg Orthop Adv* 2010;19:54–61.
12. Potter BK, Burns TC, Lacap AP, et al. Heterotopic ossification following traumatic and combat-related amputations. Prevalence, risk factors, and preliminary results of excision. *J Bone Joint Surg Am* 2007;89:476–486.
13. Potter B, Granville R, Bagg M, et al. Special surgical considerations for the combat casualty with limb loss. In: Pasquina P, Cooper R, eds. *Rehabilitation of Combat Casualties With Limb Loss*. Washington, DC: Borden Institute; 2010:153–190.
14. Dudek NL, DeHaan MN, Marks MB. Bone overgrowth in the adult traumatic amputee. *Am J Phys Med Rehabil* 2003;82:897–900.
15. Kubacek V, Fait M, Poul J. A case of heterotopic ossification in the hip joint area following skin burn. *Acta Chir Plast* 1977;19:209–214.
16. Furman R, Nicholas JJ, Jivoff L. Elevation of the serum alkaline phosphatase coincident with ectopic-bone formation in paraplegic patients. *J Bone Joint Surg Am* 1970;52:1131–1137.
17. Genet F, Marmorat JL, Lautridou C, et al. Impact of late surgical intervention on heterotopic ossification of the hip after traumatic neurological injury. *J Bone Joint Surg Br* 2009;91:1493–1498.
18. Hsu JD, Sakimura I, Stauffer ES. Heterotopic ossification around the hip joint in spinal cord injured patients. *Clin Orthop Relat Res* 1975;60:165–169.
19. Kaplan FS, Craver R, MacEwen GD, et al. Progressive osseous heteroplasia: a distinct developmental disorder of heterotopic ossification. Two new case reports and follow-up of three previously reported cases. *J Bone Joint Surg Am* 1994;76:425–436.

20. Goldman J. Heterotopic ossification in spinal cord injuries. *Physiotherapy* 1980;66:219–220.
21. Wittenberg RH, Peschke U, Botel U. Heterotopic ossification after spinal cord injury. Epidemiology and risk factors. *J Bone Joint Surg Br* 1992;74:215–218.
22. Hosalkar H, Pandya NK, Hsu J, Keenan MA. What's new in orthopaedic rehabilitation. *J Bone Joint Surg Am* 2009;91:2296–2310.
23. Potter BK, Burns TC, Lacap AP, et al. Heterotopic ossification in the residual limbs of traumatic and combat-related amputees. *J Am Acad Orthop Surg* 2006;14(10 suppl):S191–S197.
24. Kolbl O, Knelles D, Barthel T, et al. Randomized trial comparing early postoperative irradiation vs. the use of nonsteroidal antiinflammatory drugs for prevention of heterotopic ossification following prosthetic total hip replacement. *Int J Radiat Oncol Biol Phys* 1997;39:961–966.
25. Brooker AF, Bowerman JW, Robinson RA, Riley LH Jr. Ectopic ossification following total hip replacement. Incidence and a method of classification. *J Bone Joint Surg Am* 1973;55:1629–1632.
26. Isaacson BM, Stinstra JG, MacLeod RS, et al. Bioelectric analyses of an osseointegrated intelligent implant design system for amputees. *J Vis Exp* 2009;15:1–6.
27. Iorio R, Healy WL. Heterotopic ossification after hip and knee arthroplasty: risk factors, prevention, and treatment. *J Am Acad Orthop Surg* 2002;10:409–416.
28. Brumback RJ, Wells JD, Lakatos R, et al. Heterotopic ossification about the hip after intramedullary nailing for fractures of the femur. *J Bone Joint Surg Am* 1990;72:1067–1073.
29. Gaur A, Sinclair M, Caruso E, et al. Heterotopic ossification around the elbow following burns in children: results after excision. *J Bone Joint Surg Am* 2003;85-A:1538–1543.
30. Garland DE, Hanscom DA, Keenan MA, et al. Resection of heterotopic ossification in the adult with head trauma. *J Bone Joint Surg Am* 1985;67:1261–1269.
31. Kircher J, Martinek V, Mittelmeier W. Heterotopic ossification after minimally invasive rotator cuff repair. *Arthroscopy* 2007;23:1359 e1–1359 e3.
32. Ahrengart L. Periarticular heterotopic ossification after total hip arthroplasty. Risk factors and consequences. *Clin Orthop Relat Res* 1991;263:49–58.
33. Sawyer JR, Kapoor M, Gonzales MH, et al. Heterotopic ossification of the hip after non-accidental injury in a child: case report. *J Pediatr Orthop* 2009;29:865–867.
34. Pierce RO Jr, Kernek CB, Ambrose TA 2nd. The plight of the traumatic amputee. *Orthopedics* 1993;16:793–797.
35. Salawu A, Middleton C, Gilbertson A, et al. Stump ulcers and continued prosthetic limb use. *Prosthet Orthot Int* 2006;30:279–285.
36. Andersen R, Davis S, Scoville C. Rehabilitation of military amputees: from injury to independence. *Orthopedics*. 2008;31:1000–1002.
37. Mollan RA. Serum alkaline phosphatase in heterotopic para-articular ossification after total hip replacement. *J Bone Joint Surg Br* 1979;61-B:432–434.
38. Kjaersgaard-Andersen P, Pedersen P, Kristensen SS, et al. Serum alkaline phosphatase as an indicator of heterotopic bone formation following total hip arthroplasty. *Clin Orthop Relat Res* 1988;234:102–109.
39. Cipriano CA, Pill SG, Keenan MA. Heterotopic ossification following traumatic brain injury and spinal cord injury. *J Am Acad Orthop Surg* 2009;17:689–697.
40. Garland DE, Blum CE, Waters RL. Periarticular heterotopic ossification in head-injured adults. Incidence and location. *J Bone Joint Surg Am* 1980;62:1143–1146.

Special article

The use of a computer-assisted rehabilitation environment (CAREN) for enhancing wounded warrior rehabilitation regimens

Brad M. Isaacson^{1,2}, Thomas M. Swanson^{1,2,3}, Paul F. Pasquina^{2,3}

¹The Henry M. Jackson Foundation for the Advancement of Military Medicine, Bethesda, MD, ²The Center for Rehabilitation Sciences Research, Department of Physical Medicine and Rehabilitation, Uniformed Services University of Health Sciences, Bethesda, MD, ³Department of Rehabilitation, Walter Reed National Military Medical Center, Bethesda, MD

Purpose: This paper seeks to describe how novel technologies such as the computer-assisted rehabilitation environment (CAREN) may improve physical and cognitive rehabilitation for wounded warfighters.

Design/methodology/approach: The CAREN system is a dynamic platform which may assist service members who have sustained improvised explosive device injuries during Operation Enduring Freedom, Operation Iraqi Freedom, and Operation New Dawn. The complex nature of warfighter injuries present unique rehabilitation challenges that demand new tools for quick return to active duty or the civilian community.

Findings: Virtual reality-based gait training programs may directly influence physiological and biomechanical performance for those who have endured combat injuries. The CAREN system provides a safe, interactive environment for the user while capturing kinematic and kinetic data capture to improve rehabilitation regimens.

Conclusions: This paper provides an overview of the CAREN system and describes how this dynamic rehabilitation aid may be a translational tool for collecting biomechanical and physiological data during prosthetic training. The CAREN platform allows users to be fully immersed in a virtual environment while healthcare providers use these simulations to improve gait and stability, obstacle avoidance, or improved weight shifting. As such, rehabilitation regimens may be patient specific.

Keywords: Rehabilitation, CAREN, Service members, Wounded warriors

Narrative

The use of improvised explosive devices during Operation Iraqi Freedom (OIF), Operation New Dawn (OND), and Operation Enduring Freedom (OEF) often results in complex orthopedic/neurological trauma which may include limb loss, spinal cord injury, and traumatic brain injury¹. While advancements in military medicine during OIF/OEF has resulted in 92% of wounded warriors surviving blast-related injuries,² musculoskeletal extremity trauma has been estimated to occur in 50% of all injuries in theatre¹ – with 2% of warfighters incurring limb loss.³ Military databases have indicated that as of May 2012, returning US military combatants have sustained 1356 major limb amputations (775 from OIF/OND and 581 from

OEF) and 243 minor amputations (213 from OIF/OND and 30 from OEF) (Fischer, 2012). The primary rehabilitation goal for these individuals is to provide them an expedited recovery and progressive reintroduction in the civilian or active duty populations.

The relative youth and high fitness level of injured service members with amputations make them an ideal population for new challenging rehabilitation methods which may require more physical/cardiac output than the civilian community.^{4,5} Novel technologies such as the computer-assisted rehabilitation environment (CAREN) provide virtual simulations as a means to improve physical and cognitive skills for wounded warfighters while promoting resilience and recovery. The CAREN system, developed by MOTeK Medical (Amsterdam, Netherlands) consists of a motion capture system and a base driven by hydraulic and mechanical actuators. The base where the user stands is retrofit with force

Correspondence to: Brad M. Isaacson, Ph.D.
Email: bmisaacson@gmail.com

plates and a treadmill, with up to 6 degrees of freedom.⁶ This allows the operator to generate visual and physical perturbations that require the user to make dynamic responses during their gait patterns. The CAREN system may also be equipped with varying degrees of virtual reality immersion ranging from a flat video, dual-channel audio, theater in its “base” model to a 360°, surround sound dome enclosure in its “high end” version. Real-time motion tracking technology enables the CAREN system to follow patient movements frame-by-frame for detailed kinematic and biomechanical analysis using up to 24 mounting locations. Numerous studies have also been conducted assessing over ground walking vs. virtual reality treadmill-based rehabilitation indicating that the CAREN system is an effective rehabilitation aid for patient assessment.⁷ As demonstrated in Fig. 1, the CAREN system is equipped with a harness to ensure patient safety while simulations are being conducted.

The CAREN system is unique in that it allows a wounded warrior to be immersed in a realistic clinical environment, while therapist and physicians collect kinematic and kinetic data in order to plan future rehabilitation regimens. In everyday life, warfighters with lower extremity trauma may experience uneven terrain, cracks in pavements, slippery conditions, etc. – all potential scenarios that would may increase fall risk or injury.⁸ However, when using the CAREN system, specific physical perturbations may simulate these environmental conditions in a more safe and controlled setting. New rehabilitation methods and gait/prosthetic limb training may be developed for these individuals to mitigate falling risks outside of the clinic.^{8,9}



Figure 1 Photograph of a wounded warrior with a lower limb prosthetic using the CAREN system. (Image courtesy of Erik Wolf, Ph.D., Director of the Center for Performance and Clinical Research, WRNMMC).

Depending on the warfighters’ rehabilitation goals, simulations in the CAREN system may challenge reactive balance, reaction time, and muscle activation in order to improve gait and stability, obstacle avoidance or improved weight shifting (Fig. 2).¹⁰ The D-flow control software suite that the CAREN is equipped with allows for personalized monitoring modalities to be integrated during real-time data collection. Owing to the modular and customizable nature of the software suite, D-flow can be easily programmed to accept a variety of complementary software packages that may run simultaneously using real-time feedback. Supplementing the CAREN system with complementary diagnostic tools enables clinicians and researchers to investigate a range of concurrent clinically relevant health markers during virtual simulations (Geijetbeek *et al.*, 2011).

Drawing on the customizable nature of the CAREN system, electro-myographic, and other physiological measures such as heart rate, VO_2 , VCO_2 , and ventilation data may be integrated directly into the feedback stream. Data gloves may be fitted to the patient during virtual reality immersion to track upper extremity limb, hand, and digit macro-movements when investigating grasping, reaching, and vestibular perturbation response (Subramanian *et al.*, 2007). In addition, in-shoe pressure measurement and haptic/resistance may also be integrated into the system software (Mert *et al.*, 2010). These supplementary systems significantly enhance the diagnostic power of the CAREN system and may enable a higher degree of patient-specific treatment and enhance rehabilitation regimens (Mert *et al.*, 2010).

As a result of the rehabilitation benefits of the CAREN system, many of the United States military treatment facilities have been equipped with these platforms. Researchers at Walter Reed National Military Medical Center (WRNMMC) and the Center for the Intrepid (CFI) at Brooke Army Medical Center have used the CAREN to better understand gait patterns of warfighters who have sustained lower extremity trauma. One specific study by Werner *et al.*¹² demonstrated that when eight transfemoral amputees were subjected to lateral perturbations on the CAREN platform, these wounded warriors avoided falling by using their uninjured limb and that there was little change in prosthetic ankle or knee kinematics on the affected side. This finding has important rehabilitation implications and may require improved prosthetic training – since overuse of an intact limb may lead to future complications (osteoarthritis and lower back pain),¹¹ factors which may be correctable, if discovered early in the therapy process.

Figure 2 Side-by-side images of the two CAREN programs developed for wounded warrior rehabilitation. Note that the image on the left uses a basic path to encourage the individual to walk straight, while the image to the right has additional visual obstructions for those who are more experienced with their prosthetic device. (Image courtesy of Erik Wolf, Ph.D., Director of the Center for Performance and Clinical Research, WRNMMC).

Another distinct advantage of the CAREN system is that testing may be conducted in a controlled environment in order to regulate mechanical and visual cues. As such, rehabilitation outcomes may be specifically investigated without the risk of confounding variables. Once such example is from a study by Nottingham *et al.*¹³ in which this team compared temporospatial parameters while using several prosthetic limb options: the conventional single axis hydraulic (SAH) knee, a microprocessor-controlled (MP) prosthetic knee and the X2 microprocessor knee (Otto Bock Healthcare, GmbH, Duderstadt, Germany) during slope ambulation. Twenty unilateral transfemoral amputees demonstrated that when descending a 10° slope that X2 users self-selected a faster walking speed, took longer steps than those using either the SAH or MP knee, and also did not require ambulatory aids; thereby demonstrating how MP knees may be beneficial for wounded warriors in slope descent. Data from this study may impact which prosthetic limb service members with lower limb amputations are fitted with, since the ultimate goal is to return these individuals to the active life they had prior to injury.

The applications for the CAREN system have continued to demonstrate how this rehabilitation tool is an important element in wounded warrior care. One distinct advantage of this system is that it provides physical and cognitive aid for those with multi-trauma and traumatic brain injury. Gait training has, and will always remain, an important therapy element for individuals with lower extremity amputations.¹⁴ While traditional therapy methods will always have a place in the clinic, virtual reality-based gait training programs have demonstrated the ability

to directly influence physiological and biomechanical performance.^{11,15} However, it is worth noting that while the CAREN system has numerous clinical advantages, the financial and spatial requirements for the platform may preclude this from being a rehabilitation aid for individuals in the general public.

Acknowledgment

This material is based upon work supported by the Department of the US Army under Award Numbers W81XWH-12-2-0017 to the Henry M. Jackson Foundation for the Advancement of Military Medicine, Inc. (Fort Detrick, MD) and the Center for Rehabilitation Science Research USU Award NF90UG, (Bethesda, MD).

Disclaimer: The opinions or assertions contained herein are the private views of the authors and are not to be construed as official or as reflecting the views of the Department of the Army, the Department of Defense, or the United States government.

References

- 1 Belmont PJ, Schoenfeld AJ, Goodman G. Epidemiology of combat wounds in Operation Iraqi Freedom and Operation Enduring Freedom: orthopaedic burden of disease. *J Surg Orthop Adv* 2010;19(1):2–7.
- 2 Gajewski D, Granville R. The United States Armed Forces Amputee Patient Care Program. *J Am Acad Orthop Surg* 2006; 14(10 Spec No.):S183–7.
- 3 Potter BK, Scoville CR. Amputation is not isolated: an overview of the US Army Amputee Patient Care Program and associated amputee injuries. *J Am Acad Orthop Surg* 2006;14(10 Spec No.): S188–90.
- 4 Isaacson BM, Weeks SR, Pasquina PF, Webster JB, Beck JP, Bloebaum RD. The road to recovery and rehabilitation for injured service members with limb loss: a focus on Iraq and Afghanistan. *US Army Med Dep J* 2010;31–36.
- 5 Pasquina PF, Tsao JW, Collins DM, Chan BL, Charrow A, Karmarkar AM, Cooper RA. Quality of medical care provided

- to service members with combat-related limb amputations: report of patient satisfaction. *J Rehabil Res Dev* 2008;45(7):953–60.
- 6 De Groot IJM, Zohar E, Haspels R, Van Keeken HG, Otten E. Case study: CAREN (computer assisted rehabilitation environment): a novel way to improve shoe efficacy. *J Prosthet Orthot Int* 2003;27:158–62.
 - 7 McAndrew PM, Dingwell JB, Wilken JM. Walking variability during continuous pseudo-random oscillations of the support surface and visual field. *J Biomech* 2010;43(8):1470–5. doi: 10.1016/j.jbiomech.2010.02.003.
 - 8 Gates DH, Darter BJ, Dingwell JB, Wilken JM. Comparison of walking overground and in a Computer Assisted Rehabilitation Environment (CAREN) in individuals with and without transtibial amputation. *J Neuroeng Rehabil* 2012;9(1):81. doi: 10.1186/1743-0003-9-81.
 - 9 Vrieling AH, van Keeken HG, Schoppen T, Otten E, Hof AL, Halbertsma JP, et al. Balance control on a moving platform in unilateral lower limb amputees. *Gait Posture* 2008;28(2):222–8. doi: 10.1016/j.gaitpost.2007.12.002
 - 10 Lees A, Vanrenterghem J, Barton G, Lake M. Kinematic response characteristics of the CAREN moving platform system for use in posture and balance research. *Med Eng Phys* 2007;29(5):629–35. doi: 10.1016/j.medengphy.2006.06.004
 - 11 Darter BJ, Wilken JM. Gait training with virtual reality-based real-time feedback: improving gait performance following transfemoral amputation. *Phys Ther* 2011;91(9):1385–94. doi: 10.2522/ptj.20100360
 - 12 Werner KM, Linberg A, Wolf EJ. *Balance recovery kinematics after a lateral perturbation in patients with transfemoral amputations*. Paper presented at the American Society of Biomechanics, 2012.
 - 13 Nottingham E, Aldridge J, Linberg A, Wolf EJ, Wilken JM, Scoville CR. *Temporospatial outcomes during slope ascent and descent while using a novel microporcessor knee*. Paper presented at the Gait and Clinical Movement Analysis Society, 2012.
 - 14 Kruger S. A virtual reality approach to gait training in service members with lower extremity amputations. *Int J Disabil Human Dev* 2011;10(4):313–6.
 - 15 Everding VQ, Kruger S. *Virtual reality enhanced balance training for service members with amputations*. Paper presented at the 2011 International Conference on Virtual Rehabilitation (ICVR), Walter Reed Army Medical Center, Washington, DC, USA.
 - 16 Subramanian S, Knaut LA, Beaudoin C, McFadyen BJ, Feldman AG, Levin MF. Virtual reality environments for post-stroke arm rehabilitation. *J Neuroeng Rehabil* 2007;4:20.
 - 17 Fischer H. US military casualty statistics: Operation new dawn, operation iraqi freedom, and operation enduring freedom. Congressional Research Service 2012;7-5700:RS22452.
 - 18 Geijetbeek T, Steenbrink F, Otten B, Even-Zohar O. D-flow: immersive virtual reality and real-time feedback for rehabilitation. *Proceedings of the 10th International Conference on Virtual Reality Continuum and Its Applications in Industry*, 2011;201–208. doi: 10.1145/2087756.2087785.
 - 19 Mert A, Frunt T, van der Lint R, Uittewaai KJM, Wurff vd P. The CAREN system is useful in the rehabilitation process: user survey of 50 patients. Dutch Society for Rehabilitation Physicians (VRA) annual congress, 2010.